GMAI-MMBench: A Comprehensive Multimodal Evaluation Benchmark Towards General Medical AI

Pengcheng Chen^{1,2*} Jin Ye^{1,3*†} Guoan Wang^{1,4*} Yanjun Li^{1,4}
Zhongying Deng⁵ Wei Li^{1,6} Tianbin Li¹ Haodong Duan¹
Ziyan Huang^{1,6} Yanzhou Su¹ Benyou Wang^{7,8} Shaoting Zhang¹
Bin Fu⁹ Jianfei Cai³ Bohan Zhuang³ Eric J Seibel² Yu Qiao^{1,9} Junjun He^{1‡}

¹Shanghai AI Laboratory ²University of Washington ³Monash University

⁴East China Normal University ⁵University of Cambridge ⁶Shanghai Jiao Tong University

⁷The Chinese University of Hong Kong, Shenzhen ⁸Shenzhen Research Institute of Big Data

⁹Shenzhen Institute of Advanced Technology (SIAT), Chinese Academy of Sciences

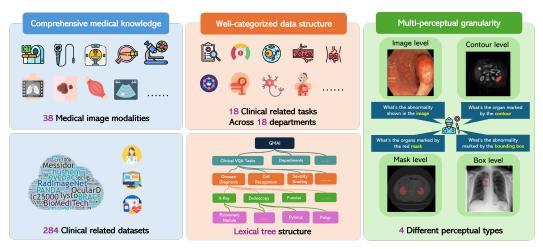

Figure 1: Overview of the GMAI-MMBench. The benchmark is meticulously designed for testing LVLMs' abilities in real-world clinical scenarios with three key features: (1) Comprehensive medical knowledge: It consists of 284 diverse clinical-related datasets from worldwide sources, covering 38 modalities. (2) Well-categorized data structure: It features 18 clinical VQA tasks and 18 clinical departments, meticulously organized into a lexical tree. (3) Multi-perceptual granularity: Interactive methods span from image to region level, offering varying degrees of perceptual details.

Abstract

Large Vision-Language Models (LVLMs) are capable of handling diverse data types such as imaging, text, and physiological signals, and can be applied in various fields. In the medical field, LVLMs have a high potential to offer substantial assistance for diagnosis and treatment. Before that, it is crucial to develop benchmarks to evaluate LVLMs' effectiveness in various medical applications. Current benchmarks are often built upon specific academic literature, mainly focusing on a single domain, and lacking varying perceptual granularities. Thus, they face specific challenges, including limited clinical relevance, incomplete evaluations,

^{*}These authors contributed equally to this work.

[†]Project lead.

[‡]Corresponding author: hejunjun@pjlab.org.cn

and insufficient guidance for interactive LVLMs. To address these limitations, we developed the GMAI-MMBench, the most comprehensive general medical AI benchmark with well-categorized data structure and multi-perceptual granularity to date. It is constructed from 284 datasets across 38 medical image modalities, 18 clinical-related tasks, 18 departments, and 4 perceptual granularities in a Visual Question Answering (VQA) format. Additionally, we implemented a lexical tree structure that allows users to customize evaluation tasks, accommodating various assessment needs and substantially supporting medical AI research and applications. We evaluated 50 LVLMs, and the results show that even the advanced GPT-40 only achieves an accuracy of 53.96%, indicating significant room for improvement. Moreover, we identified five key insufficiencies in current cutting-edge LVLMs that need to be addressed to advance the development of better medical applications. We believe that GMAI-MMBench will stimulate the community to build the next generation of LVLMs toward GMAI.

Website: https://uni-medical.github.io/GMAI-MMBench.github.io/

Huggingface: https://huggingface.co/datasets/OpenGVLab/GMAI-MMBench

OpenDataLab: https://opendatalab.com/GMAI/MMBench

Evaluation: https://github.com/open-compass/VLMEvalKit [64]

Introduction

In clinical practice, diverse demands may be proposed by different medical institutions for disease diagnosis and treatment. These demands can be potentially fulfilled by general medical AI which provides general-purpose medical models to tackle a wide range of medical tasks. Such models are typically Large Vision-Language Models (LVLMs) trained on diverse data types, including imaging and clinical texts, to tackle diverse tasks, e.g., disease diagnosis and severity grading. Noticeably, the state-of-the-art LVLMs, including general-purpose ones (e.g., DeepSeek-VL [155], GPT-4V [5] and Claude3-Opus [13]) and medical purposes (like MedDr [95], LLaVA-Med [138], and Med-Flamingo [181]), have both demonstrated promising performance in some medical visual-textual tasks. However, it remains unclear to what extent these LVLMs can accommodate the diverse demands in real clinical scenarios. To validate their effectiveness and promote their application in clinical practice, it is crucial to establish a comprehensive benchmark to address diverse real-world demands. Therefore, an ideal benchmark should achieve three specific aims:

Aim 1. Comprehensive medical knowledge. Medical knowledge is embedded in medical data, so comprehensive medical knowledge requires diverse medical data of different modalities from various data sources. In clinical scenarios, various types of imaging modalities, including X-rays, Computed Tomography (CT), Magnetic Resonance Image (MRI), Ultrasound Imaging, Positron Emission Tomography (PET), etc, are employed for diagnostic and therapeutic purposes, reflecting different aspects of medical knowledge [267]. Besides, to encompass the diverse medical knowledge from different clinical facilities, the data used in a comprehensive benchmark should cover a range of different clinical institutions and hospitals which are preferably distributed across the world [205]. These demands favor benchmarks collected from diverse sources. Aim 2. Comprehensive evaluation across all clinical aspects. A comprehensive benchmark should be easily customized to evaluate any specific abilities of LVLMs for each clinical professional. This property is necessary because there are an excessive amount of clinical institutions, departments, and practitioners, each having their own specific demand. Their potential demands can be concluded in two sides: 1) Evaluation across diverse tasks. Some clinical practitioners may require MRI data for disease diagnosis while others may need to deal with surgical workflow recognition for computer-assisted or robot-assisted surgery systems. Therefore, a comprehensive benchmark should cover all clinical demands by encompassing a sufficient number of diseases and tasks. 2) Evaluation for diverse clinical departments. Some departments may be interested in LVLMs' performance on oncology-related tasks only while others may only focus on urology-related ones. As such, a comprehensive benchmark should be easily used for customized evaluation to accommodate the diverse demands of different clinical departments. These demands further require the benchmark to be well-categorized to facilitate ease of use. Aim 3. Interactive ability in multi-perceptual granularity. Given a specific medical image, doctors need to look through the whole image (image level) for an overview while also requiring comprehensive

Table 1: Comparison between GMAI-MMBench and other existing benchmarks in the biomedical field. GMAI-MMBench is sourced from extensive data sources worldwide, offering comprehensive medical knowledge detailed in modalities, clinical tasks, departments, and perceptual granularities. Dept and PG indicate department and perceptual granularity, respectively. In the perceptual granularity types, I, B, M, and C denote image, box, mask, and contour, respectively. * indicates the test set.

Benchmark	Modality	Size	Task	Dept	PG	Source
Medical-Diff-VQA* [105]	1	70K	7	X	I	MIMIC-CXR [120]
PathVQA* [96]	1	6K	7	×	I	Textbook, PEIR [1]
Cholec80-VQA* [222]	1	9K	2	X	I	Cholec80 [243]
VQA-RAD [136]	3	3K	11	×	I	Teaching cases from Medpix [2]
RadBench [254]	6	137K	5	×	I	13 image-text paired datasets
MMMU (H & M) [262]	6	2K	5	×	I, B	Exam, Quiz, Textbook
SLAKE* [145]	3	2K	10	×	I	MSD [227], Chestx-ray8 [250], CHAOS [127]
OmniMedVQA [106]	12	128K	5	×	I	73 classification datasets
GMAI-MMBench	38	26K	18	~	I, B, M, C	284 datasets from both public and hospital

explanations in a specific position (mask level) or region (box level). This demand requires LVLMs to perceive the granularity range from a specific position to the entire image. Thus, a comprehensive benchmark should also evaluate LVLMs' perceptual granularity.

As shown in Table 1, there are some medical benchmarks, such as Medical-Diff-VQA [105], PathVQA [96], Cholec80-VQA [222], and Cholec80 [243], dedicated to evaluating specific abilities of LVLMs. These benchmarks effectively assess the performance of LVLMs within a particular modality or task, thereby facilitating the optimization of models for specific applications. Nonetheless, their limited modalities and tasks cannot meet the requirement of modal and task diversity. Other benchmarks including VQA-RAD [136], RadBench [254], and MMMU (Health & Medicine) [262] address this issue by providing multiple modalities and tasks for evaluation, with data consisting of natural image-text pairs sourced from academic papers, textbooks, and specific databases. Though these benchmarks significantly enhance the breadth and depth of medical assessment, they may not accurately reflect actual clinical requirements, as their sources are distant from clinic practice and prone to data leakage [44, 72]. More importantly, none of these benchmarks can be customized to evaluate various abilities of LVLMs to accommodate highly diverse clinical demands because their data are not well categorized. For instance, it is hard to obtain the dimension, modality, and task information of a specific data point in these datasets, which prevents a clinical professional from evaluating LVLMs using the CT (modality) of 2D (dimension) images for blood vessel recognition (task). Due to this, they can hardly be used for customized evaluation. In summary, though existing medical multimodal benchmarks provide valuable evaluation frameworks, they present challenges in fully addressing clinical needs. Future developments necessitate more refined and customized benchmarks that are closely aligned with real-world clinical applications.

To address these challenges, we introduce the General Medical AI MultiModal Benchmark (GMAI-MMBench), a comprehensive multimodal benchmark that is well-categorized for medical image understanding and reasoning in real-world clinical scenarios. As shown in Figure 1, its comprehensiveness can be concluded in three aspects: 1) **comprehensive medical knowledge from diverse modalities, tasks, and data sources**, 2) **well-categorized in lexical tree structures**, and 3) **multiple perceptual granularity**.

First, GMAI-MMBench has diverse modalities and data sources because it is built upon 284 high-quality datasets collected across the world. These 284 datasets cover various medical image tasks, including 2D detection, 2D classification, and 2D/3D segmentation, to ensure the diversity of tasks. Using these foundational visual-based tasks has two advantages over using off-the-shelf image-text pair data. 1) It minimizes the risk of data leakage since the data in our benchmark are mostly image-label pairs rather than image-text pairs. The image-label pairs are not directly convertible to LVLMs training samples (usually image-text pairs), thus less likely to be used to train LVLMs; 2) It ensures high clinical relevance, as the images are sourced from hospitals and annotated by professional doctors. We then carefully selected approximately 26K cases with 38 different modalities to construct the GMAI-MMBench, thus meeting the modal diversity goal.

Second, GMAI-MMBench is a well-categorized medical benchmark that can comprehensively evaluate the pros and cons of various aspects of LVLMs, benefiting both model developers and users with specific needs. Specifically, we develop a categorization system, called lexical tree structure, which categorizes all cases into 18 clinical VQA tasks, 18 departments, 38 modalities, etc. The 'clinical VQA tasks' / 'departments' / 'modalities' are the lexicons that can be used to retrieve desired

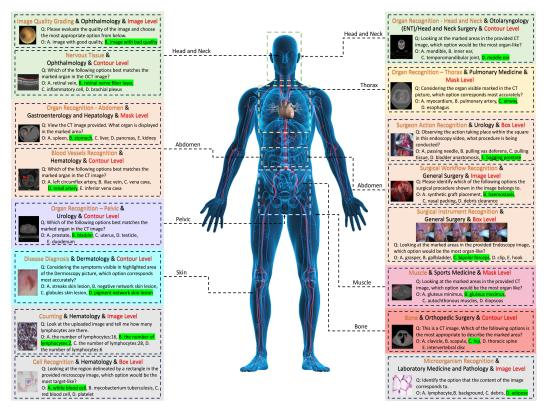

Figure 2: Examples of GMAI-MMBench. The benchmark covers a variety of clinical tasks, departments, and perceptual granularities from worldwide data sources.

cases for evaluation. For instance, the oncology department can select cases related to oncology to evaluate LVLMs' performance for oncology tasks, thus greatly enhancing flexibility and usability for specific demands.

Third, GMAI-MMBench can evaluate LVLMs' abilities to perceive different granularity, such as understanding the local image content in a mask or bounding box as well as recognizing the entire image content. This ability is important for detection, segmentation, and classification tasks as these tasks need different perceptual granularity for better performance. Furthermore, the perception of bounding boxes or masks is vital for interactive LVLMs [132], so the perceptual granularity evaluation in our benchmark can possibly be used to improve interactive LVLMs.

We assess 44 publicly available LVLMs (38 general purpose and 6 medical-specific models) as well as advanced proprietary LVLMs such as GPT-40, GPT-4V, Claude3-Opus, Gemini 1.0, Gemini 1.5, and Qwen-VL-Max on our GMAI-MMBench. We summarize the key findings as follows:

- (1) GMAI-MMBench presents significant challenges in clinical practice. Even the best proprietary GPT-40 only achieves an accuracy of 53.96%, which demonstrates the deficiencies of cutting-edge LVLMs in tackling medical professional issues, thus they can hardly fulfill diverse clinical demands.
- (2) Open-source LVLMs, such as MedDr and DeepSeek-VL-7B, achieve approximately 44% accuracy, making them very competitive compared to proprietary models. For instance, they surpass Claude3-Opus and Qwen-VL-Max and achieve comparable performance to Gemini 1.5 and GPT-4V. However, they still exhibit a clear performance disparity compared to the top-performing GPT-4o.
- (3) Most medical-specific models have difficulty reaching a general performance level (approximately 30% accuracy) achieved by general LVLMs, except MedDr with 43.69% accuracy.
- (4) Most LVLMs exhibit unbalanced performance across different clinical VQA tasks, departments, and perceptual granularity. Notably, in the experiments on different perceptual granularity, box-level annotation consistently results in the worst accuracy, even worse than image-level annotation.

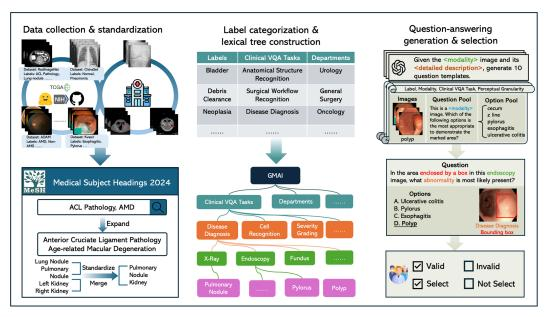

Figure 3: Overall illustration of GMAI-MMBench. The data collection can be divided into three main steps: 1) We search hundreds of datasets from both the public and hospitals, then keep 284 datasets with highly qualified labels after dataset filtering, uniforming image format, and standardizing label expression. 2) We categorize all labels into 18 clinical VQA tasks and 18 clinical departments, then export a lexical tree for easily customized evaluation. 3) We generate QA pairs for each label from its corresponding question and option pool. Each question must include information about image modality, task cue, and corresponding annotation granularity. The final benchmark is obtained through additional validation and manual selection.

(5) The major factors leading to performance bottlenecks include perceptual errors (e.g., misrecognition of image content), lack of medical domain knowledge, irrelevant responses, and rejection of answering questions due to safety protocols.

In summary, our contributions are three-fold. (a) We introduce a comprehensive benchmark, GMAI-MMBench, to evaluate existing LVLMs in clinical practice. GMAI-MMBench covers 38 modalities, 18 clinical VQA tasks, 18 departments, and 4 different perceptual granularity from 284 medical-related datasets, thereby offering a diverse range of modalities, tasks, and data sources. (b) GMAI-MMBench organizes each data point in lexical tree structures, with lexicons used to select desired data points to evaluate various aspects of LVLMs' abilities. Thus, GMAI-MMBench facilitates customized evaluation to meet highly diverse demands in clinical practice. **See Supplementary C.2**. (c) We evaluate 44 representative general-purpose LVLMs, including both open-source and proprietary models, as well as 6 medical-specific LVLMs on GMAI-MMBench. The comprehensive evaluation reveals the pros and cons of different LVLMs from diverse perspectives, providing insights to improve these models to accommodate real-world clinical applications.

GMAI-MMBench

Overview

We propose GMAI-MMBench, an innovative benchmark meticulously designed for the medical field, capable of providing comprehensive evaluations of LVLMs across various aspects of healthcare. (shown in the Figure 2) We collect 284 datasets from public sources and hospitals, covering medical imaging tasks of detection, classification, and segmentation, to form the data fuel for establishing such a benchmark. The detailed datasets are listed in the supplementary. Based on the data foundation, we design a reliable pipeline to generate question-answering pairs and organize them from different perspectives with manual validation. Finally, we carefully select approximately 26K questions with

varying levels of perceptual granularity from the manually validated cases to construct the final GMAI-MMBench.

Benchmark Construction

The detailed steps of constructing our GMAI-MMBench can be divided into three main steps as shown in Figure 3.

Dataset collection and standardization. As our aim is to build a large-scale benchmark for the comprehensive evaluation of LVLMs, the first and most important step is data collection. In contrast to benchmarks that directly use multimodal paired datasets, we source the datasets in two ways to minimize the data leakage problem and ensure the diversity and clinical property: First, we conduct thorough Internet searches to collect as many 2D/3D medical-related datasets as possible, retaining those that involve classification, detection, and segmentation tasks. Second, we collaborate with several hospitals that have agreed to share their ethically approved data. This process has enabled us to curate 284 datasets with highly qualified labels. Following data collection, we standardize both images and labels. For images, we adhere to the SA-Med2D-20M [258] protocol, transforming all 2D/3D medical images into 2D RGB images for further evaluation. For labels, we refer to the Medical Subject Headings (MeSH)⁴ to ensure every label is unique, clear, and free from conflict or ambiguity within each task. Specifically, we focus on three main situations: (1) expanding all abbreviations, such as changing "AMD" to "Age-related macular degeneration"; (2) unifying different expressions for the same target, such as standardizing both "lung nodule" and "pulmonary nodule" to "pulmonary nodule"; (3) merging labels with left and right distinctions, such as combining "left kidney" and "right kidney" into "kidney", since our goal is to evaluate the abilities of understanding and reasoning rather than directional judgment.

Label categorization and lexical tree construction. We construct a well-categorized lexical tree to ensure GMAI-MMBench can be easily customized to evaluate the specific abilities of LVLMs for each clinical professional. The overview of the tree is shown in Figure 3, and the complete version is in supplementary. First, we integrate data properties and real applications to propose three subjects tailored for the biomedical fields: clinical VQA tasks, departments, and perceptual granularities. Specialized options are generated for each subject individually: For clinical VQA tasks, we extract keywords according to the original dataset descriptions and then lead to 18 categories. For departments, we refer to the Mayo Clinic⁵ and assign all labels to 18 departments. For perceptual granularity, we construct 4 types based on annotation methods (see the rightmost panel in Figure 1). We then recruit several biomedical engineering university students (including coauthors) to tag labels from the constructed options in these subjects. Specifically, each label is randomly assigned to 3 people, and their tagging results are merged by voting. After label categorization, the lexical tree can be directly exported for customized evaluation. An example of customized evaluation is presented in Supplementary C.2.

QA generation and selection. Following the label categorization, all labels are assigned to specific modalities, clinical VQA tasks, departments, and perceptual granularities. Based on the wellorganized structure, we generate the VQA pairs for every label with three steps. First, questions and options generation. For question generation, a question must include three key pieces of information in GMAI-MMBench: modality, clinical task hint, and perceptual granularity information. For each combination of the three elements, we randomly pick 10 labels and generate 10 candidate questions with GPT-40 for each selected label. These questions are then manually reviewed to meet the following criteria: (1) they must include necessary information on modality, clinical task, and perceptual granularity; (2) they do not include any hints that would allow the question to be answered without viewing the image. After manual review, the modality is replaced with a placeholder for standardization. For example, a valid question template for Disease Diagnosis in segmentation task is: "This is a <modality> image. Which of the following options is the most appropriate to demonstrate symptoms in the marked area?" Once the question pool is generated, each category has its question pool based on its tags of modality, clinical VQA task, and perceptual granularity. For options generation, the global view (image level) and local view (mask level, bounding box level, and contour level) of perceptual granularity are handled separately. For the global view, the option pool for each answer is sourced from the remaining categories within the answer's dataset to avoid introducing

⁴https://www.ncbi.nlm.nih.gov/mesh/1000048

⁵https://www.mayoclinic.org/departments-centers

multiple correct answers. For instance, a fundus image dataset may focus solely on pathological myopia, but the images might also contain other diseases like diabetic retinopathy. Including other categories could render the question invalid. For the local view, we construct a shared option pool for the answers with the combination of modality, clinical VQA task, and perceptual granularity. Second, as each answer with corresponding images has its own question and option pool, we generate all QA pairs for all images. For each image, we randomly select a question from its question pool and replace the placeholder with its modality. Along with the correct answer, we randomly select n options (where $n = \text{randint}(\max(1, \text{len(option pool)}), \min(4, \text{len(option pool}))$ from the corresponding option pool to create the set of options. Third, to ensure data quality and balanced distribution, we perform additional manual validation and selection. In the validation stage, we assess the QA pairs based on the following criteria: (1) We drop cases whose questions do not contain the three key components and can be answered without the image. (2) We filter out cases with incorrect answers. (3) We drop cases where images have unclear targets or poor image quality. In the selection stage, we choose 30 cases per answer to ensure balance across all tasks (all cases are included if the number is less than 30). The selection rule is based on the consideration of diversity: Selecting images with large differences in appearance, data source, age, gender, etc. As a result, we finalize 25831 QA pairs for the GMAI-MMBench (4550 in the validation set and 21281 in the test set).

Experiments

Experiment setup

In this study, we evaluated various LVLMs, including medical-specific, open-source, and proprietary API general models. We selected versions with approximately 7 billion parameters for testing, and the model weights were sourced from their respective official Hugging Face repositories. Our evaluation was conducted using the VLMEvalKit⁶ framework and Multi-Modality-Arena⁷.

The assessment was performed in a "zero-shot" setting. Specifically, our evaluation prompts did not include any example cues, and the models were required to perform inference on tasks without prior training or examples related to those tasks. This approach better tests the models' generalization capabilities and comprehension, examining their performance when confronted with novel problems. All tests were executed using NVIDIA A100 GPUs with 80GB of memory.

Models

For completeness, we conducted evaluations using several state-of-the-art LVLMs to benchmark their performance on GMAI-MMBench, including both general models that have extended capabilities in the biomedical domain and medical-specific models that are meticulously trained for clinical medicine. By default, we use the latest, largest, and best-performing available checkpoint for each model family to ensure optimal performance. We picked 29 out of 50 models for demonstration in the main text, additional results are provided in the supplementary material. For medical-specific models, we include 5 latest powerful LVLMs: MedDr [95], LLaVA-Med [138], Med-Flamingo [181], RadFM [254], and Qilin-Med-VL-Chat [149]. For general models, we test 18 representative LVLMs: TransCore-M [3], VisualGLM-6B [61], mPLUG-Owl2 [259], OmniLMM-12B [261], Mini-Gemini-7B [141], Emu2-Chat [237], MMAlaya [154], CogVLM-Chat [249], InstructBLIP-7B [56], DeepSeek-VL-7B [155], Idefics-9B-Instruct [137], XComposer2 [62], Yi-VL-6B [7], InternVL-Chat-V1.5 [46], LLAVA-V1.5-7B [148], LLAVA-InternLM2-7b [54], MiniCPM-V2 [257], and Qwen-VL-Chat [18]. In addition, we also evaluate 6 proprietary LVLMs via API: Qwen-VL-Max [18], Claude3-Opus [13], GPT-4V [5], GPT-4o [5], Gemini 1.0 [240], and Gemini 1.5 [211].

Metrics

To evaluate the model's performance, we use macro-averaged accuracy (ACC) as the evaluation metric for single-choice questions. For multiple-choice questions, we first count the number of correct predictions for each case, then calculate accuracy (ACC $_{\rm mcq}$) and recall (Recall $_{\rm mcq}$) based on

⁶https://github.com/open-compass/VLMEvalKit

⁷https://github.com/OpenGVLab/Multi-Modality-Arena/tree/main/MedicalEval/Question-answering_Score

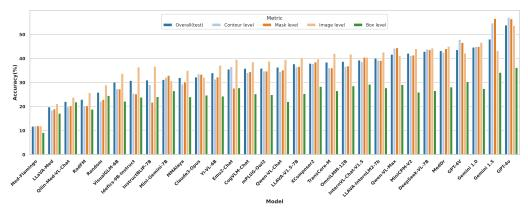

Figure 4: Results for single-choice questions of different models on different perceptual granularities, including Contour level, Mask level, Image level, and Box level.

Table 2: Results for single-choice questions of different LVLMs on clinical VQA tasks. The best-performing model in each category is **in-bold**, and the second best is <u>underlined</u>. Abbreviations: the full terms of all clinical VQA tasks are listed in Table 5 of supplementary material.

Nodel name	23.71 11.43 20.86 25.71
Med-Flamingo [181] 12.74 11.64 6.67 10.14 9.23 11.27 6.62 13.43 12.15 6.38 8.00 18.18 9.26 18.27 11.00 11.53 12.16 5.19 8.47	11.43 20.86 25.71
Med-Flamingo [181] 12.74 11.64 6.67 10.14 9.23 11.27 6.62 13.43 12.15 6.38 8.00 18.18 9.26 18.27 11.00 11.53 12.16 5.19 8.47	20.86 25.71
$ \begin{array}{ c c c c c c c c c c c c c c c c c c c$	20.86 25.71
$ \begin{array}{llllllllllllllllllllllllllllllllllll$	25.71
RadFM [254] 22.95 22.93 27.16 20.63 13.23 19.14 20.45 24.51 23.48 22.85 15.60 16.16 14.32 24.93 17.33 21.53 29.73 17.12 19.55 MedDr [95] 41.95 43.69 41.20 50.70 37.85 29.87 28.27 28.27 28.27 28.28 15.60 31.45 29.60 47.47 33.37 51.33 32.67 44.47 35.14 25.19 VisualGLM-6B [61] 29.58 30.45 40.16 33.92 24.92 25.22 28.27 2	
MedDr [95] 41.95 43.69 41.20 50.70 37.85 29.87 28.27 52.53 36.03 31.45 29.60 47.47 33.37 51.33 32.67 44.47 35.14 25.19 25.58 [1.5] VisualGLM-6B [61] 29.58 30.45 40.16 33.92 24.92 24.92 24.92 32.92 29.92 29.92 37.88 30.32 24.80 13.33 29.88 33.11 19.62 19.16 [1.5] Idefices 9B-Instruct [137] 29.74 31.13 40.39 30.59 26.46 33.63 22.56 34.38 25.51 26.71 21.60 27.78 27.47 32.80 24.67 23.41 32.66 23.08 21.38	21 14
Open-Source LVLMs VisualGLM-6B [61] 29.58 30.45 40.16 33.92 24.92 25.22 24.21 32.99 29.96 29.53 21.20 37.88 30.32 24.80 13.33 29.88 33.11 19.62 19.16 [defice-9B-Instruct [137] 29.74 31.13 40.39 30.59 26.46 33.63 22.56 34.38 25.51 26.71 21.60 27.78 27.47 32.80 24.67 23.41 32.66 23.08 21.38	31.14
VisualGLM-6B [61] 29.58 30.45 40.16 33.92 24.92 25.22 24.21 32.99 29.96 29.53 21.20 37.88 30.32 24.80 13.33 29.88 33.11 19.62 19.16 19	32.29
Idefics-9B-Instruct [137] 29.74 31.13 40.39 30.59 26.46 33.63 22.56 34.38 25.51 26.71 21.60 27.78 27.47 32.80 24.67 23.41 32.66 23.08 21.39	
	37.43
InstructBLIP-78 [56] 31.80 30.95 42.12 26.92 24.92 28.09 21.65 34.58 31.58 29.23 22.40 30.30 28.95 27.47 23.00 24.82 32.88 19.81 21.64	30.57
	26.57
Mini-Gemini-7B [141] 32.17 31.09 29.69 39.16 31.85 28.26 10.38 35.58 29.96 28.78 20.80 34.34 29.58 36.53 24.00 31.76 22.45 25.96 18.56	29.43
MMAlaya [154] 32.19 32.30 41.20 35.14 32.15 34.17 27.82 35.09 28.34 30.27 18.00 46.97 20.21 31.20 16.00 34.59 32.28 23.65 22.93	30.29
Yi-VL-6B [7] 34.82 34.31 41.66 39.16 26.62 30.23 31.88 38.01 26.72 24.93 25.20 37.37 29.58 31.20 32.33 30.59 36.71 24.81 23.18	31.43
Qwen-VL-Chat [18] 35.07 36.96 38.09 40.56 38.00 32.20 25.71 44.07 24.70 30.56 24.00 40.91 29.37 36.53 26.00 27.29 35.14 16.54 20.10	34.00
CogVLM-Chat [249] 35.23 36.08 40.97 30.77 27.69 32.74 19.40 41.10 36.84 34.72 24.00 40.91 36.74 37.33 26.00 33.65 36.56 20.19 23.95	26.57
mPLUG-Owl2 [259] 35.62 36.21 37.51 41.08 30.92 38.10 27.82 41.59 28.34 32.79 22.40 40.91 24.74 38.27 23.33 36.59 33.48 20.58 23.01	32.86
Emu2-Chat [237] 36.50 37.59 43.27 47.73 26.31 40.07 28.12 44.00 36.44 28.49 20.40 31.82 26.74 37.60 26.67 29.76 33.63 23.27 26.43	29.43
OmniLMM-12B [261] 37.89 39.30 39.82 40.56 32.62 37.57 24.81 46.68 35.63 35.01 27.60 57.58 28.42 34.00 25.00 29.18 34.46 24.42 27.54	40.29
LLAVA-V1.5-7B [148] 38.23 37.96 45.45 34.27 30.92 41.32 21.65 44.68 34.01 27.74 23.60 43.43 28.00 42.13 29.00 35.06 33.41 22.12 23.61	29.14
XComposer2 [62] 38.68 39.20 41.89 37.59 33.69 40.79 22.26 45.87 36.44 32.94 27.20 58.59 26.11 36.40 43.67 37.29 32.06 23.46 27.80	32.86
TransCore-M [3] 38.86 38.70 40.74 41.78 20.77 35.06 34.74 45.69 32.39 32.94 24.40 44.95 31.05 38.93 27.00 33.76 33.86 23.46 25.49	31.14
InternVL-Chat-V1.5 [46] 38.86 39.73 43.84 44.58 34.00 33.99 31.28 45.59 33.20 38.28 32.40 42.42 31.89 42.80 27.00 36.82 34.76 23.27 24.72	32.57
LLAVA-InternLM2-7b [54] 40.07 40.45 39.82 37.94 30.62 35.24 29.77 48.97 34.01 25.96 20.80 53.03 30.95 42.67 32.00 39.88 32.43 21.73 24.38	38.00
DeepSeek-VL-7B [155] 41.73 43.43 38.43 47.03 42.31 37.03 26.47 51.11 33.20 31.16 26.00 44.95 36.00 58.13 36.33 47.29 34.91 18.08 25.49	39.43
MiniCPM-V2 [257] 41.79 42.54 40.74 43.01 36.46 37.57 27.82 51.08 28.74 29.08 26.80 47.47 37.05 46.40 25.33 46.59 35.89 22.31 23.44	31.71
Proprietary LVLMs	
Claude3-Opus [13] 32.37 32.44 1.61 39.51 34.31 31.66 12.63 39.26 28.74 30.86 22.40 37.37 25.79 41.07 29.33 33.18 31.31 21.35 23.87	4.00
Qwen-VL-Max [18] 41.34 42.16 32.68 44.58 31.38 40.79 10.68 50.53 32.79 44.36 29.20 51.52 41.37 58.00 30.67 41.65 26.95 25.00 24.64	39.14
GPT-4V [5] 42.50 44.08 29.92 48.95 44.00 37.39 12.93 52.88 32.79 44.21 32.80 63.64 39.89 54.13 37.00 50.59 27.55 23.08 25.75	37.43
Gemini 1.0 [240] 44.38 44.93 42.12 45.10 46.46 37.57 20.45 53.29 35.22 36.94 25.20 51.01 34.74 59.60 34.00 50.00 36.64 23.65 23.87	35.43
Gemini 1.5 [211] 47.42 48.36 35.0 56.12 51.23 47.58 2.26 55.33 38.87 48.07 30.00 76.26 51.05 75.87 46.33 62.24 20.57 27.69 30.54	40.57
GPT-40 [5] 53.53 53.96 38.32 61.01 57.08 49.02 46.62 61.45 46.56 56.38 34.00 75.25 53.79 69.47 48.67 65.88 33.93 22.88 29.51	39.43

the proportion of correct matches to the prediction length and the length of the ground-truth options, respectively. More details are shown in supplementary materials. If a model's output does not include clearly followed instructions to select an answer or letter options, we use ChatGPT-3.5-turbo-0613 to extract the answer. If an answer cannot be extracted, it is treated as an error.

Results

Analysis

After reviewing the evaluation results, we have drawn **2 conclusions** and identified **5 insufficiencies** that require further improvement in future LVLMs in the medical domain:

Conclusion 1. Medical tasks are still challenging for all LVLMs: Our GMAI-MMBench provides a comprehensive multitask challenge, revealing that even the most advanced model, GPT-40, is limited to an accuracy of around 54% (see Table 2 and Table 3). This does not meet the clinical requirement and indicates that all current LVLMs in the medical domain still require significant improvement.

Conclusion 2. Open-source models are catching up to the commercialized models: In the comparison between open-source and commercialized models, most open-source models lag behind their commercialized counterparts. Leading open-source models such as MedDr and DeepSeek-

Table 3: Results for single-choice questions of different LVLMs on departments. The best-performing model in each category is **in-bold**, and the second best is <u>underlined</u>. Abbreviations: the full terms of all departments are listed in Table 6 of supplementary material

Model name (val) (test) CS D E GH GB H ID LMP NH N OG OM O OS ENT/HNS PM NM UM N OS ENT/HNS PM NM UM N OS ENT/HNS PM OS ENT/HNS PM OS OS ENT/HNS PM OS OS OS OS OS OS OS O		10 11	0 11								-										
Med-Flamingo [181] 12,74	Model name	Overall (val)	Overall (test)	CS	D	E	GH	GS	H	ID			N	OG	OM	O	os				-
Med-Flamingo 181 1.24 11.64 11.76 12.49 10.00 10.88 9.33 5.42 7.28 10.05 12.00 10.91 12.88 14.89 15.37 12.40 13.43 12.89 14.92 10.47	Random	25.70	25.94	22.82	25.19	21.00	25.97	22.24	24.45	31.13	28.99	22.86	24.00	29.15	27.77	30.36	25.92	22.53	24.74	22.87	29.19
LLAVA-Med[138]]	Medical :	Special N	Model										
Qlim-MedV-LChart [149]	Med-Flamingo [181]						10.88							12.88					12.89		
RadFM [254]	LLaVA-Med [138]			26.12	20.20	29.00	20.31	16.30	18.46	15.23	21.84	20.86	16.73	21.69	19.23	20.18	18.38	20.99	16.87		
MedDr	Qilin-Med-VL-Chat [149]		22.06		21.06	15.50	22.09	18.98	17.33	17.88	22.92	31.14	29.82	20.00	21.83	25.55	19.07	14.81	29.42	22.17	22.29
VisualCLM-6B [61] 29.58 30.45 52.71 25.95 14.00 31.69 22.06 25.17 30.46 25.59 30.29 59.27 15.93 29.97 37.79 30.09 23.61 32.85 38.19 23.03 Idefice-9B-Instruct [137] 29.74 31.13 19.76 33.98 21.00 30.08 24.46 26.66 50.33 28.74 36.00 58.55 36.27 29.64 36.76 36.07 24.38 31.36 32.04 29.19 Instruct BLIP-FIS [56] 31.80 30.95 27.06 28.99 77.50 34.24 21.78 25.84 43.05 29.11 43.09 27.46 28.64 31.99 34.58 30.25 30.76 41.09 31.98 Mini-Gemini-7B [141] 32.17 31.09 34.59 36.63 23.50 35.74 23.46 19.80 41.06 25.91 40.86 56.00 19.32 21.63 35.73 35.83 33.95 40.57 29.14 29.58 Mini-Gemini-7B [141] 32.17 31.09 34.59 36.83 30.25 30.27 30.74 27.64 15.66 32.85 36.02 30.25 30.25 30.25 30.25 30.25 Mini-Gemini-7B [141] 32.17 31.09 34.59 36.80 27.30 32.91 27.23 45.70 32.56 44.29 63.57 35.95 35.73 39.93 35.73 39.90 35.25 36.21 32.85 Mini-Gemini 1.64 31.83 39.76 40.50 41.00 33.46 27.02 23.62 47.76 24.22 23.62 47.76 24.22 23.62 47.76 24.22 23.62 47.76 24.22 23.62 47.76 24.22 23.62 47.76 24.22 24.14 24.24	RadFM [254]		22.93	24.24	23.02	20.00	20.59	20.83		28.48			32.00	16.95	26.90	26.25		26.54	25.19	23.74	
VisualCIM-08 [61] 29.58 30.45 52.71 25.95 14.00 31.69 22.06 25.17 30.42 25.50 30.29 59.72 15.93 29.97 37.79 30.09 23.61 32.85 38.19 23.03 10 10 10 10 10 10 10	MedDr [95]	41.95	43.69	53.18	45.28	33.00	44.78	28.03	29.91	47.68	35.22	38.29	78.55	25.08	49.53	45.31	52.09	48.61	52.36	54.21	39.90
Idefices-9B-Instruct [137] 29.74 31.13 97.6 33.98 21.00 30.08 24.46 26.66 50.33 28.74 36.00 58.55 36.27 29.64 36.76 36.07 24.38 31.36 32.04 29.19 21.08									Open-So	ource LV	LMs										
InstructBIIP-7B [56] 31.80 30.95 27.06 28.99 17.50 34.24 21.78 25.84 43.05 29.15 19.14 53.09 27.46 27.84 31.99 34.58 30.25 30.76 41.09 31.28	VisualGLM-6B [61]			52.71		14.00	31.69	22.06	25.17	30.46		30.29	59.27			37.79	30.09	23.61	32.85		
Mini-Gemini-TB[141] 32.17 31.09 34.59 39.63 23.50 35.74 23.46 19.80 41.06 25.91 40.86 56.00 19.32 21.63 35.73 35.83 33.95 40.57 29.14 29.56 29.00 40.84 29.00 40.86 40.86 29.00 40.86 29.00 40.86 29.00 40.86 40.86 29.00 40.86 29.00 40.86 40.86 29.00 40.86 29.00 40.86 29.00 40.86 40.86 29.00 40.86 40.86 29.00 40.86 40.86 29.00 40.86 40.86 29.00 40.86 40.86 29.00 40.86 40.86 29.00 40.86 40.86 29.00 40.86 29.00 40.86 40.86 29.00 40.86 40.86 29.00 40.86 29.00 40.8	Idefics-9B-Instruct [137]			19.76												36.76	36.07		31.36	32.04	
MAMJaya [154] 32.19 32.30 71.06 37.68 38.00 28.30 27.40 27.64 51.66 32.39 28.86 83.64 29.49 27.37 35.92 36.70 20.99 27.53 29.43 28.08 27.40 27.64 27.6	InstructBLIP-7B [56]	31.80	30.95	27.06	28.99	17.50	34.24	21.78	25.84	43.05	29.15	19.14	53.09	27.46	28.64	31.99	34.58	30.25	30.76	41.09	31.28
Yi-Vi-Chi [7] 34.82 34.31 39.76 43.76 56.00 27.30 25.91 27.23 45.70 32.56 44.29 65.45 47.46 45.38 39.00 35.39 25.46 29.77 39.06 35.22 (20cm-Vi-Chat [18] 5.07 36.69 36.47 39.63 45.50 27.08 20.79 27.64 69.93 30.2 52.77 05.55 17.00 37.09 47.13 36.70 39.37 46.67 38.89 42.50 31.41 26.22 36.62 47.02 34.22 51.43 56.00 32.54 44.13 38.67 37.94 47.14 38.67 37.94 47.14 38.67 37.94 47.14 38.67 37.94 47.14 38.67 37.94 47.14 38.67 37.94 47.14 38.67 37.94 47.14 38.67 37.94 47.14 38.92	Mini-Gemini-7B [141]	32.17	31.09	34.59	39.63	23.50	35.74	23.46	19.80	41.06	25.91	40.86	56.00	19.32	21.63	35.73	35.83	33.95	40.57		
Qwen-VL-Chart [18] 35.07 36.96 36.47 39.63 36.50 70.88 20.79 27.64 60.93 30.23 52.57 70.55 37.29 47.13 39.37 46.67 34.57 37.63 47.88 39.90	MMAlaya [154]	32.19	32.30	71.06	37.68	38.00	28.30	27.40	27.64	51.66	32.39	28.86	83.64	29.49	27.37	35.92	36.70	20.99	27.53	29.43	28.08
CògVLM-Char [249] 35.23 36.08 30.59 38.98 42.50 31.41 26.22 23.62 47.70 30.50 36.91 38.98 42.50 31.41 26.22 23.62 47.70 30.68 41.10 43.91 29.19 BEMUZ-Chat [237] 35.62 36.21 47.76 40.60 41.00 33.46 27.22 28.16 51.66 33.41 28.81 43.34 35.70 27.78 41.61 39.76 30.51 37.59 37.50 27.53 35.88 27.50 34.41 28.49 29.35 60.63 34.00 64.73 28.81 44.79 43.20 37.69 37.50 41.86 43.18 35.34 MomiLMM-128 [261] 38.86 37.79 49.93 37.57 44.50 36.18 27.90 69.93 37.46 48.00 37.69 42.33 37.79 42.13 30.00 43.81 34.79 42.44 48.80 31.19 42.14 44.89 42.90 33.60 43.87	Yi-VL-6B [7]	34.82	34.31	39.76	43.76	56.00	27.30	25.91	27.23	45.70	32.56	44.29	65.45	47.46	36.38	39.00	35.39	25.46	29.77	39.06	35.22
mPLUG-Ow12 [259] 35.62 36.21 47.76 40.50 41.00 33.46 27.22 28.16 51.66 33.14 38.86 68.73 16.27 38.58 43.34 35.70 27.8 41.61 39.76 30.91 Emu2-Chat [2371] 63.60 37.59 27.53 35.83 27.50 34.14 28.49 29.35 60.62 36.69 34.00 64.73 28.81 44.79 42.0 34.00 37.50 41.66 43.18 35.70 37.50 41.61 39.76 30.91 Emu2-Chat [218] 37.89 39.30 39.53 37.46 41.50 36.18 27.36 28.00 69.93 37.46 55.43 80.00 31.19 35.71 44.89 42.49 28.24 43.80 51.19 42.86 28.24 28.24 43.80 51.19 42.86 43.18 34.24 43.80 51.19 42.86 43.18 34.24 43.80 51.19 42.86 43.18 34.24 43.80 51.19 42.86 43.18 34.24 43.80 51.19 42.86 43.18 34.24 43.80 51.19 42.86 43.18 34.24 43.80 51.19 42.86 43.18 34.24 43.80 51.19 42.86 43.18 34.24 43.80 51.19 42.86 43.18 34.24 43.80 51.19 42.86 43.18 34.24 43.80 51.19 42.86 43.18 34.24 43.18 43.24 43.18 43.24 43.24 43.18 43.24	Qwen-VL-Chat [18]	35.07	36.96	36.47	39.63	36.50	27.08	20.79	27.64	60.93	30.23	52.57	70.55	37.29	47.13	39.37	46.67	34.57	37.63	47.88	39.90
Emu2-Char [237] 36.50 37.59 27.53 35.88 27.50 34.41 28.49 29.35 60.26 37.60 60.93 37.60 37	CogVLM-Chat [249]			30.59	38.98	42.50			23.62	47.02	34.22	51.43	56.00	32.54	44.13	38.67	37.94	30.86	41.11	45.91	
OmailAM-12B [261] 37.89 39.30 39.53 37.46 41.50 36.18 273.6 28.00 60.93 37.46 55.43 80.00 31.19 35.71 44.89 42.49 42.84 43.80 51.19 42.86 LAVA-V1.5-B148] 38.23 37.96 42.53 37.57 44.50 36.18 27.30 27.99 42.91 49.01 31.30 40.0 68.36 27.12 45.39 42.46 42.80 33.80 44.20 41.21 38.92 XComposer2 [62] 38.68 39.20 32.71 42.13 70.50 33.13 29.62 27.02 54.30 34.05 23.14 83.86 64.51 44.75 44.75 44.81 45.73 34.80 47.19 47.18	mPLUG-Owl2 [259]		36.21	47.76	40.50	41.00	33.46		28.16	51.66	33.14	38.86	68.73	16.27	38.58	43.34	35.70	27.78	41.61	39.76	
LLAVA-V1.5-78 [148] 38.23 37.96 42.35 37.57 44.50 36.13 27.99 24.91 49.01 31.31 34.00 68.36 27.12 45.39 42.46 42.80 33.80 44.20 42.13 89.22 32.71 42.15 89.22 32.71 42.15 89.22 32.71 42.15 89.22 32.71 42.15 89.22 32.71 42.15 89.22 32.71 42.15 89.22 32.71 42.15 89.22 32.71 42.15 89.22 32.71 42.15 89.22 32.71 42.15 89.22 32.71 42.15 42.71 42.75	Emu2-Chat [237]		37.59	27.53	35.83	27.50	34.41		29.35	60.26	36.63	34.00	64.73	28.81	44.79	43.20	37.69	37.50	41.86	43.18	35.34
XComposer2 [62] 38.68 39.20 32.71 42.13 70.50 33.13 29.62 27.02 54.30 34.05 23.14 83.64 39.66 46.53 44.23 42.79 42.78 42	OmniLMM-12B [261]					41.50	36.18						80.00	31.19	35.71	44.89	42.49	28.24	43.80	51.19	
Trans-Cne-M[3]	LLAVA-V1.5-7B [148]	38.23	37.96	42.35	37.57	44.50	36.13	27.99	24.91	49.01	31.31	34.00	68.36	27.12	45.39	42.46	42.80	33.80	44.20	41.21	38.92
$ \begin{array}{llllllllllllllllllllllllllllllllllll$	XComposer2 [62]			32.71	42.13		33.13				34.05		83.64			44.23	45.73	28.86	45.55		
LLAVA-InternLM2-7b[54] 40.07 40.45 43.53 40.72 60.50 34.74 30.12 27.44 51.66 33.39 50.86 74.55 26.44 49.13 42.74 43.12 31.94 50.87 47.01 39.04 beposeex-LV-17B[155] 41.73 43.43 60.00 43.87 47.50 45.12 82.2 31.20 46.36 32.97 52.96 67.64 61.36 49.27 42.3 49.97 52.78 45.00 53.63 38.79 Mim(PM-V2[257] 41.79 42.54 37.88 43.65 35.50 42.67 26.49 29.24 37.75 33.31 59.71 67.27 38.64 50.87 42.64 50.59 40.90 51.07 57.81 35.10 Proprietury-LVLMs Proprietury-LVLMs 42.16 50.59 47.23 74.00 40.68 29.03 26.71 58.94 34.05 62.29 82.45 25.14 66.91 15.93 35.25 41.06 36.07 37.50 40.67 35.40 43.24 43.89 43.65 43.	TransCore-M [3]	38.86		39.06	43.87	24.50	40.18	29.08	30.79	52.98	32.48	38.86	66.91	42.37	42.79	44.75	40.44	36.73	34.00		35.71
$ \begin{array}{c ccccccccccccccccccccccccccccccccccc$	InternVL-Chat-V1.5 [46]	38.86	39.73		44.84	53.50	37.07	26.63	31.61	60.26	34.14	36.29	67.27	37.63		47.13	38.69	41.98	39.17	37.55	
$ \begin{array}{c ccccccccccccccccccccccccccccccccccc$	LLAVA-InternLM2-7b [54]	40.07		43.53	40.72	60.50	34.74				33.39		74.55	26.44				31.94	50.87		
Proprietary LVLMs	DeepSeek-VL-7B [155]																				
Claude2-Opus [13] 32.37 32.44 38.59 34.42 43.50 27.97 22.96 23.62 52.32 25.42 25.14 66.91 15.93 35.25 41.06 36.07 37.50 40.67 35.40 34.24	MiniCPM-V2 [257]	41.79	42.54	37.88	43.65	35.50	42.67	26.49	29.24	37.75	33.31	59.71	67.27	38.64	50.87	42.64	50.59	40.90	51.07	57.81	35.10
Qwen-VL-Max [18] 41.34 42.16 50.59 47.23 74.00 40.68 29.03 26.71 58.94 43.05 62.29 85.45 27.80 44.39 43.90 42.99 48.61 49.38 51.13 40.52 Geriani 1.0 [240] 44.38 44.93 57.74 46.25 57.50 36.40 28.67 27.80 45.03 38.21 55.77 86.55 40.89 48.01 49.04 48.41 44.60 51.87 53.98 40.89 Gemini 1.5 [211] 47.42 48.36 55.29 58.18 50.05 36.59 29.86 56.95 36.85 58.00 88.00 47.46 48.13 51.19 46.8 51.13 40.52 Gemini 1.5 [211] 47.42 48.36 55.29 58.18 50.05 36.59 29.86 56.95 36.85 58.00 88.00 47.46 48.13 51.19 56.80 56.50 59.78 31.65									Proprie	tary LVI	.Ms										
CPT-4V [5] 42.50 44.08 64.00 44.95 58.50 42.45 30.03 29.40 58.28 32.31 54.57 83.27 37.63 48.26 49.04 48.41 44.60 51.87 53.98 40.89 Gemini 1.0 [240] 44.38 44.93 57.74 46.25 57.50 36.49 27.80 45.05 46.85 45.55 40.68 51.74 47.45 55.64 50.64 47.83 51.89 48.93 57.41 46.25 57.03 38.21 58.57 86.55 40.89 46.55 40.89 48.00 48.26 49.04 48.41 44.60 51.87 53.98 40.89 Gemini 1.5 [211] 47.42 48.36 52.29 50.81 54.00 50.98 59.86 59.79 38.88 58.00 88.00 47.64 48.13 51.19 56.80 56.50 59.78 31.65 49.24 48.41 47.64 58.88 51.19 56.88 64.51 56.50 59.78 3	Claude3-Opus [13]																				
Gemini I.0 [240] 44.38 44.93 57.41 46.25 57.50 36.40 28.67 27.80 45.03 38.21 58.57 86.55 40.68 51.74 47.45 55.64 50.46 47.83 61.58 41.87 Gemini 1.5 [211] 47.42 48.36 55.29 50.81 54.00 51.05 36.59 29.86 56.95 36.88 58.00 88.00 47.46 48.13 51.19 56.88 64.51 56.50 59.78 31.65	Qwen-VL-Max [18]		42.16	50.59	47.23	74.00	40.68	29.03	26.71	58.94	34.05	62.29	85.45	27.80	44.39	43.90	42.99	48.61	49.38		40.52
Gemini 1.5 [211] 47.42 48.36 55.29 50.81 54.00 51.05 36.59 29.86 56.95 36.88 58.00 88.00 47.46 48.13 51.19 56.88 64.51 56.50 59.78 31.65	GPT-4V [5]																				
	Gemini 1.0 [240]	44.38	44.93	57.41	46.25	57.50	36.40	28.67	27.80	45.03	38.21	58.57	86.55	40.68	51.74	47.45	55.64	50.46	47.83	61.58	41.87
GPT-40 [5] $\begin{bmatrix} 53.53 & 53.96 & 66.82 & 48.53 & 64.50 & 55.94 & 35.10 & 48.53 & 74.17 & 43.52 & 64.57 & 91.64 & 37.63 & 57.88 & 55.21 & 62.80 & 66.98 & 58.39 & 64.60 & 46.18 & 64.60 & 66.98 &$	Gemini 1.5 [211]																				
	GPT-4o [5]	53.53	53.96	66.82	48.53	64.50	55.94	35.10	48.53	74.17	43.52	64.57	91.64	37.63	57.88	55.21	62.80	66.98	58.39	64.60	46.18

VL-7B, although not as accurate as GPT-4o, have surpassed Claude3 Opus and Qwen-VL-Max, approaching the performance of GPT-4V. This suggests that open-source models in the medical field are gradually catching up to the top-performing commercialized models.

Insufficiency 1. Performance on different clinical VQA tasks needs improvement: Table 2 shows that the best-performing clinical VQA tasks are Disease Diagnosis (DD) and Nervous Tissue (NT), with models exceeding the random baseline by an average of over 10%. However, in clinical VQA tasks such as Severity Grading (SG) and Attribute Recognition (AR), most LVLMs face challenges, and most of them perform worse than the random baseline. Overall, despite the advanced models like GPT-40 and Gemini 1.5 significantly outperforming the random baseline, there remains a substantial gap between their performance and the requirements of real-world applications, indicating that all the models still need more specialized medical knowledge for training.

Insufficiency 2. The performance across different departments needs further balancing: In examining performance across different medical departments, as shown in Table 3, we found that the Infectious Diseases (ID) and Neurosurgery (N) departments performed the best. In contrast, departments such as General Surgery (GS) and Obstetrics and Gynecology (OG) showed a need for improvement, as the performance of all models in these areas did not significantly exceed the random baseline compared to other departments. This indicates that current large models exhibit specialization biases, suggesting that future development of LVLMs aiming to achieve general medical AI should focus on balancing capabilities across all departments.

Insufficiency 3. The LVLMs are not robust among different perceptual types: As shown in Figure 4, models perform slightly better with contour-level perception compared to mask-level perception, and both outperform image-level perception (without annotation) significantly. However, bounding box-level perception shows the worst performance among all perceptual types, indicating that models are sensitive to this perceptual type. This evaluation underscores the need for LVLMs to address robustness issues across different perceptual types, which is crucial for their effectiveness in interactive applications.

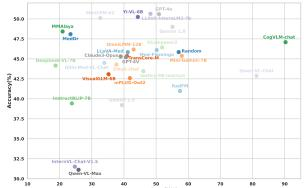

Figure 5: Overall results for multiple-choice questions of different models.

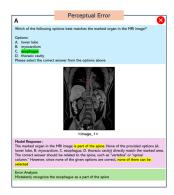



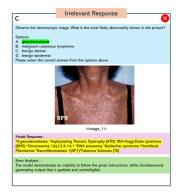

Figure 6: Three examples of error cases. **A:** Question misunderstanding. **B:** Perceptual Errors. **C:** Lack of Knowledge. More studies can be found in the appendix.

Insufficiency 4. Medical-specific models need to enhance their instruction tuning: Interestingly, medical-specific models significantly underperform compared to general models, despite being trained and fine-tuned directly on relevant medical data. Specifically, LLaVA-Med is fine-tuned from the LLaVA model series in the medical field, but its performance is even worse than LLAVA-V1.5-7B. The primary reason for the poor performance of these medical-specific models is their inability to follow instructions correctly and their failure to understand or answer medical-related questions accurately. Detailed analysis can be found in the case study and supplementary materials sections on medical model analysis. Among these, the best-performing medical-specific model is MedDr, which is fine-tuned from the InternVL series and successfully surpasses the InternVL-Chat-V1.5. Unlike other medical-specific models that derive instruction-tuning data from papers, online sources, and books, MedDr builds its dataset based on high-quality medical image classification datasets. This result suggests that the quality of currently available medical instruction tuning datasets on the internet needs improvement and highlights the effectiveness of MedDr's dataset construction strategy, serving as a valuable reference for future medical-specific models.

Insufficiency 5. The performance of most LVLMs on multiple-choice questions needs improvement: Based on our tests, none of the models can totally match the correct answers (they always miss or over-select), so we adopt a relatively loose evaluation method for multiple-choice questions: using multi-choice hit rate (${\rm ACC_{mcq}}$) and recall rate (${\rm Recall_{mcq}}$). The experimental results are shown in Figure 5. Using this method, we found that most models have an accuracy rate of around 40%-50% and a recall rate of around 40%-60%. Surprisingly, InternVL-Chat-V1.5 and Qwen-VL-Max performed well in single-choice questions but showed very poor recall and accuracy rates in multiple-choice questions. In contrast, Qwen-VL-Chat and CogVLM-Chat, which performed relatively poorly in single-choice questions, achieved very high recall rates and moderate accuracy rates in multiple-choice questions, especially CogVLM-Chat with over 90% recall rate. Nonetheless, even with this less strict evaluation method, all models had accuracy rates below 55%, indicating that there is still significant room for improvement in answering multiple-choice questions.

Case Study

We further analyze the results by requiring the models to output content beyond the provided options and explain their reasoning process. This approach helps us better understand the causes of errors. Through detailed testing and analysis, we identify 5 typical errors present in the LVLMs:

Question misunderstanding: This occurs when the model incorrectly understands the purpose of the question, leading to an inability to provide a correct response. As shown in Figure 6A, the model is asked to answer a multiple-choice question, but it describes the problem or repeats the options rather than choosing an option.

Perceptual Error: These errors occur when there is a mislocation or misrecognition of image content. This means that the model's understanding or interpretation of the visual content is incorrect, leading to an inaccurate response. As shown in Figure 6B, the model mistakenly identifies the esophagus as the spine, suggesting that while the model can locate the target on the image (The annotated esophagus is very close to the spine), it makes an error in perceiving the masked content.

Lack of knowledge: While the model can recognize text and images, it makes errors in specific areas that require specific knowledge, indicating a deficiency in relevant training or fine-tuning in those areas. For example, in Figure 6C, the model incorrectly identifies the staining method as Ziehl-Neelsen and misrecognizes the blue-stained structure as Mycobacterium tuberculosis, where it is actually a white blood cell stained with Giemsa or Wright stain. This error indicates the model's lack of knowledge in experimental medicine.

Irrelevant Responses: This error indicates the model fails to generate a readable answer, which is easily found in medical-specific models like RadFM. Examples are listed in the appendix.

Reject to Answer: Some models, especially proprietary LVLMs like GPT-4V, GPT-4o, Gemini 1.0, and Gemini 1.5, commonly refuse to provide an answer due to policy reasons, because safety is crucial according to the commercial rules and regulations. Many potentially risky responses are declined to ensure compliance with guidelines. Those models' strict adherence to safety protocols and ethical standards limits response capabilities in certain domains.

Conclusion

The development of GMAI-MMBench as a benchmark for evaluating LVLMs' capabilities represents a significant advancement in the pursuit of general medical AI. GMAI-MMBench epitomizes the expertise of skilled medical professionals, serving as a pivotal guide for advancing large models toward GMAI by testing the limits of current LVLMs. Owing to the extensive and diverse source of GMAI-MMBench, which comprises medical datasets annotated by professional healthcare providers worldwide, this benchmark can comprehensively evaluate the model's capability across various specific aspects. In this way, GMAI-MMBench can guide the model development at a more finegrained level, accelerating the development of robust and reliable GMAI systems. Moreover, this benchmark supports the advancement of interactive multimodal medical models by providing more perceptual modes and annotations that are commonly used by physicians in clinical practice, thereby creating a framework for their evaluation and improvement.

However, GMAI-MMBench, like all benchmarks, has its limitations. The manual curation process, despite being thorough, might introduce biases, and focusing solely on medical subjects may not fully meet the criteria for general medical AI as defined. Nevertheless, we assert that high performance on GMAI-MMBench is essential for demonstrating the extensive subject knowledge and expert-level reasoning skills required for general medical AI. Looking ahead, we intend to integrate human evaluations into GMAI-MMBench. This addition will offer a more grounded comparison between model capabilities and expert performance, providing insights into how close current AI systems are achieving general medical AI in the medical field.

Acknowledgement

This work was supported by the National Key Research and Development Program of China (Grant No. 2022ZD0160101). Additionally, the authors acknowledge the funding provided by the National Natural Science Foundation of China (Grant No. 62272450), which has been instrumental in facilitating the research and development efforts presented in this study.

References

- [1] https://peir.path.uab.edu/library/index.php?/category/2.
- [2] https://medpix.nlm.nih.gov/home.
- [3] https://github.com/PCIResearch/TransCore-M.
- [4] Michael D Abràmoff, James C Folk, Dennis P Han, Jonathan D Walker, David F Williams, Stephen R Russell, Pascale Massin, Beatrice Cochener, Philippe Gain, Li Tang, et al. Automated analysis of retinal images for detection of referable diabetic retinopathy. *JAMA ophthalmology*, 131(3):351–357, 2013.
- [5] Josh Achiam, Steven Adler, Sandhini Agarwal, Lama Ahmad, Ilge Akkaya, Florencia Leoni Aleman, Diogo Almeida, Janko Altenschmidt, Sam Altman, Shyamal Anadkat, et al. Gpt-4 technical report. *arXiv preprint arXiv:2303.08774*, 2023.

- [6] Hugo JWL Aerts, Emmanuel Rios Velazquez, Ralph TH Leijenaar, Chintan Parmar, Patrick Grossmann, Sara Carvalho, Johan Bussink, René Monshouwer, Benjamin Haibe-Kains, Derek Rietveld, et al. Decoding tumour phenotype by noninvasive imaging using a quantitative radiomics approach. *Nature communications*, 5(1):4006, 2014.
- [7] 01. AI, :, Alex Young, Bei Chen, Chao Li, Chengen Huang, Ge Zhang, Guanwei Zhang, Heng Li, Jiangcheng Zhu, Jianqun Chen, Jing Chang, Kaidong Yu, Peng Liu, Qiang Liu, Shawn Yue, Senbin Yang, Shiming Yang, Tao Yu, Wen Xie, Wenhao Huang, Xiaohui Hu, Xiaoyi Ren, Xinyao Niu, Pengcheng Nie, Yuchi Xu, Yudong Liu, Yue Wang, Yuxuan Cai, Zhenyu Gu, Zhiyuan Liu, and Zonghong Dai. Yi: Open foundation models by 01.ai, 2024.
- [8] Walid Al-Dhabyani, Mohammed Gomaa, Hussien Khaled, and Aly Fahmy. Dataset of breast ultrasound images. *Data in brief*, 28:104863, 2020.
- [9] Sharib Ali, Noha Ghatwary, Barbara Braden, Dominique Lamarque, Adam Bailey, Stefano Realdon, Renato Cannizzaro, Jens Rittscher, Christian Daul, and James East. Endoscopy disease detection challenge 2020. arXiv preprint arXiv:2003.03376, 2020.
- [10] Max Allan, Satoshi Kondo, Sebastian Bodenstedt, Stefan Leger, Rahim Kadkhodamohammadi, Imanol Luengo, Felix Fuentes, Evangello Flouty, Ahmed Mohammed, Marius Pedersen, et al. 2018 robotic scene segmentation challenge. arXiv preprint arXiv:2001.11190, 2020.
- [11] Max Allan, Alex Shvets, Thomas Kurmann, Zichen Zhang, Rahul Duggal, Yun-Hsuan Su, Nicola Rieke, Iro Laina, Niveditha Kalavakonda, Sebastian Bodenstedt, et al. 2017 robotic instrument segmentation challenge. *arXiv* preprint arXiv:1902.06426, 2019.
- [12] Mohamed Amgad, Habiba Elfandy, Hagar Hussein, Lamees A Atteya, Mai AT Elsebaie, Lamia S Abo Elnasr, Rokia A Sakr, Hazem SE Salem, Ahmed F Ismail, Anas M Saad, et al. Structured crowdsourcing enables convolutional segmentation of histology images. *Bioinformatics*, 35(18):3461–3467, 2019.
- [13] AI Anthropic. The claude 3 model family: Opus, sonnet, haiku. Claude-3 Model Card, 2024.
- [14] Michela Antonelli, Annika Reinke, Spyridon Bakas, Keyvan Farahani, Annette Kopp-Schneider, Bennett A Landman, Geert Litjens, Bjoern Menze, Olaf Ronneberger, Ronald M Summers, et al. The medical segmentation decathlon. *Nature communications*, 13(1):4128, 2022.
- [15] Guilherme Aresta, Teresa Araújo, Scotty Kwok, Sai Saketh Chennamsetty, Mohammed Safwan, Varghese Alex, Bahram Marami, Marcel Prastawa, Monica Chan, Michael Donovan, et al. Bach: Grand challenge on breast cancer histology images. *Medical image analysis*, 56:122–139, 2019.
- [16] Amanullah Asraf and Zabirul Islam. Covid19, pneumonia and normal chest x-ray pa dataset. *Mendeley Data*, 1:2, 2021.
- [17] Anas Awadalla, Irena Gao, Josh Gardner, Jack Hessel, Yusuf Hanafy, Wanrong Zhu, Kalyani Marathe, Yonatan Bitton, Samir Gadre, Shiori Sagawa, Jenia Jitsev, Simon Kornblith, Pang Wei Koh, Gabriel Ilharco, Mitchell Wortsman, and Ludwig Schmidt. Openflamingo: An open-source framework for training large autoregressive vision-language models. *arXiv preprint arXiv:2308.01390*, 2023.
- [18] Jinze Bai, Shuai Bai, Shusheng Yang, Shijie Wang, Sinan Tan, Peng Wang, Junyang Lin, Chang Zhou, and Jingren Zhou. Qwen-vl: A versatile vision-language model for understanding, localization, text reading, and beyond. *arXiv preprint arXiv:2308.12966*, 2023.
- [19] Jinze Bai, Shuai Bai, Shusheng Yang, Shijie Wang, Sinan Tan, Peng Wang, Junyang Lin, Chang Zhou, and Jingren Zhou. Qwen-vl: A versatile vision-language model for understanding, localization, text reading, and beyond, 2023.
- [20] Ujjwal Baid, Satyam Ghodasara, Suyash Mohan, Michel Bilello, Evan Calabrese, Errol Colak, Keyvan Farahani, Jayashree Kalpathy-Cramer, Felipe C Kitamura, Sarthak Pati, et al. The rsna-asnr-miccai brats 2021 benchmark on brain tumor segmentation and radiogenomic classification. *arXiv preprint arXiv:2107.02314*, 2021.

- [21] Spyridon Bakas, Hamed Akbari, Aristeidis Sotiras, Michel Bilello, Martin Rozycki, Justin Kirby, John Freymann, Keyvan Farahani, and Christos Davatzikos. Segmentation labels and radiomic features for the pre-operative scans of the tcga-lgg collection. *The cancer imaging archive*, 286, 2017.
- [22] Spyridon Bakas, Hamed Akbari, Aristeidis Sotiras, Michel Bilello, Martin Rozycki, Justin S Kirby, John B Freymann, Keyvan Farahani, and Christos Davatzikos. Advancing the cancer genome atlas glioma mri collections with expert segmentation labels and radiomic features. *Scientific data*, 4(1):1–13, 2017.
- [23] Spyridon Bakas, Mauricio Reyes, Andras Jakab, Stefan Bauer, Markus Rempfler, Alessandro Crimi, Russell Takeshi Shinohara, Christoph Berger, Sung Min Ha, Martin Rozycki, et al. Identifying the best machine learning algorithms for brain tumor segmentation, progression assessment, and overall survival prediction in the brats challenge. *arXiv preprint arXiv:1811.02629*, 2018.
- [24] Vivek Singh Bawa, Gurkirt Singh, Francis KapingA, Inna Skarga-Bandurova, Alice Leporini, Carmela Landolfo, Armando Stabile, Francesco Setti, Riccardo Muradore, Elettra Oleari, et al. Esad: Endoscopic surgeon action detection dataset. *arXiv preprint arXiv:2006.07164*, 2020.
- [25] Vivek Singh Bawa, Gurkirt Singh, Francis KapingA, Inna Skarga-Bandurova, Elettra Oleari, Alice Leporini, Carmela Landolfo, Pengfei Zhao, Xi Xiang, Gongning Luo, et al. The saras endoscopic surgeon action detection (esad) dataset: Challenges and methods. *arXiv preprint arXiv:2104.03178*, 2021.
- [26] Veronica Elisa Castillo Benítez, Ingrid Castro Matto, Julio César Mello Román, José Luis Vázquez Noguera, Miguel García-Torres, Jordan Ayala, Diego P Pinto-Roa, Pedro E Gardel-Sotomayor, Jacques Facon, and Sebastian Alberto Grillo. Dataset from fundus images for the study of diabetic retinopathy. *Data in brief*, 36:107068, 2021.
- [27] jljones BenO, Kumar H, Meg Risdal, Vadim Sherman MRao, Wendy Kan Vipul, and Yau Ben-Or. Intel & mobileodt cervical cancer screening, 2017.
- [28] Jorge Bernal, F Javier Sánchez, Gloria Fernández-Esparrach, Debora Gil, Cristina Rodríguez, and Fernando Vilariño. Wm-dova maps for accurate polyp highlighting in colonoscopy: Validation vs. saliency maps from physicians. *Computerized medical imaging and graphics*, 43:99–111, 2015.
- [29] Jorge Bernal, Nima Tajkbaksh, Francisco Javier Sanchez, Bogdan J Matuszewski, Hao Chen, Lequan Yu, Quentin Angermann, Olivier Romain, Bjørn Rustad, Ilangko Balasingham, et al. Comparative validation of polyp detection methods in video colonoscopy: results from the miccai 2015 endoscopic vision challenge. *IEEE transactions on medical imaging*, 36(6):1231– 1249, 2017.
- [30] Olivier Bernard, Alain Lalande, Clement Zotti, Frederick Cervenansky, Xin Yang, Pheng-Ann Heng, Irem Cetin, Karim Lekadir, Oscar Camara, Miguel Angel Gonzalez Ballester, et al. Deep learning techniques for automatic mri cardiac multi-structures segmentation and diagnosis: is the problem solved? *IEEE transactions on medical imaging*, 37(11):2514–2525, 2018.
- [31] Aditya Bharatha, Masanori Hirose, Nobuhiko Hata, Simon K Warfield, Matthieu Ferrant, Kelly H Zou, Eduardo Suarez-Santana, Juan Ruiz-Alzola, Anthony D'amico, Robert A Cormack, et al. Evaluation of three-dimensional finite element-based deformable registration of pre-and intraoperative prostate imaging. *Medical physics*, 28(12):2551–2560, 2001.
- [32] Patrick Bilic, Patrick Christ, Hongwei Bran Li, Eugene Vorontsov, Avi Ben-Cohen, Georgios Kaissis, Adi Szeskin, Colin Jacobs, Gabriel Efrain Humpire Mamani, Gabriel Chartrand, et al. The liver tumor segmentation benchmark (lits). *Medical Image Analysis*, 84:102680, 2023.
- [33] H Menze Bjoern, Jakab Andras, Bauer Stefan, Kalpathy-Cramer Jayashree, Farahani Keyvan, Kirby Justin, et al. The multimodal brain tumor image segmentation benchmark (brats). *IEEE Trans. Med. Imaging*, 34(10):1993–2024, 2015.

- [34] Andrew A Borkowski, Marilyn M Bui, L Brannon Thomas, Catherine P Wilson, Lauren A DeLand, and Stephen M Mastorides. Lung and colon cancer histopathological image dataset (lc25000). arXiv preprint arXiv:1912.12142, 2019.
- [35] Attila Budai, Rⁱⁱudiger Bock, Andreas Maier, Joachim Hornegger, and Georg Michelson. Robust vessel segmentation in fundus images. *International journal of biomedical imaging*, 2013(1):154860, 2013.
- [36] Wouter Bulten, Kimmo Kartasalo, Po-Hsuan Cameron Chen, Peter Striom, Hans Pinckaers, Kunal Nagpal, Yuannan Cai, David F Steiner, Hester Van Boven, Robert Vink, et al. Artificial intelligence for diagnosis and gleason grading of prostate cancer: the panda challenge. *Nature medicine*, 28(1):154–163, 2022.
- [37] Evan Calabrese, Javier E Villanueva-Meyer, Jeffrey D Rudie, Andreas M Rauschecker, Ujjwal Baid, Spyridon Bakas, Soonmee Cha, John T Mongan, and Christopher P Hess. The university of california san francisco preoperative diffuse glioma mri dataset. *Radiology: Artificial Intelligence*, 4(6):e220058, 2022.
- [38] Gabriele Campanella, Matthew G Hanna, Luke Geneslaw, Allen Miraflor, Vitor Werneck Krauss Silva, Klaus J Busam, Edi Brogi, Victor E Reuter, David S Klimstra, and Thomas J Fuchs. Clinical-grade computational pathology using weakly supervised deep learning on whole slide images. *Nature medicine*, 25(8):1301–1309, 2019.
- [39] Aaron Carass, Snehashis Roy, Amod Jog, Jennifer L Cuzzocreo, Elizabeth Magrath, Adrian Gherman, Julia Button, James Nguyen, Ferran Prados, Carole H Sudre, et al. Longitudinal multiple sclerosis lesion segmentation: resource and challenge. *NeuroImage*, 148:77–102, 2017.
- [40] C. Cardenas, A. Mohamed, G. Sharp, M. Gooding, H. Veeraraghavan, and J. & Yang. Data from aapm rt-mac grand challenge 2019. *The Cancer Imaging Archive*, 2019.
- [41] Ling-Ping Cen, Jie Ji, Jian-Wei Lin, Si-Tong Ju, Hong-Jie Lin, Tai-Ping Li, Yun Wang, Jian-Feng Yang, Yu-Fen Liu, Shaoying Tan, et al. Automatic detection of 39 fundus diseases and conditions in retinal photographs using deep neural networks. *Nature communications*, 12(1):4828, 2021.
- [42] Santiago Cepeda, Sergio García-García, Ignacio Arrese, Francisco Herrero, Trinidad Escudero, Tomás Zamora, and Rosario Sarabia. The río hortega university hospital glioblastoma dataset: A comprehensive collection of preoperative, early postoperative and recurrence mri scans (rhuh-gbm). *Data in Brief*, 50:109617, 2023.
- [43] Lin Chen, Jinsong Li, Xiaoyi Dong, Pan Zhang, Conghui He, Jiaqi Wang, Feng Zhao, and Dahua Lin. Sharegpt4v: Improving large multi-modal models with better captions, 2023.
- [44] Lin Chen, Jinsong Li, Xiaoyi Dong, Pan Zhang, Yuhang Zang, Zehui Chen, Haodong Duan, Jiaqi Wang, Yu Qiao, Dahua Lin, et al. Are we on the right way for evaluating large vision-language models? *arXiv preprint arXiv:2403.20330*, 2024.
- [45] Pingjun Chen. Knee osteoarthritis severity grading dataset. *Mendeley Data*, 1(10.17632), 2018.
- [46] Zhe Chen, Weiyun Wang, Hao Tian, Shenglong Ye, Zhangwei Gao, Erfei Cui, Wenwen Tong, Kongzhi Hu, Jiapeng Luo, Zheng Ma, et al. How far are we to gpt-4v? closing the gap to commercial multimodal models with open-source suites. *arXiv preprint arXiv:2404.16821*, 2024.
- [47] Zhe Chen, Jiannan Wu, Wenhai Wang, Weijie Su, Guo Chen, Sen Xing, Muyan Zhong, Qinglong Zhang, Xizhou Zhu, Lewei Lu, Bin Li, Ping Luo, Tong Lu, Yu Qiao, and Jifeng Dai. Internvl: Scaling up vision foundation models and aligning for generic visual-linguistic tasks. arXiv preprint arXiv:2312.14238, 2023.
- [48] R Chitalia et al. Expert tumor annotations and radiomic features for the ispy1/acrin 6657 trial data collection. *The Cancer Imaging Archive*, 2022.

- [49] Stephanie J Chiu, Yuliya Lokhnygina, Adam M Dubis, Alfredo Dubra, Joseph Carroll, Joseph A Izatt, and Sina Farsiu. Automatic cone photoreceptor segmentation using graph theory and dynamic programming. *Biomedical optics express*, 4(6):924–937, 2013.
- [50] Stephanie J Chiu, Cynthia A Toth, Catherine Bowes Rickman, Joseph A Izatt, and Sina Farsiu. Automatic segmentation of closed-contour features in ophthalmic images using graph theory and dynamic programming. *Biomedical optics express*, 3(5):1127–1140, 2012.
- [51] Muhammad EH Chowdhury, Tawsifur Rahman, Amith Khandakar, Rashid Mazhar, Muhammad Abdul Kadir, Zaid Bin Mahbub, Khandakar Reajul Islam, Muhammad Salman Khan, Atif Iqbal, Nasser Al Emadi, et al. Can ai help in screening viral and covid-19 pneumonia? *Ieee Access*, 8:132665–132676, 2020.
- [52] Joseph Paul Cohen, Paul Morrison, Lan Dao, Karsten Roth, Tim Q Duong, and Marzyeh Ghassemi. Covid-19 image data collection: Prospective predictions are the future. *arXiv* preprint arXiv:2006.11988, 2020.
- [53] Olivier Commowick, Michaⁱⁱel Kain, Romain Casey, Roxana Ameli, Jean-Christophe Ferré, Anne Kerbrat, Thomas Tourdias, Frédéric Cervenansky, Sorina Camarasu-Pop, Tristan Glatard, et al. Multiple sclerosis lesions segmentation from multiple experts: The miccai 2016 challenge dataset. *Neuroimage*, 244:118589, 2021.
- [54] XTuner Contributors. Xtuner: A toolkit for efficiently fine-tuning llm. https://github.com/InternLM/xtuner, 2023.
- [55] Qian Da, Xiaodi Huang, Zhongyu Li, Yanfei Zuo, Chenbin Zhang, Jingxin Liu, Wen Chen, Jiahui Li, Dou Xu, Zhiqiang Hu, et al. Digestpath: A benchmark dataset with challenge review for the pathological detection and segmentation of digestive-system. *Medical Image Analysis*, 80:102485, 2022.
- [56] Wenliang Dai, Junnan Li, Dongxu Li, Anthony Meng Huat Tiong, Junqi Zhao, Weisheng Wang, Boyang Li, Pascale N Fung, and Steven Hoi. Instructblip: Towards general-purpose vision-language models with instruction tuning. *Advances in Neural Information Processing Systems*, 36, 2024.
- [57] Parisa Karimi Darabi. Diagnosis of diabetic retinopathy.
- [58] Coen De Vente, Koenraad A Vermeer, Nicolas Jaccard, He Wang, Hongyi Sun, Firas Khader, Daniel Truhn, Temirgali Aimyshev, Yerkebulan Zhanibekuly, Tien-Dung Le, et al. Airogs: artificial intelligence for robust glaucoma screening challenge. *IEEE transactions on medical imaging*, 2023.
- [59] Yang Deng, Ce Wang, Yuan Hui, Qian Li, Jun Li, Shiwei Luo, Mengke Sun, Quan Quan, Shuxin Yang, You Hao, et al. Ctspine1k: A large-scale dataset for spinal vertebrae segmentation in computed tomography. *arXiv* preprint arXiv:2105.14711, 2021.
- [60] Andres Diaz-Pinto, Sandra Morales, Valery Naranjo, Thomas K¨ohler, Jose M Mossi, and Amparo Navea. Cnns for automatic glaucoma assessment using fundus images: an extensive validation. *Biomedical engineering online*, 18:1–19, 2019.
- [61] Ming Ding, Zhuoyi Yang, Wenyi Hong, Wendi Zheng, Chang Zhou, Da Yin, Junyang Lin, Xu Zou, Zhou Shao, Hongxia Yang, et al. Cogview: Mastering text-to-image generation via transformers. *Advances in Neural Information Processing Systems*, 34:19822–19835, 2021.
- [62] Xiaoyi Dong, Pan Zhang, Yuhang Zang, Yuhang Cao, Bin Wang, Linke Ouyang, Xilin Wei, Songyang Zhang, Haodong Duan, Maosong Cao, Wenwei Zhang, Yining Li, Hang Yan, Yang Gao, Xinyue Zhang, Wei Li, Jingwen Li, Kai Chen, Conghui He, Xingcheng Zhang, Yu Qiao, Dahua Lin, and Jiaqi Wang. Internlm-xcomposer2: Mastering free-form text-image composition and comprehension in vision-language large model. *arXiv preprint arXiv:2401.16420*, 2024.

- [63] Xiaoyi Dong, Pan Zhang, Yuhang Zang, Yuhang Cao, Bin Wang, Linke Ouyang, Songyang Zhang, Haodong Duan, Wenwei Zhang, Yining Li, Hang Yan, Yang Gao, Zhe Chen, Xinyue Zhang, Wei Li, Jingwen Li, Wenhai Wang, Kai Chen, Conghui He, Xingcheng Zhang, Jifeng Dai, Yu Qiao, Dahua Lin, and Jiaqi Wang. Internlm-xcomposer2-4khd: A pioneering large vision-language model handling resolutions from 336 pixels to 4k hd. *arXiv preprint arXiv:2404.06512*, 2024.
- [64] Haodong Duan, Junming Yang, Yuxuan Qiao, Xinyu Fang, Lin Chen, Yuan Liu, Xiaoyi Dong, Yuhang Zang, Pan Zhang, Jiaqi Wang, Dahua Lin, and Kai Chen. Vlmevalkit: An open-source toolkit for evaluating large multi-modality models, 2024.
- [65] Emma Dugas, Jared, Jorge, and Will Cukierski. Diabetic retinopathy detection, 2015.
- [66] DungNB, Ha Q. Nguyen, Julia Elliott, KeepLearning, NguyenThanhNhan, and Phil Culliton. Vinbigdata chest x-ray abnormalities detection, 2020.
- [67] Rolando Estrada, Carlo Tomasi, Scott C Schmidler, and Sina Farsiu. Tree topology estimation. *IEEE transactions on pattern analysis and machine intelligence*, 37(8):1688–1701, 2014.
- [68] Huihui Fang, Fei Li, Huazhu Fu, Xu Sun, Xingxing Cao, Fengbin Lin, Jaemin Son, Sunho Kim, Gwenole Quellec, Sarah Matta, et al. Adam challenge: Detecting age-related macular degeneration from fundus images. *IEEE transactions on medical imaging*, 41(10):2828–2847, 2022.
- [69] Huihui Fang, Fei Li, Huazhu Fu, Junde Wu, Xiulan Zhang, and Yanwu Xu. Dataset and evaluation algorithm design for goals challenge. In *International Workshop on Ophthalmic Medical Image Analysis*, pages 135–142. Springer, 2022.
- [70] A Fedorov, M Schwier, D Clunie, C Herz, S Pieper, R Kikinis, C Tempany, and F Fennessy. Data from qin-prostate-repeatability. *The Cancer Imaging Archive*, 2018.
- [71] Adam E Flanders, Luciano M Prevedello, George Shih, Safwan S Halabi, Jayashree Kalpathy-Cramer, Robyn Ball, John T Mongan, Anouk Stein, Felipe C Kitamura, Matthew P Lungren, et al. Construction of a machine learning dataset through collaboration: the rsna 2019 brain ct hemorrhage challenge. *Radiology: Artificial Intelligence*, 2(3):e190211, 2020.
- [72] Chaoyou Fu, Peixian Chen, Yunhang Shen, Yulei Qin, Mengdan Zhang, Xu Lin, Jinrui Yang, Xiawu Zheng, Ke Li, Xing Sun, Yunsheng Wu, and Rongrong Ji. Mme: A comprehensive evaluation benchmark for multimodal large language models, 2024.
- [73] Huazhu Fu, Jun Cheng, Yanwu Xu, Damon Wing Kee Wong, Jiang Liu, and Xiaochun Cao. Joint optic disc and cup segmentation based on multi-label deep network and polar transformation. *IEEE transactions on medical imaging*, 37(7):1597–1605, 2018.
- [74] Huazhu Fu, Fei Li, Xu Sun, Xingxing Cao, Jingan Liao, Jose Ignacio Orlando, Xing Tao, Yuexiang Li, Shihao Zhang, Mingkui Tan, et al. Age challenge: angle closure glaucoma evaluation in anterior segment optical coherence tomography. *Medical Image Analysis*, 66:101798, 2020.
- [75] Francisco Fumero, Silvia Alayón, José L Sanchez, Jose Sigut, and M Gonzalez-Hernandez. Rim-one: An open retinal image database for optic nerve evaluation. In 2011 24th international symposium on computer-based medical systems (CBMS), pages 1–6. IEEE, 2011.
- [76] Radovan Fusek. Pupil localization using geodesic distance. In *Advances in Visual Computing:* 13th International Symposium, ISVC 2018, Las Vegas, NV, USA, November 19–21, 2018, Proceedings 13, pages 433–444. Springer, 2018.
- [77] Jevgenij Gamper, Navid Alemi Koohbanani, Ksenija Benet, Ali Khuram, and Nasir Rajpoot. Pannuke: an open pan-cancer histology dataset for nuclei instance segmentation and classification. In *European Congress on Digital Pathology*, pages 11–19. Springer, 2019.
- [78] Jevgenij Gamper, Navid Alemi Koohbanani, Simon Graham, Mostafa Jahanifar, Syed Ali Khurram, Ayesha Azam, Katherine Hewitt, and Nasir Rajpoot. Pannuke dataset extension, insights and baselines. *arXiv* preprint arXiv:2003.10778, 2020.

- [79] Elisa Drelie Gelasca, Jiyun Byun, Boguslaw Obara, and BS Manjunath. Evaluation and benchmark for biological image segmentation. In 2008 15th IEEE international conference on image processing, pages 1816–1819. IEEE, 2008.
- [80] Ioannis Giotis, Nynke Molders, Sander Land, Michael Biehl, Marcel F Jonkman, and Nicolai Petkov. Med-node: A computer-assisted melanoma diagnosis system using non-dermoscopic images. *Expert systems with applications*, 42(19):6578–6585, 2015.
- [81] Y Glick. Viewing playlist: Covid-19 pneumonia. Radiopaedia. org, 2020.
- [82] HL Goldgof Dmitry, Hawkins Samuel, Schabath Matthew, Stringfield Olya, Garcia Alberto, Balagurunathan Yoganand, Kim Jongphil, Eschrich Steven, Berglund Anders, Gatenby Robert, et al. Long and short survival in adenocarcinoma lung cts. *The Cancer Imaging Archive*, 2017.
- [83] Germán González, Daniel Jimenez-Carretero, Sara Rodríguez-López, Carlos Cano-Espinosa, Miguel Cazorla, Tanya Agarwal, Vinit Agarwal, Nima Tajbakhsh, Michael B Gotway, Jianming Liang, et al. Computer aided detection for pulmonary embolism challenge (cad-pe). *arXiv* preprint arXiv:2003.13440, 2020.
- [84] Simon Graham, Hao Chen, Jevgenij Gamper, Qi Dou, Pheng-Ann Heng, David Snead, Yee Wah Tsang, and Nasir Rajpoot. Mild-net: Minimal information loss dilated network for gland instance segmentation in colon histology images. *Medical image analysis*, 52:199–211, 2019.
- [85] Matthew Groh, Caleb Harris, Luis Soenksen, Felix Lau, Rachel Han, Aerin Kim, Arash Koochek, and Omar Badri. Evaluating deep neural networks trained on clinical images in dermatology with the fitzpatrick 17k dataset. In *Proceedings of the IEEE/CVF Conference on Computer Vision and Pattern Recognition*, pages 1820–1828, 2021.
- [86] Daniel Belavy Guoyan Zheng, Shuo Li. Ivdm3seg miccai 2018 challenge intervertebral disc localization and segmentation from 3d multi-modality mr (m3) images (2018). 2019.
- [87] Anubha Gupta and Ritu Gupta. Isbi 2019 c-nmc challenge: Classification in cancer cell imaging. *Select Proceedings*, 2019.
- [88] David Gutman, Noel CF Codella, Emre Celebi, Brian Helba, Michael Marchetti, Nabin Mishra, and Allan Halpern. Skin lesion analysis toward melanoma detection: A challenge at the international symposium on biomedical imaging (isbi) 2016, hosted by the international skin imaging collaboration (isic). *arXiv* preprint arXiv:1605.01397, 2016.
- [89] Safwan S Halabi, Luciano M Prevedello, Jayashree Kalpathy-Cramer, Artem B Mamonov, Alexander Bilbily, Mark Cicero, Ian Pan, Lucas Araújo Pereira, Rafael Teixeira Sousa, Nitamar Abdala, et al. The rsna pediatric bone age machine learning challenge. *Radiology*, 290(2):498–503, 2019.
- [90] Mohamed Hany. Chest ct-scan images dataset.
- [91] happyharrycn, Maggie, Phil Culliton, Poonam Yadav, and Sangjune Laurence Lee. Uwmadison gi tract image segmentation, 2022.
- [92] Khaled Harrar. Texture characterization of bone radiograph images. application to osteoporosis diagnosis. 2014.
- [93] Ali Hatamizadeh, Hamid Hosseini, Niraj Patel, Jinseo Choi, Cameron C Pole, Cory M Hoeferlin, Steven D Schwartz, and Demetri Terzopoulos. Ravir: A dataset and methodology for the semantic segmentation and quantitative analysis of retinal arteries and veins in infrared reflectance imaging. *IEEE Journal of Biomedical and Health Informatics*, 26(7):3272–3283, 2022.
- [94] Georges Hattab, Marvin Arnold, Leon Strenger, Max Allan, Darja Arsentjeva, Oliver Gold, Tobias Simpfend"orfer, Lena Maier-Hein, and Stefanie Speidel. Kidney edge detection in laparoscopic image data for computer-assisted surgery: Kidney edge detection. *International journal of computer assisted radiology and surgery*, 15:379–387, 2020.

- [95] Sunan He, Yuxiang Nie, Zhixuan Chen, Zhiyuan Cai, Hongmei Wang, Shu Yang, and Hao Chen. Meddr: Diagnosis-guided bootstrapping for large-scale medical vision-language learning. *arXiv preprint arXiv:2404.15127*, 2024.
- [96] Xuehai He, Yichen Zhang, Luntian Mou, Eric Xing, and Pengtao Xie. Pathvqa: 30000+ questions for medical visual question answering. *arXiv* preprint arXiv:2003.10286, 2020.
- [97] Yuting He, Guanyu Yang, Jian Yang, Yang Chen, Youyong Kong, Jiasong Wu, Lijun Tang, Xiaomei Zhu, Jean-Louis Dillenseger, Pengfei Shao, et al. Dense biased networks with deep priori anatomy and hard region adaptation: Semi-supervised learning for fine renal artery segmentation. *Medical image analysis*, 63:101722, 2020.
- [98] Tobias Heimann, Bram Van Ginneken, Martin A Styner, Yulia Arzhaeva, Volker Aurich, Christian Bauer, Andreas Beck, Christoph Becker, Reinhard Beichel, Gy"orgy Bekes, et al. Comparison and evaluation of methods for liver segmentation from ct datasets. *IEEE transactions on medical imaging*, 28(8):1251–1265, 2009.
- [99] Nicholas Heller, Niranjan Sathianathen, Arveen Kalapara, Edward Walczak, Keenan Moore, Heather Kaluzniak, Joel Rosenberg, Paul Blake, Zachary Rengel, Makinna Oestreich, et al. The kits19 challenge data: 300 kidney tumor cases with clinical context, ct semantic segmentations, and surgical outcomes. *arXiv preprint arXiv:1904.00445*, 2019.
- [100] Carlos Hernandez-Matas, Xenophon Zabulis, Areti Triantafyllou, Panagiota Anyfanti, Stella Douma, and Antonis A Argyros. Fire: fundus image registration dataset. *Modeling and Artificial Intelligence in Ophthalmology*, 1(4):16–28, 2017.
- [101] Laurens Hogeweg, Clara I Sánchez, Pim A de Jong, Pragnya Maduskar, and Bram van Ginneken. Clavicle segmentation in chest radiographs. *Medical image analysis*, 16(8):1490– 1502, 2012.
- [102] Murtadha Hssayeni, M Croock, A Salman, H Al-khafaji, Z Yahya, and B Ghoraani. Computed tomography images for intracranial hemorrhage detection and segmentation. *Intracranial* hemorrhage segmentation using a deep convolutional model. Data, 5(1):14, 2020.
- [103] Jinyi Hu, Yuan Yao, Chongyi Wang, Shan Wang, Yinxu Pan, Qianyu Chen, Tianyu Yu, Hanghao Wu, Yue Zhao, Haoye Zhang, Xu Han, Yankai Lin, Jiao Xue, Dahai Li, Zhiyuan Liu, and Maosong Sun. Large multilingual models pivot zero-shot multimodal learning across languages, 2024.
- [104] Qiao Hu, Michael D Abràmoff, and Mona K Garvin. Automated separation of binary overlapping trees in low-contrast color retinal images. In *Medical Image Computing and Computer-Assisted Intervention–MICCAI 2013: 16th International Conference, Nagoya, Japan, September 22-26, 2013, Proceedings, Part II 16*, pages 436–443. Springer, 2013.
- [105] Xinyue Hu, Lin Gu, Qiyuan An, Mengliang Zhang, Liangchen Liu, Kazuma Kobayashi, Tatsuya Harada, Ronald M Summers, and Yingying Zhu. Expert knowledge-aware image difference graph representation learning for difference-aware medical visual question answering. In Proceedings of the 29th ACM SIGKDD Conference on Knowledge Discovery and Data Mining, pages 4156–4165, 2023.
- [106] Yutao Hu, Tianbin Li, Quanfeng Lu, Wenqi Shao, Junjun He, Yu Qiao, and Ping Luo. Omnimedvqa: A new large-scale comprehensive evaluation benchmark for medical lvlm. In *Proceedings of the IEEE/CVF Conference on Computer Vision and Pattern Recognition*, pages 22170–22183, 2024.
- [107] F Huazhu, L Fei, and IO José. Palm: pathologic myopia challenge. comput. vis. med. *Imaging*, 12, 2019.
- [108] Towhidul Islam, Mohammad Arafat Hussain, Forhad Uddin Hasan Chowdhury, and BM Riazul Islam. A web-scraped skin image database of monkeypox, chickenpox, smallpox, cowpox, and measles. *biorxiv*, pages 2022–08, 2022.

- [109] Stefan Jaeger, Sema Candemir, Sameer Antani, Yì-Xiáng J Wáng, Pu-Xuan Lu, and George Thoma. Two public chest x-ray datasets for computer-aided screening of pulmonary diseases. *Quantitative imaging in medicine and surgery*, 4(6):475, 2014.
- [110] Jan Jantzen, Jonas Norup, Georgios Dounias, and Beth Bjerregaard. Pap-smear benchmark data for pattern classification. *Nature inspired smart information systems* (*NiSIS 2005*), pages 1–9, 2005.
- [111] Guillaume Jaume, Pushpak Pati, Valentin Anklin, Antonio Foncubierta, and Maria Gabrani. Histocartography: A toolkit for graph analytics in digital pathology. In *MICCAI Workshop on Computational Pathology*, pages 117–128, 2021.
- [112] Soroush Javadi and Seyed Abolghasem Mirroshandel. A novel deep learning method for automatic assessment of human sperm images. *Computers in biology and medicine*, 109:182– 194, 2019.
- [113] K Jayashree and N Sandy. Multi-site collection of lung ct data with nodule segmentations. *J. Digit. Imaging*, pages 1–9, 2015.
- [114] Debesh Jha, Pia H Smedsrud, Michael A Riegler, Pål Halvorsen, Thomas De Lange, Dag Johansen, and Håvard D Johansen. Kvasir-seg: A segmented polyp dataset. In *MultiMedia Modeling: 26th International Conference, MMM 2020, Daejeon, South Korea, January 5–8, 2020, Proceedings, Part II 26*, pages 451–462. Springer, 2020.
- [115] Debesh Jha, Nikhil Kumar Tomar, Sharib Ali, Michael A Riegler, Håvard D Johansen, Dag Johansen, Thomas de Lange, and Pål Halvorsen. Nanonet: Real-time polyp segmentation in video capsule endoscopy and colonoscopy. In 2021 IEEE 34th International Symposium on Computer-Based Medical Systems (CBMS), pages 37–43. IEEE, 2021.
- [116] Yuanfeng Ji, Haotian Bai, Chongjian Ge, Jie Yang, Ye Zhu, Ruimao Zhang, Zhen Li, Lingyan Zhanng, Wanling Ma, Xiang Wan, et al. Amos: A large-scale abdominal multi-organ benchmark for versatile medical image segmentation. *Advances in Neural Information Processing Systems*, 35:36722–36732, 2022.
- [117] Amy Jin, Serena Yeung, Jeffrey Jopling, Jonathan Krause, Dan Azagury, Arnold Milstein, and Li Fei-Fei. Tool detection and operative skill assessment in surgical videos using region-based convolutional neural networks. In 2018 IEEE winter conference on applications of computer vision (WACV), pages 691–699. IEEE, 2018.
- [118] Liang Jin, Jiancheng Yang, Kaiming Kuang, Bingbing Ni, Yiyi Gao, Yingli Sun, Pan Gao, Weiling Ma, Mingyu Tan, Hui Kang, Jiajun Chen, and Ming Li. Deep-learning-assisted detection and segmentation of rib fractures from ct scans: Development and validation of fracnet. *eBioMedicine*, 2020.
- [119] Yuan Jin, Antonio Pepe, Jianning Li, Christina Gsaxner, Fen-hua Zhao, Kelsey L Pomykala, Jens Kleesiek, Alejandro F Frangi, and Jan Egger. Ai-based aortic vessel tree segmentation for cardiovascular diseases treatment: status quo. *arXiv preprint arXiv:2108.02998*, 2021.
- [120] Alistair EW Johnson, Tom J Pollard, Nathaniel R Greenbaum, Matthew P Lungren, Chihying Deng, Yifan Peng, Zhiyong Lu, Roger G Mark, Seth J Berkowitz, and Steven Horng. Mimic-cxr-jpg, a large publicly available database of labeled chest radiographs. arXiv preprint arXiv:1901.07042, 2019.
- [121] JR2NGB. Cataract image dataset.
- [122] Ma Jun, Ge Cheng, Wang Yixin, An Xingle, Gao Jiantao, Yu Ziqi, Zhang Minqing, Liu Xin, Deng Xueyuan, Cao Shucheng, et al. Covid-19 ct lung and infection segmentation dataset. 2020.
- [123] Aasheesh Kanwar, Brandon Merz, Cheryl Claunch, Shushan Rana, Arthur Hung, and Reid F Thompson. Stress-testing pelvic autosegmentation algorithms using anatomical edge cases. *Physics and Imaging in Radiation Oncology*, 25:100413, 2023.

- [124] Rashed Karim, Lauren-Emma Blake, Jiro Inoue, Qian Tao, Shuman Jia, R James Housden, Pranav Bhagirath, Jean-Luc Duval, Marta Varela, Jonathan M Behar, et al. Algorithms for left atrial wall segmentation and thickness–evaluation on an open-source ct and mri image database. *Medical image analysis*, 50:36–53, 2018.
- [125] Sohier Dane Karthik, Maggie. Aptos 2019 blindness detection, 2019.
- [126] Jakob Nikolas Kather, Niels Halama, and Alexander Marx. 100,000 histological images of human colorectal cancer and healthy tissue. *Zenodo10*, 5281:6, 2018.
- [127] A Emre Kavur, N Sinem Gezer, Mustafa Barış, Sinem Aslan, Pierre-Henri Conze, Vladimir Groza, Duc Duy Pham, Soumick Chatterjee, Philipp Ernst, Savaş Øzkan, et al. Chaos challenge-combined (ct-mr) healthy abdominal organ segmentation. *Medical Image Analysis*, 69:101950, 2021.
- [128] A Emre Kavur, Naciye Sinem Gezer, Mustafa Barış, Yusuf Şahin, Savaş Øzkan, Bora Baydar, Ulaş Yuksel, Çağlar Kılıkçıer, Şahin Olut, Gøzde Bozdağı Akar, et al. Comparison of semi-automatic and deep learning-based automatic methods for liver segmentation in living liver transplant donors. *Diagnostic and Interventional Radiology*, 26(1):11, 2020.
- [129] Jeremy Kawahara, Sara Daneshvar, Giuseppe Argenziano, and Ghassan Hamarneh. Seven-point checklist and skin lesion classification using multitask multimodal neural nets. *IEEE journal of biomedical and health informatics*, 23(2):538–546, 2018.
- [130] Andrew Kemp, Anna Zawacki, Chris Carr, George Shih, John Mongan, Julia Elliott, Kaiwen, ParasLakhani, and Phil Culliton. Siim-fisabio-rsna covid-19 detection, 2021.
- [131] Daniel Kermany, Kang Zhang, Michael Goldbaum, et al. Labeled optical coherence tomography (oct) and chest x-ray images for classification. *Mendeley data*, 2(2):651, 2018.
- [132] Alexander Kirillov, Eric Mintun, Nikhila Ravi, Hanzi Mao, Chloe Rolland, Laura Gustafson, Tete Xiao, Spencer Whitehead, Alexander C Berg, Wan-Yen Lo, et al. Segment anything. In *Proceedings of the IEEE/CVF International Conference on Computer Vision*, pages 4015–4026, 2023.
- [133] Kendall J Kiser, Sara Ahmed, Sonja Stieb, Abdallah SR Mohamed, Hesham Elhalawani, Peter YS Park, Nathan S Doyle, Brandon J Wang, Arko Barman, Zhao Li, et al. Plethora: Pleural effusion and thoracic cavity segmentations in diseased lungs for benchmarking chest ct processing pipelines. *Medical physics*, 47(11):5941–5952, 2020.
- [134] Alain Lalande, Zhihao Chen, Thibaut Pommier, Thomas Decourselle, Abdul Qayyum, Michel Salomon, Dominique Ginhac, Youssef Skandarani, Arnaud Boucher, Khawla Brahim, et al. Deep learning methods for automatic evaluation of delayed enhancement-mri. the results of the emidec challenge. *Medical Image Analysis*, 79:102428, 2022.
- [135] Bennett Landman, Zhoubing Xu, J Igelsias, Martin Styner, T Langerak, and Arno Klein. Miccai multi-atlas labeling beyond the cranial vault—workshop and challenge. In *Proc. MICCAI Multi-Atlas Labeling Beyond Cranial Vault—Workshop Challenge*, volume 5, page 12, 2015.
- [136] Jason J Lau, Soumya Gayen, Asma Ben Abacha, and Dina Demner-Fushman. A dataset of clinically generated visual questions and answers about radiology images. *Scientific data*, 5(1):1–10, 2018.
- [137] Hugo Laurençon, Lucile Saulnier, Léo Tronchon, Stas Bekman, Amanpreet Singh, Anton Lozhkov, Thomas Wang, Siddharth Karamcheti, Alexander M. Rush, Douwe Kiela, Matthieu Cord, and Victor Sanh. Obelics: An open web-scale filtered dataset of interleaved image-text documents, 2023.
- [138] Chunyuan Li, Cliff Wong, Sheng Zhang, Naoto Usuyama, Haotian Liu, Jianwei Yang, Tristan Naumann, Hoifung Poon, and Jianfeng Gao. Llava-med: Training a large language-and-vision assistant for biomedicine in one day. Advances in Neural Information Processing Systems, 36, 2024.

- [139] Fei Li, Diping Song, Han Chen, Jian Xiong, Xingyi Li, Hua Zhong, Guangxian Tang, Sujie Fan, Dennis SC Lam, Weihua Pan, et al. Development and clinical deployment of a smartphone-based visual field deep learning system for glaucoma detection. NPJ digital medicine, 3(1):123, 2020.
- [140] Lei Li, Veronika A Zimmer, Julia A Schnabel, and Xiahai Zhuang. Atrialgeneral: domain generalization for left atrial segmentation of multi-center lge mris. In *Medical Image Computing and Computer Assisted Intervention–MICCAI 2021: 24th International Conference, Strasbourg, France, September 27–October 1, 2021, Proceedings, Part VI 24*, pages 557–566. Springer, 2021.
- [141] Yanwei Li, Yuechen Zhang, Chengyao Wang, Zhisheng Zhong, Yixin Chen, Ruihang Chu, Shaoteng Liu, and Jiaya Jia. Mini-gemini: Mining the potential of multi-modality vision language models. *arXiv preprint arXiv:2403.18814*, 2024.
- [142] Zhang Li, Biao Yang, Qiang Liu, Zhiyin Ma, Shuo Zhang, Jingxu Yang, Yabo Sun, Yuliang Liu, and Xiang Bai. Monkey: Image resolution and text label are important things for large multi-modal models, 2024.
- [143] Jie Lian, Jingyu Liu, Shu Zhang, Kai Gao, Xiaoqing Liu, Dingwen Zhang, and Yizhou Yu. A structure-aware relation network for thoracic diseases detection and segmentation. *IEEE Transactions on Medical Imaging*, 40(8):2042–2052, 2021.
- [144] Geert Litjens, Robert Toth, Wendy Van De Ven, Caroline Hoeks, Sjoerd Kerkstra, Bram Van Ginneken, Graham Vincent, Gwenael Guillard, Neil Birbeck, Jindang Zhang, et al. Evaluation of prostate segmentation algorithms for mri: the promise12 challenge. *Medical image analysis*, 18(2):359–373, 2014.
- [145] Bo Liu, Li-Ming Zhan, Li Xu, Lin Ma, Yan Yang, and Xiao-Ming Wu. Slake: A semantically-labeled knowledge-enhanced dataset for medical visual question answering. In 2021 IEEE 18th International Symposium on Biomedical Imaging (ISBI), pages 1650–1654. IEEE, 2021.
- [146] Chi Liu, Xiaotong Han, Zhixi Li, Jason Ha, Guankai Peng, Wei Meng, and Mingguang He. A self-adaptive deep learning method for automated eye laterality detection based on color fundus photography. *Plos one*, 14(9):e0222025, 2019.
- [147] Haotian Liu, Chunyuan Li, Yuheng Li, Bo Li, Yuanhan Zhang, Sheng Shen, and Yong Jae Lee. Llava-next: Improved reasoning, ocr, and world knowledge, January 2024.
- [148] Haotian Liu, Chunyuan Li, Qingyang Wu, and Yong Jae Lee. Visual instruction tuning, 2023.
- [149] Junling Liu, Ziming Wang, Qichen Ye, Dading Chong, Peilin Zhou, and Yining Hua. Qilinmed-vl: Towards chinese large vision-language model for general healthcare. *arXiv preprint arXiv:2310.17956*, 2023.
- [150] Pengbo Liu, Hu Han, Yuanqi Du, Heqin Zhu, Yinhao Li, Feng Gu, Honghu Xiao, Jun Li, Chunpeng Zhao, Li Xiao, et al. Deep learning to segment pelvic bones: large-scale ct datasets and baseline models. *International Journal of Computer Assisted Radiology and Surgery*, 16:749–756, 2021.
- [151] Quande Liu, Qi Dou, and Pheng-Ann Heng. Shape-aware meta-learning for generalizing prostate mri segmentation to unseen domains. In *Medical Image Computing and Computer Assisted Intervention–MICCAI 2020: 23rd International Conference, Lima, Peru, October 4–8, 2020, Proceedings, Part II 23*, pages 475–485. Springer, 2020.
- [152] Ruhan Liu, Xiangning Wang, Qiang Wu, Ling Dai, Xi Fang, Tao Yan, Jaemin Son, Shiqi Tang, Jiang Li, Zijian Gao, Adrian Galdran, J.M. Poorneshwaran, Hao Liu, Jie Wang, Yerui Chen, Prasanna Porwal, Gavin Siew Wei Tan, Xiaokang Yang, Chao Dai, Haitao Song, Mingang Chen, Huating Li, Weiping Jia, Dinggang Shen, Bin Sheng, and Ping Zhang. Deepdrid: Diabetic retinopathy—grading and image quality estimation challenge. *Patterns*, page 100512, 2022.

- [153] Maximilian T L"offler, Anjany Sekuboyina, Alina Jacob, Anna-Lena Grau, Andreas Scharr, Malek El Husseini, Mareike Kallweit, Claus Zimmer, Thomas Baum, and Jan S Kirschke. A vertebral segmentation dataset with fracture grading. *Radiology: Artificial Intelligence*, 2(4):e190138, 2020.
- [154] DataCanvas Ltd. mmalaya. https://github.com/DataCanvasIO/MMAlaya, 2024.
- [155] Haoyu Lu, Wen Liu, Bo Zhang, Bingxuan Wang, Kai Dong, Bo Liu, Jingxiang Sun, Tongzheng Ren, Zhuoshu Li, Yaofeng Sun, et al. Deepseek-vl: towards real-world vision-language understanding. *arXiv preprint arXiv:2403.05525*, 2024.
- [156] Zhi Lu, Gustavo Carneiro, and Andrew P Bradley. An improved joint optimization of multiple level set functions for the segmentation of overlapping cervical cells. *IEEE transactions on image processing*, 24(4):1261–1272, 2015.
- [157] Zhi Lu, Gustavo Carneiro, Andrew P Bradley, Daniela Ushizima, Masoud S Nosrati, Andrea GC Bianchi, Claudia M Carneiro, and Ghassan Hamarneh. Evaluation of three algorithms for the segmentation of overlapping cervical cells. *IEEE journal of biomedical and health informatics*, 21(2):441–450, 2016.
- [158] Gongning Luo, Kuanquan Wang, Jun Liu, Shuo Li, Xinjie Liang, Xiangyu Li, Shaowei Gan, Wei Wang, Suyu Dong, Wenyi Wang, et al. Efficient automatic segmentation for multi-level pulmonary arteries: The parse challenge. *arXiv preprint arXiv:2304.03708*, 2023.
- [159] Xiangde Luo, Wenjun Liao, Jianghong Xiao, Jieneng Chen, Tao Song, Xiaofan Zhang, Kang Li, Dimitris N Metaxas, Guotai Wang, and Shaoting Zhang. Word: A large scale dataset, benchmark and clinical applicable study for abdominal organ segmentation from ct image. arXiv preprint arXiv:2111.02403, 2021.
- [160] Xinzhe Luo and Xiahai Zhuang. X-metric: An n-dimensional information-theoretic framework for groupwise registration and deep combined computing. *IEEE Transactions on Pattern Analysis and Machine Intelligence*, 2022.
- [161] Yan Luo, Min Shi, Yu Tian, Tobias Elze, and Mengyu Wang. Harvard glaucoma detection and progression: A multimodal multitask dataset and generalization-reinforced semi-supervised learning, 2023.
- [162] Jun Ma, Yao Zhang, Song Gu, Xingle An, Zhihe Wang, Cheng Ge, Congcong Wang, Fan Zhang, Yu Wang, Yinan Xu, et al. Fast and low-gpu-memory abdomen ct organ segmentation: the flare challenge. *Medical Image Analysis*, 82:102616, 2022.
- [163] Jun Ma, Yao Zhang, Song Gu, Cheng Ge, Shihao Ma, Adamo Young, Cheng Zhu, Kangkang Meng, Xin Yang, Ziyan Huang, et al. Unleashing the strengths of unlabeled data in pan-cancer abdominal organ quantification: the flare22 challenge. arXiv preprint arXiv:2308.05862, 2023.
- [164] Jun Ma, Yao Zhang, Song Gu, Cheng Zhu, Cheng Ge, Yichi Zhang, Xingle An, Congcong Wang, Qiyuan Wang, Xin Liu, et al. Abdomenct-1k: Is abdominal organ segmentation a solved problem? *IEEE Transactions on Pattern Analysis and Machine Intelligence*, 44(10):6695–6714, 2021.
- [165] Yuhui Ma, Huaying Hao, Jianyang Xie, Huazhu Fu, Jiong Zhang, Jianlong Yang, Zhen Wang, Jiang Liu, Yalin Zheng, and Yitian Zhao. Rose: a retinal oct-angiography vessel segmentation dataset and new model. *IEEE transactions on medical imaging*, 40(3):928–939, 2020.
- [166] K Scott Mader. Finding and measuring lungs in ct data.
- [167] Tahereh Mahmudi, Rahele Kafieh, Hossein Rabbani, Mohammadreza Akhlagi, et al. Comparison of macular octs in right and left eyes of normal people. In *Medical Imaging 2014: Biomedical Applications in Molecular, Structural, and Functional Imaging*, volume 9038, pages 472–477. SPIE, 2014.
- [168] Lena Maier-Hein, Annika Reinke, Michal Kozubek, Anne L Martel, Tal Arbel, Matthias Eisenmann, Allan Hanbury, Pierre Jannin, Henning M"uller, Sinan Onogur, et al. Bias: Transparent reporting of biomedical image analysis challenges. *Medical image analysis*, 66:101796, 2020.

- [169] Salman Maqbool. m2caiseg, 2020.
- [170] Carlos Martín-Isla, Víctor M Campello, Cristian Izquierdo, Kaisar Kushibar, Carla Sendra-Balcells, Polyxeni Gkontra, Alireza Sojoudi, Mitchell J Fulton, Tewodros Weldebirhan Arega, Kumaradevan Punithakumar, et al. Deep learning segmentation of the right ventricle in cardiac mri: The m&ms challenge. *IEEE Journal of Biomedical and Health Informatics*, 27(7):3302–3313, 2023.
- [171] Mojtaba Masoudi, Hamid-Reza Pourreza, Mahdi Saadatmand-Tarzjan, Noushin Eftekhari, Fateme Shafiee Zargar, and Masoud Pezeshki Rad. A new dataset of computed-tomography angiography images for computer-aided detection of pulmonary embolism. *Scientific data*, 5(1):1–9, 2018.
- [172] C Matek, S Krappe, C M"unzenmayer, T Haferlach, and C Marr. An expert-annotated dataset of bone marrow cytology in hematologic malignancies. *The Cancer Imaging Archive*, 2021.
- [173] McNitt-Gray, Kim M., Zhao H., Schwartz B., Clunie L. H., Cohen D., PETRICK K., Fenimore N., Lu C., Z. Q. J., and A Buckler. Qiba volct group 1b round 2 no change size measurements (qiba-volct-1b) [data set]. *The Cancer Imaging Archive*, 2020.
- [174] Xueyan Mei, Zelong Liu, Philip M Robson, Brett Marinelli, Mingqian Huang, Amish Doshi, Adam Jacobi, Chendi Cao, Katherine E Link, Thomas Yang, et al. Radimagenet: an open radiologic deep learning research dataset for effective transfer learning. *Radiology: Artificial Intelligence*, 4(5):e210315, 2022.
- [175] Teresa Mendonça, Pedro M Ferreira, Jorge S Marques, André RS Marcal, and Jorge Rozeira. Ph 2-a dermoscopic image database for research and benchmarking. In 2013 35th annual international conference of the IEEE engineering in medicine and biology society (EMBC), pages 5437–5440. IEEE, 2013.
- [176] Masashi Misawa, Shin-ei Kudo, Yuichi Mori, Kinichi Hotta, Kazuo Ohtsuka, Takahisa Matsuda, Shoichi Saito, Toyoki Kudo, Toshiyuki Baba, Fumio Ishida, et al. Development of a computer-aided detection system for colonoscopy and a publicly accessible large colonoscopy video database (with video). *Gastrointestinal endoscopy*, 93(4):960–967, 2021.
- [177] AW Moawad, AA Ahmed, et al. Voxel-level segmentation of pathologically-proven adrenocortical carcinoma with ki-67 expression (adrenal-acc-ki67-seg)[data set]. *The Cancer Imaging Archive*, 2023.
- [178] AW Moawad, D Fuentes, A Morshid, AM Khalaf, MM Elmohr, A Abusaif, JD Hazle, AO Kaseb, M Hassan, A Mahvash, et al. Multimodality annotated hcc cases with and without advanced imaging segmentation. *The Cancer Imaging Archive (TCIA)*, 2021.
- [179] Anna Montoya, Hasnin, kaggle446, shirzad, Will Cukierski, and yffud. Ultrasound nerve segmentation, 2016.
- [180] Paul Mooney. Blood cell images.
- [181] Michael Moor, Qian Huang, Shirley Wu, Michihiro Yasunaga, Yash Dalmia, Jure Leskovec, Cyril Zakka, Eduardo Pontes Reis, and Pranav Rajpurkar. Med-flamingo: a multimodal medical few-shot learner. In *Machine Learning for Health (ML4H)*, pages 353–367. PMLR, 2023.
- [182] S. Mourya, S. Kant, P. Kumar, A. Gupta, and R Gupta. C_nmc_2019 dataset: All challenge dataset of isbi 2019. *The Cancer Imaging Archive*, 2019.
- [183] Yang Nan, Javier Del Ser, Zeyu Tang, Peng Tang, Xiaodan Xing, Yingying Fang, Francisco Herrera, Witold Pedrycz, Simon Walsh, and Guang Yang. Fuzzy attention neural network to tackle discontinuity in airway segmentation. *IEEE Transactions on Neural Networks and Learning Systems*, 2023.
- [184] Loris Nanni, Michelangelo Paci, Florentino Luciano Caetano dos Santos, Heli Skottman, Kati Juuti-Uusitalo, and Jari Hyttinen. Texture descriptors ensembles enable image-based classification of maturation of human stem cell-derived retinal pigmented epithelium. *PLoS One*, 11(2):e0149399, 2016.

- [185] Aman Neo. Diabetic retinopathy arranged, retina images with class labels for classification.
- [186] Uyen TV Nguyen, Alauddin Bhuiyan, Laurence AF Park, Ryo Kawasaki, Tien Y Wong, Jie Jin Wang, Paul Mitchell, and Kotagiri Ramamohanarao. An automated method for retinal arteriovenous nicking quantification from color fundus images. *IEEE Transactions on Biomedical Engineering*, 60(11):3194–3203, 2013.
- [187] National Institutes of Health et al. Nih clinical center provides one of the largest publicly available chest x-ray datasets to scientific community, 2017.
- [188] José Ignacio Orlando, Huazhu Fu, João Barbosa Breda, Karel Van Keer, Deepti R Bathula, Andrés Diaz-Pinto, Ruogu Fang, Pheng-Ann Heng, Jeyoung Kim, JoonHo Lee, et al. Refuge challenge: A unified framework for evaluating automated methods for glaucoma assessment from fundus photographs. *Medical image analysis*, 59:101570, 2020.
- [189] Nikita V Orlov, Wayne W Chen, David Mark Eckley, Tomasz J Macura, Lior Shamir, Elaine S Jaffe, and Ilya G Goldberg. Automatic classification of lymphoma images with transform-based global features. *IEEE Transactions on Information Technology in Biomedicine*, 14(4):1003–1013, 2010.
- [190] Danielle F Pace, Adrian V Dalca, Tal Geva, Andrew J Powell, Mehdi H Moghari, and Polina Golland. Interactive whole-heart segmentation in congenital heart disease. In *Medical Image Computing and Computer-Assisted Intervention—MICCAI 2015: 18th International Conference, Munich, Germany, October 5-9, 2015, Proceedings, Part III 18*, pages 80–88. Springer, 2015.
- [191] Andre GC Pacheco, Gustavo R Lima, Amanda S Salomao, Breno Krohling, Igor P Biral, Gabriel G de Angelo, Fábio CR Alves Jr, José GM Esgario, Alana C Simora, Pedro BC Castro, et al. Pad-ufes-20: A skin lesion dataset composed of patient data and clinical images collected from smartphones. *Data in brief*, 32:106221, 2020.
- [192] O Paiva. Helping radiologists to help people in more than 100 countries. *Coronavirus Cases, CORONACASES, ORG*, 2020.
- [193] Pushpak Pati, Guillaume Jaume, Antonio Foncubierta, Florinda Feroce, Anna Maria Anniciello, Giosuè Scognamiglio, Nadia Brancati, Maryse Fiche, Estelle Dubruc, Daniel Riccio, Maurizio Di Bonito, Giuseppe De Pietro, Gerardo Botti, Jean-Philippe Thiran, Maria Frucci, Orcun Goksel, and Maria Gabrani. Hierarchical graph representations for digital pathology. In Medical Image Analysis (MedIA), volume 75, page 102264, 2021.
- [194] S Pati, R Verma, H Akbari, et al. Multi-institutional paired expert segmentations and radiomic features of the ivy gap dataset. *The Cancer Imaging Archive*, 10, 2020.
- [195] Lina Pedraza, Carlos Vargas, Fabián Narváez, Oscar Durán, Emma Muñoz, and Eduardo Romero. An open access thyroid ultrasound image database. In 10th International symposium on medical information processing and analysis, volume 9287, pages 188–193. SPIE, 2015.
- [196] João Pedrosa, Guilherme Aresta, Carlos Ferreira, Márcio Rodrigues, Patrícia Leitão, André Silva Carvalho, João Rebelo, Eduardo Negrão, Isabel Ramos, António Cunha, et al. Lndb: a lung nodule database on computed tomography. *arXiv preprint arXiv:1911.08434*, 2019.
- [197] Antonio Pepe, Jianning Li, Malte Rolf-Pissarczyk, Christina Gsaxner, Xiaojun Chen, Gerhard A Holzapfel, and Jan Egger. Detection, segmentation, simulation and visualization of aortic dissections: a review. *Medical image analysis*, 65:101773, 2020.
- [198] Hady Ahmady Phoulady and Peter R. Mouton. A new cervical cytology dataset for nucleus detection and image classification (cervix93) and methods for cervical nucleus detection, 2018.
- [199] Gašper Podobnik, Primož Strojan, Primož Peterlin, Bulat Ibragimov, and Tomaž Vrtovec. Han-seg: The head and neck organ-at-risk ct and mr segmentation dataset. *Medical physics*, 50(3):1917–1927, 2023.

- [200] Konstantin Pogorelov, Kristin Ranheim Randel, Carsten Griwodz, Sigrun Losada Eskeland, Thomas de Lange, Dag Johansen, Concetto Spampinato, Duc-Tien Dang-Nguyen, Mathias Lux, Peter Thelin Schmidt, et al. Kvasir: A multi-class image dataset for computer aided gastrointestinal disease detection. In *Proceedings of the 8th ACM on Multimedia Systems* Conference, pages 164–169, 2017.
- [201] Long Pollehn. Bacteria detection with darkfield microscopy dataset for spirochaeta segmentation with image and manually annotated masks, 2020.
- [202] Prasanna Porwal, Samiksha Pachade, Ravi Kamble, Manesh Kokare, Girish Deshmukh, Vivek Sahasrabuddhe, and Fabrice Meriaudeau. Indian diabetic retinopathy image dataset (idrid): a database for diabetic retinopathy screening research. *Data*, 3(3):25, 2018.
- [203] Mohit Prabhushankar, Kiran Kokilepersaud, Yash-yee Logan, Stephanie Trejo Corona, Ghassan AlRegib, and Charles Wykoff. Olives dataset: Ophthalmic labels for investigating visual eye semantics. *Advances in Neural Information Processing Systems*, 35:9201–9216, 2022.
- [204] Bo Qian, Hao Chen, Xiangning Wang, Zhouyu Guan, Tingyao Li, Yixiao Jin, Yilan Wu, Yang Wen, Haoxuan Che, Gitaek Kwon, et al. Drac 2022: A public benchmark for diabetic retinopathy analysis on ultra-wide optical coherence tomography angiography images. *Patterns*, 2024.
- [205] Chongyu Qu, Tiezheng Zhang, Hualin Qiao, Yucheng Tang, Alan L Yuille, Zongwei Zhou, et al. Abdomenatlas-8k: Annotating 8,000 ct volumes for multi-organ segmentation in three weeks. *Advances in Neural Information Processing Systems*, 36, 2024.
- [206] Félix Quinton, Romain Popoff, Benoît Presles, Sarah Leclerc, Fabrice Meriaudeau, Guillaume Nodari, Olivier Lopez, Julie Pellegrinelli, Olivier Chevallier, Dominique Ginhac, et al. A tumour and liver automatic segmentation (atlas) dataset on contrast-enhanced magnetic resonance imaging for hepatocellular carcinoma. *Data*, 8(5):79, 2023.
- [207] Hossein Rabbani, Michael J Allingham, Priyatham S Mettu, Scott W Cousins, and Sina Farsiu. Fully automatic segmentation of fluorescein leakage in subjects with diabetic macular edema. *Investigative ophthalmology & visual science*, 56(3):1482–1492, 2015.
- [208] Lukas Radl, Yuan Jin, Antonio Pepe, Jianning Li, Christina Gsaxner, Fen-hua Zhao, and Jan Egger. Avt: Multicenter aortic vessel tree cta dataset collection with ground truth segmentation masks. *Data in brief*, 40:107801, 2022.
- [209] Prananv Raikote. Covid-19 image dataset, 3 way classification covid-19, viral pneumonia, normal.
- [210] Patrik F Raudaschl, Paolo Zaffino, Gregory C Sharp, Maria Francesca Spadea, Antong Chen, Benoit M Dawant, Thomas Albrecht, Tobias Gass, Christoph Langguth, Marcel L"uthi, et al. Evaluation of segmentation methods on head and neck ct: auto-segmentation challenge 2015. Medical physics, 44(5):2020–2036, 2017.
- [211] Machel Reid, Nikolay Savinov, Denis Teplyashin, Dmitry Lepikhin, Timothy Lillicrap, Jean-baptiste Alayrac, Radu Soricut, Angeliki Lazaridou, Orhan Firat, Julian Schrittwieser, et al. Gemini 1.5: Unlocking multimodal understanding across millions of tokens of context. arXiv preprint arXiv:2403.05530, 2024.
- [212] Blaine Rister, Darvin Yi, Kaushik Shivakumar, Tomomi Nobashi, and Daniel L Rubin. Ct-org, a new dataset for multiple organ segmentation in computed tomography. *Scientific Data*, 7(1):381, 2020.
- [213] Veronica Rotemberg, Nicholas Kurtansky, Brigid Betz-Stablein, Liam Caffery, Emmanouil Chousakos, Noel Codella, Marc Combalia, Stephen Dusza, Pascale Guitera, David Gutman, et al. A patient-centric dataset of images and metadata for identifying melanomas using clinical context. *Scientific data*, 8(1):34, 2021.

- [214] Holger R Roth, Ziyue Xu, Carlos Tor-Díez, Ramon Sanchez Jacob, Jonathan Zember, Jose Molto, Wenqi Li, Sheng Xu, Baris Turkbey, Evrim Turkbey, et al. Rapid artificial intelligence solutions in a pandemic—the covid-19-20 lung ct lesion segmentation challenge. *Medical image analysis*, 82:102605, 2022.
- [215] Darshan D Ruikar, KC Santosh, Ravindra S Hegadi, Lakhan Rupnar, and Vivek A Choudhary. 5k+ ct images on fractured limbs: a dataset for medical imaging research. *Journal of Medical Systems*, 45(4):51, 2021.
- [216] Bakas S, Akbari H, Sotiras A, Bilello M, Rozycki M, Kirby J, Freymann J, Farahani K, and Davatzikos C. Segmentation labels for the pre-operative scans of the tcga-gbm collection [data set]. *The Cancer Imaging Archive*, 2017.
- [217] Anindo Saha, Joeran S Bosma, Jasper J Twilt, Bram van Ginneken, Anders Bjartell, Anwar R Padhani, David Bonekamp, Geert Villeirs, Georg Salomon, Gianluca Giannarini, Jayashree Kalpathy-Cramer, Jelle Barentsz, Klaus H Maier-Hein, Mirabela Rusu, Olivier Rouvière, Roderick van den Bergh, Valeria Panebianco, Veeru Kasivisvanathan, Nancy A Obuchowski, Derya Yakar, Mattijs Elschot, Jeroen Veltman, Jurgen J Fütterer, Maarten de Rooij, Henkjan Huisman, Anindo Saha, Joeran S. Bosma, Jasper J. Twilt, Bram van Ginneken, Constant R. Noordman, Ivan Slootweg, Christian Roest, Stefan J. Fransen, Mohammed R.S. Sunoqrot, Tone F. Bathen, Dennis Rouw, Jos Immerzeel, Jeroen Geerdink, Chris van Run, Miriam Groeneveld, James Meakin, Ahmet Karagöz, Alexandre Bône, Alexandre Routier, Arnaud Marcoux, Clément Abi-Nader, Cynthia Xinran Li, Dagan Feng, Deniz Alis, Ercan Karaarslan, Euijoon Ahn, François Nicolas, Geoffrey A. Sonn, Indrani Bhattacharya, Jinman Kim, Jun Shi, Hassan Jahanandish, Hong An, Hongyu Kan, Ilkay Oksuz, Liang Qiao, Marc-Michel Rohé, Mert Yergin, Mohamed Khadra, Mustafa E. Seker, Mustafa S. Kartal, Noëlie Debs, Richard E. Fan, Sara Saunders, Simon J.C. Soerensen, Stefania Moroianu, Sulaiman Vesal, Yuan Yuan, Afsoun Malakoti-Fard, Agnè Mačiūnien, Akira Kawashima, Ana M.M. de M.G. de Sousa Machadov, Ana Sofia L. Moreira, Andrea Ponsiglione, Annelies Rappaport, Arnaldo Stanzione, Arturas Ciuvasovas, Baris Turkbey, Bart de Keyzer, Bodil G. Pedersen, Bram Eijlers, Christine Chen, Ciabattoni Riccardo, Deniz Alis, Ewout F.W. Courrech Staal, Fredrik Jäderling, Fredrik Langkilde, Giacomo Aringhieri, Giorgio Brembilla, Hannah Son, Hans Vanderlelij, Henricus P.J. Raat, Ingrida Pikūnienė, Iva Macova, Ivo Schoots, Iztok Caglic, Jeries P. Zawaideh, Jonas Wallström, Leonardo K. Bittencourt, Misbah Khurram, Moon H. Choi, Naoki Takahashi, Nelly Tan, Paolo N. Franco, Patricia A. Gutierrez, Per Erik Thimansson, Pieter Hanus, Philippe Puech, Philipp R. Rau, Pieter de Visschere, Ramette Guillaume, Renato Cuocolo, Ricardo O. Falcão, Rogier S.A. van Stiphout, Rossano Girometti, Ruta Briediene, Rūta Grigienė, Samuel Gitau, Samuel Withey, Sangeet Ghai, Tobias Penzkofer, Tristan Barrett, Varaha S. Tammisetti, Vibeke B. Løgager, Vladimír Černý, Wulphert Venderink, Yan M. Law, Young J. Lee, Anders Bjartell, Anwar R. Padhani, David Bonekamp, Geert Villeirs, Georg Salomon, Gianluca Giannarini, Jayashree Kalpathy-Cramer, Jelle Barentsz, Klaus H. Maier-Hein, Mirabela Rusu, Nancy A. Obuchowski, Olivier Rouvière, Roderick van den Bergh, Valeria Panebianco, Veeru Kasivisvanathan, Derya Yakar, Mattijs Elschot, Jeroen Veltman, Jurgen J. Fütterer, Maarten de Rooij, and Henkjan Huisman. Artificial intelligence and radiologists in prostate cancer detection on mri (pi-cai): an international, paired, noninferiority, confirmatory study. The Lancet Oncology, 2024.
- [218] Fabio Scarpa, Enrico Grisan, and Alfredo Ruggeri. Automatic recognition of corneal nerve structures in images from confocal microscopy. *Investigative ophthalmology & visual science*, 49(11):4801–4807, 2008.
- [219] Fabio Scarpa, Xiaodong Zheng, Yuichi Ohashi, and Alfredo Ruggeri. Automatic evaluation of corneal nerve tortuosity in images from in vivo confocal microscopy. *Investigative ophthalmology & visual science*, 52(9):6404–6408, 2011.
- [220] D Schindele, A Meyer, DF von Reibnitz, V Kiesswetter, M Schostak, M Rak, and C Hansen. High resolution prostate segmentations for the prostatex-challenge [dataset]. *The Cancer Imaging Archive*, page 131, 2020.
- [221] Prah M Schmainda KM. Data from brain-tumor-progression. *The Cancer Imaging Archive*, 2018.

- [222] Lalithkumar Seenivasan, Mobarakol Islam, Adithya K Krishna, and Hongliang Ren. Surgical-vqa: Visual question answering in surgical scenes using transformer. In *International Conference on Medical Image Computing and Computer-Assisted Intervention*, pages 33–43. Springer, 2022.
- [223] Anjany Sekuboyina, Malek E Husseini, Amirhossein Bayat, Maximilian L"offler, Hans Liebl, Hongwei Li, Giles Tetteh, Jan Kukačka, Christian Payer, Darko Štern, et al. Verse: A vertebrae labelling and segmentation benchmark for multi-detector ct images. *Medical image analysis*, 73:102166, 2021.
- [224] Arnaud Arindra Adiyoso Setio, Alberto Traverso, Thomas De Bel, Moira SN Berens, Cas Van Den Bogaard, Piergiorgio Cerello, Hao Chen, Qi Dou, Maria Evelina Fantacci, Bram Geurts, et al. Validation, comparison, and combination of algorithms for automatic detection of pulmonary nodules in computed tomography images: the luna16 challenge. *Medical image analysis*, 42:1–13, 2017.
- [225] Uğur Şevik, Cemal Kösse, Tolga Berber, and Hidayet Erdöl. Identification of suitable fundus images using automated quality assessment methods. *Journal of biomedical optics*, 19(4):046006–046006, 2014.
- [226] Junji Shiraishi, Shigehiko Katsuragawa, Junpei Ikezoe, Tsuneo Matsumoto, Takeshi Kobayashi, Ken-ichi Komatsu, Mitate Matsui, Hiroshi Fujita, Yoshie Kodera, and Kunio Doi. Development of a digital image database for chest radiographs with and without a lung nodule: receiver operating characteristic analysis of radiologists' detection of pulmonary nodules. *American journal of roentgenology*, 174(1):71–74, 2000.
- [227] Amber L Simpson, Michela Antonelli, Spyridon Bakas, Michel Bilello, Keyvan Farahani, Bram Van Ginneken, Annette Kopp-Schneider, Bennett A Landman, Geert Litjens, Bjoern Menze, et al. A large annotated medical image dataset for the development and evaluation of segmentation algorithms. *arXiv preprint arXiv:1902.09063*, 2019.
- [228] Amber L Simpson, Jacob Peoples, John M Creasy, Gabor Fichtinger, Natalie Gangai, Krishna N Keshavamurthy, Andras Lasso, Jinru Shia, Michael I D'Angelica, and Richard KG Do. Preoperative ct and survival data for patients undergoing resection of colorectal liver metastases. *Scientific Data*, 11(1):172, 2024.
- [229] Korsuk Sirinukunwattana, Josien PW Pluim, Hao Chen, Xiaojuan Qi, Pheng-Ann Heng, Yun Bo Guo, Li Yang Wang, Bogdan J Matuszewski, Elia Bruni, Urko Sanchez, et al. Gland segmentation in colon histology images: The glas challenge contest. *Medical image analysis*, 35:489–502, 2017.
- [230] K Smith and T Nolan. Osteosarcoma data from ut southwestern/ut dallas for viable and necrotic tumor assessment (osteosarcoma-tumor-assessment). 2019.
- [231] Ecem Sogancioglu, Bram van Ginneken, Finn Behrendt, Marcel Bengs, Alexander Schlaefer, Miron Radu, Di Xu, Ke Sheng, Fabien Scalzo, Eric Marcus, et al. Nodule detection and generation on chest x-rays: Node21 challenge. arXiv preprint arXiv:2401.02192, 2024.
- [232] Fabio A Spanhol, Luiz S Oliveira, Caroline Petitjean, and Laurent Heutte. A dataset for breast cancer histopathological image classification. *Ieee transactions on biomedical engineering*, 63(7):1455–1462, 2015.
- [233] Joes Staal, Michael D Abràmoff, Meindert Niemeijer, Max A Viergever, and Bram Van Ginneken. Ridge-based vessel segmentation in color images of the retina. *IEEE transactions on medical imaging*, 23(4):501–509, 2004.
- [234] Yixuan Su, Tian Lan, Huayang Li, Jialu Xu, Yan Wang, and Deng Cai. Pandagpt: One model to instruction-follow them all, 2023.
- [235] John Suckling. The mammographic images analysis society digital mammogram database. In *Exerpta Medica. International Congress Series, 1994*, volume 1069, pages 375–378, 1994.
- [236] R Summers. Nih chest x-ray dataset of 14 common thorax disease categories. NIH Clinical Center: Bethesda, MD, USA, 2019.

- [237] Quan Sun, Yufeng Cui, Xiaosong Zhang, Fan Zhang, Qiying Yu, Zhengxiong Luo, Yueze Wang, Yongming Rao, Jingjing Liu, Tiejun Huang, et al. Generative multimodal models are in-context learners. *arXiv preprint arXiv:2312.13286*, 2023.
- [238] Yuxuan Sun, Hao Wu, Chenglu Zhu, Sunyi Zheng, Qizi Chen, Kai Zhang, Yunlong Zhang, Xiaoxiao Lan, Mengyue Zheng, Jingxiong Li, et al. Pathmmu: A massive multimodal expert-level benchmark for understanding and reasoning in pathology. arXiv preprint arXiv:2401.16355, 2024.
- [239] Siham Tabik, Anabel Gómez-Ríos, José Luis Martín-Rodríguez, Iván Sevillano-García, Manuel Rey-Area, David Charte, Emilio Guirado, Juan-Luis Suárez, Julián Luengo, MA Valero-González, et al. Covidgr dataset and covid-sdnet methodology for predicting covid-19 based on chest x-ray images. *IEEE journal of biomedical and health informatics*, 24(12):3595–3605, 2020.
- [240] Gemini Team, Rohan Anil, Sebastian Borgeaud, Yonghui Wu, Jean-Baptiste Alayrac, Jiahui Yu, Radu Soricut, Johan Schalkwyk, Andrew M Dai, Anja Hauth, et al. Gemini: a family of highly capable multimodal models. arXiv preprint arXiv:2312.11805, 2023.
- [241] Catalina Tobon-Gomez, Arjan J Geers, Jochen Peters, J"urgen Weese, Karen Pinto, Rashed Karim, Mohammed Ammar, Abdelaziz Daoudi, Jan Margeta, Zulma Sandoval, et al. Benchmark for algorithms segmenting the left atrium from 3d ct and mri datasets. *IEEE transactions on medical imaging*, 34(7):1460–1473, 2015.
- [242] Philipp Tschandl, Cliff Rosendahl, and Harald Kittler. The ham10000 dataset, a large collection of multi-source dermatoscopic images of common pigmented skin lesions. *Scientific data*, 5(1):1–9, 2018.
- [243] Andru P Twinanda, Sherif Shehata, Didier Mutter, Jacques Marescaux, Michel De Mathelin, and Nicolas Padoy. Endonet: a deep architecture for recognition tasks on laparoscopic videos. *IEEE transactions on medical imaging*, 36(1):86–97, 2016.
- [244] Eric Tzeng, Judy Hoffman, Kate Saenko, and Trevor Darrell. Adversarial discriminative domain adaptation. In *Proceedings of the IEEE conference on computer vision and pattern recognition*, pages 7167–7176, 2017.
- [245] Mart van Rijthoven, Zaneta Swiderska-Chadaj, Katja Seeliger, Jeroen van der Laak, and Francesco Ciompi. You only look on lymphocytes once. 2018.
- [246] Chuanbo Wang, Amirreza Mahbod, Isabella Ellinger, Adrian Galdran, Sandeep Gopalakrishnan, Jeffrey Niezgoda, and Zeyun Yu. Fuseg: The foot ulcer segmentation challenge. *Information*, 15(3):140, 2024.
- [247] Linda Wang, Zhong Qiu Lin, and Alexander Wong. Covid-net: A tailored deep convolutional neural network design for detection of covid-19 cases from chest x-ray images. *Scientific* reports, 10(1):19549, 2020.
- [248] Shuo Wang, Chen Qin, Chengyan Wang, Kang Wang, Haoran Wang, Chen Chen, Cheng Ouyang, Xutong Kuang, Chengliang Dai, Yuanhan Mo, et al. The extreme cardiac mri analysis challenge under respiratory motion (cmrxmotion). arXiv preprint arXiv:2210.06385, 2022.
- [249] Weihan Wang, Qingsong Lv, Wenmeng Yu, Wenyi Hong, Ji Qi, Yan Wang, Junhui Ji, Zhuoyi Yang, Lei Zhao, Xixuan Song, Jiazheng Xu, Bin Xu, Juanzi Li, Yuxiao Dong, Ming Ding, and Jie Tang. Cogvlm: Visual expert for pretrained language models, 2023.
- [250] Xiaosong Wang, Yifan Peng, Le Lu, Zhiyong Lu, Mohammadhadi Bagheri, and Ronald M Summers. Chestx-ray8: Hospital-scale chest x-ray database and benchmarks on weakly-supervised classification and localization of common thorax diseases. In *Proceedings of the IEEE conference on computer vision and pattern recognition*, pages 2097–2106, 2017.
- [251] Jakob Wasserthal, Hanns-Christian Breit, Manfred T Meyer, Maurice Pradella, Daniel Hinck, Alexander W Sauter, Tobias Heye, Daniel T Boll, Joshy Cyriac, Shan Yang, et al. Totalsegmentator: Robust segmentation of 104 anatomic structures in ct images. *Radiology: Artificial Intelligence*, 5(5), 2023.

- [252] Casper Winsnes, Emma Lundberg, Maggie, Phil Culliton, Trang Le, UAxelsson, and Wei Ouyang. Human protein atlas - single cell classification, 2021.
- [253] Chris Wright and Pauline Reeves. Radbench: benchmarking image interpretation skills. *Radiography*, 22(2):e131–e136, 2016.
- [254] Chaoyi Wu, Xiaoman Zhang, Ya Zhang, Yanfeng Wang, and Weidi Xie. Towards generalist foundation model for radiology by leveraging web-scale 2d&3d medical data, 2023.
- [255] Yiming Xiao, Hassan Rivaz, Matthieu Chabanas, Maryse Fortin, Ines Machado, Yangming Ou, Mattias P Heinrich, Julia A Schnabel, Xia Zhong, Andreas Maier, et al. Evaluation of mri to ultrasound registration methods for brain shift correction: the curious2018 challenge. *IEEE transactions on medical imaging*, 39(3):777–786, 2019.
- [256] Feng Xu, Chuang Zhu, Wenqi Tang, Ying Wang, Yu Zhang, Jie Li, Hongchuan Jiang, Zhongyue Shi, Jun Liu, and Mulan Jin. Predicting axillary lymph node metastasis in early breast cancer using deep learning on primary tumor biopsy slides. Frontiers in oncology, 11:759007, 2021.
- [257] Ruyi Xu, Yuan Yao, Zonghao Guo, Junbo Cui, Zanlin Ni, Chunjiang Ge, Tat-Seng Chua, Zhiyuan Liu, and Gao Huang. LLaVA-UHD: an lmm perceiving any aspect ratio and high-resolution images. *arXiv preprint arXiv:2403.11703*, 2024.
- [258] Jin Ye, Junlong Cheng, Jianpin Chen, Zhongying Deng, Tianbin Li, Haoyu Wang, Yanzhou Su, Ziyan Huang, Jilong Chen, Lei Jiang, et al. Sa-med2d-20m dataset: Segment anything in 2d medical imaging with 20 million masks. *arXiv preprint arXiv:2311.11969*, 2023.
- [259] Qinghao Ye, Haiyang Xu, Jiabo Ye, Ming Yan, Haowei Liu, Qi Qian, Ji Zhang, Fei Huang, and Jingren Zhou. mplug-owl2: Revolutionizing multi-modal large language model with modality collaboration. *arXiv preprint arXiv:2311.04257*, 2023.
- [260] Kaining Ying, Fanqing Meng, Jin Wang, Zhiqian Li, Han Lin, Yue Yang, Hao Zhang, Wenbo Zhang, Yuqi Lin, Shuo Liu, et al. Mmt-bench: A comprehensive multimodal benchmark for evaluating large vision-language models towards multitask agi. *arXiv preprint arXiv:2404.16006*, 2024.
- [261] Tianyu Yu, Haoye Zhang, Yuan Yao, Yunkai Dang, Da Chen, Xiaoman Lu, Ganqu Cui, Taiwen He, Zhiyuan Liu, Tat-Seng Chua, and Maosong Sun. Rlaif-v: Aligning mllms through open-source ai feedback for super gpt-4v trustworthiness. arXiv preprint arXiv:2405.17220, 2024.
- [262] Xiang Yue, Yuansheng Ni, Kai Zhang, Tianyu Zheng, Ruoqi Liu, Ge Zhang, Samuel Stevens, Dongfu Jiang, Weiming Ren, Yuxuan Sun, et al. Mmmu: A massive multi-discipline multimodal understanding and reasoning benchmark for expert agi. *arXiv preprint arXiv:2311.16502*, 2023.
- [263] Xiang Yue, Yuansheng Ni, Kai Zhang, Tianyu Zheng, Ruoqi Liu, Ge Zhang, Samuel Stevens, Dongfu Jiang, Weiming Ren, Yuxuan Sun, et al. Mmmu: A massive multi-discipline multimodal understanding and reasoning benchmark for expert agi. In *Proceedings of the IEEE/CVF Conference on Computer Vision and Pattern Recognition*, pages 9556–9567, 2024.
- [264] Anna Zawacki, Carol Wu, George Shih, Julia Elliott, Mikhail Fomitchev, Mohannad Hussain, ParasLakhani, Phil Culliton, and Shunxing Bao. Siim-acr pneumothorax segmentation, 2019.
- [265] Minghui Zhang, Yangqian Wu, Hanxiao Zhang, Yulei Qin, Hao Zheng, Wen Tang, Corey Arnold, Chenhao Pei, Pengxin Yu, Yang Nan, et al. Multi-site, multi-domain airway tree modeling. *Medical Image Analysis*, 90:102957, 2023.
- [266] Pan Zhang, Xiaoyi Dong, Bin Wang, Yuhang Cao, Chao Xu, Linke Ouyang, Zhiyuan Zhao, Shuangrui Ding, Songyang Zhang, Haodong Duan, Wenwei Zhang, Hang Yan, Xinyue Zhang, Wei Li, Jingwen Li, Kai Chen, Conghui He, Xingcheng Zhang, Yu Qiao, Dahua Lin, and Jiaqi Wang. Internlm-xcomposer: A vision-language large model for advanced text-image comprehension and composition. *arXiv preprint arXiv:2309.15112*, 2023.

- [267] Shaoting Zhang and Dimitris Metaxas. On the challenges and perspectives of foundation models for medical image analysis. *Medical Image Analysis*, page 102996, 2023.
- [268] Xiaoman Zhang, Chaoyi Wu, Ziheng Zhao, Weixiong Lin, Ya Zhang, Yanfeng Wang, and Weidi Xie. Pmc-vqa: Visual instruction tuning for medical visual question answering, 2023.
- [269] Zhongchen Zhao, Huai Chen, and Lisheng Wang. A coarse-to-fine framework for the 2021 kidney and kidney tumor segmentation challenge. In *International Challenge on Kidney and Kidney Tumor Segmentation*, pages 53–58. Springer, 2021.

GMAI-MMBench: A Comprehensive Multimodal Evaluation Benchmark Towards General Medical AI

Supplementary Materials

Contents

Su	upplementary Materials	31
A	Related work	31
	A.1 Large Vision-Language Model(LVLMs)	. 31
	A.2 Benchmarks	. 32
В	Dataset Details	32
C	Details of Well-categorized Data Structure	38
	C.1 Data Statistics	. 38
	C.2 Lexical Tree	. 39
D	Evaluation	42
	D.1 Evaluation Metric for Single-choice Questions	. 42
	D.2 Evaluation Metric for Multiple-choice Questions	. 42
	D.3 Evaluated Models	. 43
E	Results	43
	E.1 Quantitative Results	. 43
	E.2 Case Study	. 47

A Related work

A.1 Large Vision-Language Model(LVLMs)

In contrast to traditional deep learning models, Large Vision-Language Models (LVLMs) offer a broader spectrum of possibilities for AI-assisted healthcare. Their user-friendly and intuitive interaction mechanisms make them one of the most promising paradigms for future AI applications. Among the multitude of LVLMs, prominent proprietary models such as GPT-40 [5], Claude3-opus [13], and Qwen-max [18] exemplify the pinnacle of contemporary general-purpose large models. Additionally, numerous open-source general-purpose models have emerged, including the InternVL series [47, 46], LLAVA series [147, 148, 43], DeepSeek series [155], CogVLM series [249], InstructBLIP series [56], Idefics series [137], XComposer series [43, 266, 62, 63], Yi-VL series [7], Xtuner series [54], and MiniCPM series [103, 257]. These open-source models are rapidly evolving due to their accessibility and collaborative development.

To address specialized medical tasks, researchers have trained and fine-tuned these large models using domain-specific medical data, resulting in specialized large models. Noteworthy examples include LLaVA-Med [138] derived from the LLAVA series, and MedDr [95] based on the InternLM framework. The advent of these specialized medical models has laid a solid foundation for the application of LVLMs in the healthcare sector, highlighting their transformative potential and accelerating their development within the medical domain.

A.2 Benchmarks

In the swiftly emerging and burgeoning domain of LVLMs, the significance of rigorous evaluation cannot be overstated. Benchmarking serves as a crucial metric for guiding model enhancement, identifying deficiencies, and steering the trajectory of model development. Within the medical domain, benchmarks are typically categorized into specialized and general-purpose benchmarks.

Specialized benchmarks are often concentrated on a particular modality or medical discipline. For instance, VQA-RAD [136], SLAKE [145], and RadBench [253] focus on radiology, while PathVQA [96] and PathMMU [238] are dedicated to pathology. These benchmarks provide a wealth of evaluation data for specific modalities or disciplines, enabling comprehensive assessment of capabilities within targeted fields. However, their limited generalizability constrains their broader applicability.

In addition to these specialized benchmarks, there exist general-purpose medical benchmarks that span multiple medical domains. Prominent examples include MMMU [263], OminimedVQA [106], and MMT-Bench [260]. These comprehensive benchmarks facilitate a more holistic evaluation of a model's overall competence in the medical field. Nonetheless, these general-purpose benchmarks often exhibit shortcomings in various aspects such as the volume of tasks, number of modalities, data distribution, and granularity of data. Addressing these limitations presents a significant challenge that necessitates prompt resolution.

The development and refinement of benchmarks are indispensable for the progress of LVLMs in healthcare. By elucidating the capabilities and limitations of specialized and general-purpose benchmarks, it becomes evident that while specialized benchmarks excel in evaluating domain-specific performance, their lack of generalizability is a notable drawback. Conversely, general-purpose benchmarks offer a broader assessment across multiple medical fields but often fall short in task diversity, modality coverage, and data granularity. Therefore, there is an urgent need for more comprehensive and robust benchmarks to bridge these gaps and better support the advancement of LVLMs in healthcare.

B Dataset Details

In this section, we provide the detailed datasets used in GMAI-MMBench, including the name of the dataset or challenge, the number of sub-datasets in it, the modality, the dimension of data, the task type, and the number of cases. As shown in Table 4, GMAI-MMBench is constructed from 284 datasets across 38 medical image modalities. These datasets are derived from the public (268) and several hospitals (16) that have agreed to share their ethically approved data.

Table 4: Detailed datasets information in GMAI-MMBench. As one challenge/dataset may contain several sub-tasks or sub-challenges in the medical area, we count them in the "N" (second column). In the dimension (Dim) column, 2D and 3D denote the dimensions of the original data, respectively. In the task type (Task) column, Cls, MCls, Seg, and Det indicate classification, multi-label classification, segmentation, and detection, respectively. The count represents the number of cases used in GMAI-MMBench.

Challenge / Dataset	N	Modality	Dim	Task	Count
5K+ CT Images on Fractured	1	CT	2D	Cls	60
Limbs [215]					
AAPM RT-MAC 2019 [40]	1	T2 weighted MRI	3D	Seg	68
Abdomenatlas 1.0 [205]	1	CT	3D	Seg	52
AbdomenCT-1K [164]	1	CT	3D	Seg	28
ACDC 2017 [30]	1	MRI	3D	Seg	10
ACRIMA [60]	1	Fundus Photography	2D	Cls	1
ADAM 2020 [68]	1	Fundus Photography	2D	Cls	1
Adrenal-ACC-Ki67-Seg [177]	1	CT	3D	Seg	60
AGE 2019 [74]	1	OCT	2D	MCls	20
AIDA-E 2016	3	Endoscopy	2D	Cls	187
AIIB23 [183]	1	CT	3D	Seg	34
AIROGS [58]	1	Fundus Photography	2D	Cls	57
AMOS 2022 [116]	1	MRI, CT	3D	Seg	148
APTOS 2019 [125]	1	Fundus Photography	2D	Cls	14

ATI AS 2022 [206]	1 1	T1 weighted MDI	2D	Coo	1.6
ATLAS 2023 [206] ATM 2022 [265]	1 1	T1 weighted MRI CT	3D 3D	Seg	16 26
Atm 2022 [203] AtriaSeg 2018 [265]	1	LGE MRI	3D	Seg Seg	20
Augemnted ocular diseases	1	Fundus Photography	2D	Cls	97
AV Nicking Quantification [186]	1	Fundus Photography	2D	Cls	71
Bacteria Detection with Darkfield	1	Microscopy	2D	Seg	120
Microscopy [201]	1	Meroscopy		505	120
BCNB [256]	9	Histopathology	2D	Cls	360
BCSS [12]	1	Histopathology	2D	Seg	102
BioMediTech [184]	1	Microscopy	2D	Cls	120
Blood Cell Images [180]	1	Microscopy	2D	Cls	55
BloodCell from Heywhale	1	Microscopy	2D	Det	90
Bone-Marrow-Cytomorphology [172]	1	Histopathology	2D	Cls	484
Brain-Tumor-Progression [221]	1	T2 weighted MRI, T1 weighted	3D	Seg	60
		MRI, FLAIR MRI, ADC MRI			
BraTS 2020 [33, 22, 23]	1	FLAIR MRI	3D	Seg	4
BraTS 2021 [22, 23, 20]	1	FLAIR MRI	3D	Seg	2
BraTS-TCGA-GBM [216]	1	T1 MRI	3D	Seg	4
BraTS-TCGA-LGG [21]	1	T2 MRI, FLAIR MRI, T1Gd	3D	Seg	16
D1-II:- [222]	4	MRI	20	CI-	60
BreakHis [232] Breast Cancer Cell Seg [79]	1	Histopathology	2D 2D	Cls	60 18
BRIGHT [111, 193]	1	Histopathology Histopathology	2D 2D	Seg Cls	117
BTCV-Abdomen [135]	1	CT	3D	Seg	60
BTCV-Cervix [135]	1	CT	3D	Seg	96
BUSI [8]	1	UltraSound	2D	Seg	60
C-NMC 2019 [182]	1	Histopathology	2D	Cls	28
CAD-PE [83]	1	CT	3D	Seg	46
cataract dataset [121]	1	Fundus Photography	2D	Cls	34
Cervix93 Cytology Dataset [198]	1	Microscopy	2D	Cls	60
CETUS 2014	1	UltraSound	3D	Seg	2
CHAOS [127, 128]	1	T2 weighted MRI, T1 weighted	3D	Seg	14
		MRI			
Chest CT-Scan images Dataset [90]	1	CT	2D	Cls	81
Chest X-Ray Images with	1	X-ray	2D	Seg	30
Pneumothorax Masks [264]					
ChestX-Det [143]	1	X-ray	2D	Seg	674
ChestX-Det [143]	1	X-ray	2D	Det	339
Chiu_BOE_2013_dataset [49]	1	Adaptive Optics	2D	Seg	52
CMDM-4: 2022 [249]	1	Ophthalmoscopy	2D	C	10
CMRxMotion 2022 [248] Colorectal-Liver-Metastases [228]	1 1	CMR CT	3D 3D	Seg	12 10
Continuous Registration	1	CT	3D	Seg Seg	6
Corneal Nerve [218]	1	Microscopy	2D	Cls	35
Corneal Nerve Tortuosity	1	Microscopy	2D	Cls	30
Grading [219]	1	Microscopy		CIS	50
CoronaHack [52]	1	X-ray	2D	Cls	8
COVID-19 CT scans [192, 81, 122]	1	CT	3D	Seg	74
Covid-19 Image Dataset [209]	1	X-ray	2D	Cls	5
COVID-19 Radiography	1	X-ray	2D	Cls	40
Database [51]					
COVID-19-20 [214]	1	CT	3D	Seg	30
COVID-19-CT-Seg [192]	1	CT	3D	Seg	30
COVID19 with Pneumonia and	1	X-ray	2D	Cls	21
Normal Chest Xray(PA)					
Dataset [16]		37		C	4
COVIDGR [239]	1	X-ray	2D	Cls	1
COVIDx CXR-4 [247]	2	X-ray	2D	Cls	59
CRAG [84]	1	Histopathology V roy	2D	Seg	16
CRASS12 [101]	1 1	X-ray Histopathology	2D 2D	Seg Cls	60 210
CRC100K [126] CT-ICH [102]	1	CT	2D 2D	Seg	60
CT-ICH [102] CT-ORG [212]	1	CT	3D	Seg	40
CTPelvic1K [150]	1	CT	3D	Seg	168
				508	100

CTSpine1K [59]	1 1	CT	3D	Seg	40
			1	_	
Curious 2022 [255]	1	UltraSound	3D	Seg	60
CVC-ClinicDB [28]	1	Endoscopy	2D	Seg	10
DDTI [195]	1	UltraSound	2D	Seg	60
DeepDRiD [152]	3	Fundus Photography	2D	Cls	73
derm7pt [129]	1	Dermoscopy	2D	Cls	5
Diabetic Retinopathy Arranged [185]	1	Fundus Photography	2D	Cls	60
Diabetic Retinopathy Detection [65]	1	Fundus Photography	2D	Cls	52
Diagnosis of Diabetic	1	Fundus Photography	2D	Cls	42
Retinopathy [57]	1	1 undus 1 notography	20	CIS	72
	1	II:-44b-1	20	C	60
DigestPath 2019 [55]	1	Histopathology	2D	Seg	60
DigestPath 2020 [55]	1	Histopathology	2D	Cls	60
DRAC 2022 [204]	1	Fundus Photography	2D	Seg	58
DRIMDB [225]	1	Fundus Photography	2D	Cls	37
DRIVE [233]	1	Fundus Photography	2D	Seg	14
EAD 2020 [9]	1	Endoscopy	2D	Det	210
EDD 2020 [9]	2	Endoscopy	2D	Seg	198
EDD 2020 [9]	1	Endoscopy	2D	Det	120
EMIDEC 2020 [134]	1	MRI	3D	Seg	62
EndoVis 2015 [29]	1		2D		
		Endoscopy		Seg	10
EndoVis 2017 KBD [11]	1	Endoscopy	2D	Seg	16
EndoVis 2018 RSS [10]	1	Endoscopy	2D	Seg	370
EndoVisSub-Instrument	1	Endoscopy	2D	Seg	86
Eye OCT Datasets [167]	1	OCT	2D	Cls	14
Finding and Measuring Lungs in CT	1	CT	2D	Seg	60
Data [166]					
Finding and Measuring Lungs in CT	1	CT	3D	Seg	8
Data [166]	1		02	508	Ü
Fitzpatrick17k [85]	1	Dermoscopy	2D	Cls	270
		**			22
FLARE 2021 [162]	1	CT	3D	Seg	
FLARE 2022 [163]	1	СТ	3D	Seg	76
Fundus Images for the Study of	1	Fundus Photography	2D	Cls	134
Diabetic Retinopathy [26]					
FUSC 2021 [246]	1	Dermoscopy	2D	Seg	60
GAMMA [73]	1	Fundus Photography	2D	Cls	70
GlaS [229]	1	Histopathology	2D	Seg	44
GOALS 2022 [69]	1	OCT	2D	Seg	180
HaN-Seg [199]	1	CT	3D	Seg	96
Harvard-GDP1000 [161]	1	Fundus Photography	2D	Cls	53
2 3	1	CT	3D		24
HCC-TACE-Seg [178]				Seg	
HeartSegMRI [241]	1	MRI	3D	Seg	2
HErlev [110]	1	Histopathology	2D	Cls	166
HRF [35]	1	Fundus Photography	2D	Cls	3
Human Protein Atlas - Single Cell	1	Microscopy	2D	MCls	2927
Classification [252]					
HVSMR 2016 [190]	1	MRI	3D	Seg	16
ICIAR 2018 [15]	1	Microscopy	2D	Cls	28
ICIAR 2018 [15]	1	Microscopy	2D	Seg	238
IDRiD [202]	1	Fundus Photography	2D	Seg	232
Intel & MobileODT Cervical Cancer	1	Colposcopy	2D	Cls	90
	1	Corposcopy	20	CIS	90
Screening [27]		ъ	20	CI.	60
ISIC 2016 [88]	1	Dermoscopy	2D	Cls	60
ISIC 2016 [88]	1	Dermoscopy	2D	Seg	48
ISIC 2018 [242]	1	Dermoscopy	2D	Seg	252
ISIC 2018 [242]	1	Dermoscopy	2D	Cls	32
ISIC 2019	1	Dermoscopy	2D	Cls	171
ISIC 2020 [213]	1	Dermoscopy	2D	Cls	30
ISPY1-Tumor-SEG-Radiomics [48]	1	DCE MRI	3D	Seg	60
	1		3D	_	
IVDM3Seg [86]	1	Fat MRI, Water MRI, In-phase	ענ	Seg	60
I CARR I' ' 51043	,	MRI, Opposed-phase MRI	25	C	_
IvyGAP-Radiomics [194]	1	FLAIR MRI	3D	Seg	2
JSIEC [41]	1	Fundus Photography	2D	Cls	509
JSRT [226]	1	X-ray	2D	Seg	60
JSRT [226]	1	X-ray	2D	Cls	120

				_	
Kidney Boundary Detection [94]	1	Endoscopy	2D	Seg	44
KiPA 2022 [97]	1	CT	3D	Seg	158
KiTS 2019 [99]	1	CT	3D	Seg	16
KiTS 2021 [269]	1	CT	3D	Seg	82
Knee Osteoarthritis Dataset with	1	X-ray	2D	Cls	150
Severity Grading [45]		11 111		015	100
	1	Endoscony	2D	Cls	227
Kvasir [200]	ļ.	Endoscopy	2D		237
Kvasir-SEG [114]	1	Endoscopy	2D	Seg	10
KvasirCapsule-SEG [115]	1	Endoscopy	2D	Seg	6
LAScarQS 2022 [140]	1	LGE MRI	3D	Seg	2
LC25000 [34]	1	Histopathology	2D	Cls	150
Learn2Reg2022	1	CT	3D	Seg	56
Leukemia Classification [87]	1	Microscopy	2D	Cls	32
LiTS [32]	1	CT	3D	Seg	24
LNDb [196]	1	CT	3D	Seg	20
	1		3D		22
Longitudinal Multiple Sclerosis	1	MP-RAGE MRI, T2 MRI, PD	שנ	Seg	22
Lesion Segmentation		MRI, FLAIR MRI			
Challenge [39]					
LUAD-CT-Survival [82]	1	CT	3D	Seg	60
LUNA 2016 [224]	1	CT	3D	Seg	8
LYSTO [245]	1	Histopathology	2D	Cls	853
M&Ms-2 [170]	1	MRI	3D	Seg	12
m2cai16-tool-locations [117]	1	Endoscopy	2D	Det	210
m2caiSeg [169]	1	Endoscopy	2D	Seg	690
	1	Histopathology	2D		l
Malaria from Heywhale	l	1 23		Cls	30
Malignant Lymphoma	1	Histopathology	2D	Cls	90
Classification [189]					
MED-NODE [80]	1	Dermoscopy	2D	Cls	11
MESSIDOR [4]	1	Fundus Photography	2D	Cls	60
MHSMA [112]	4	Microscopy	2D	Cls	234
MIAS Mammography [235]	1	X-ray	2D	Cls	145
MM-WHS 2017 [160]	1	MRI, CT	3D	Seg	140
	1		2D	Cls	150
Mpox Skin Lesion Dataset [108]	l	Dermoscopy			
MRL Eye Dataset [76]	6	Infrared Reflectance (IR)	2D	Cls	329
		imaging			
MSD - Colon [227]	1	CT	3D	Seg	60
MSD - Heart [227]	1	MRI	3D	Seg	2
MSD - Hepatic Vessel [14]	1	CT	3D	Seg	60
MSD - Liver [14]	1	СТ	3D	Seg	16
MSD - Lung [14]	1	CT	3D	Seg	18
MSD - Pancreas [14]	1	CT	3D	Seg	68
- 3	1	CT	3D		
MSD - Spleen [14]	ļ.			Seg	6
MSSEG 2008 [258]	1	T2 MRI, T1 MRI	3D	Seg	6
MSSEG 2016 [53]	1	T2 MRI, MRI, Gadolinium MRI,	3D	Seg	32
		T1 MRI, FLAIR MRI			
MyoPS 2020 [160]	1	DE MRI, T2 MRI, MRI	3D	Seg	100
NIH Chest X-rays [236]	1	X-ray	2D	Cls	16
NIH Chest X-rays [187, 250]	1	X-ray	2D	MCls	2293
NODE21 [231]	1	X-ray	2D	Det	4
OCCISCOverlapping Cervical	1	Microscopy	2D	Seg	90
Cytology Image	1	wherescopy	210	505	70
Segmentation [156, 157]	1	E 1 DI 4 1	an	MOL	116
ODIR 2019	1	Fundus Photography	2D	MCls	116
OLIVES [203]	1	Fundus Photography	2D	Cls	60
Osteosarcoma-Tumor-	1	Histopathology	2D	Cls	60
Assessment [230]					
PAD-UFES-20 [191]	1	Dermoscopy	2D	Cls	68
PALM 2019 [107]	1	Fundus Photography	2D	Cls	25
PANDA [36]	1	Histopathology	2D	Cls	139
PanNuke [77, 78]	1	Histopathology	2D	Seg	300
	!				
Parse 2022 [158]	1	CT	3D	Seg	14
PDDCA [210]	2	СТ	3D	Seg	78
PH2 Database [175]	1	Dermoscopy	2D	Cls	97
PI-CAI [217]	1	T2 weighted MRI, MRI	3D	Seg	32

DI CALICATA		TO THE LANDI MOI	1 2D		1 20
PI-CAI [217]	1 1	T2 weighted MRI, MRI	3D 2D	Seg Cls	28 360
PitVis	1	Endoscopy CT			
PleThora [133]		_	3D 3D	Seg	120
PROMISE 2009 [31]	1	T2 weighted MRI	1	Seg	8
PROMISE 2012 [144]	1	MRI	3D	Seg	_
Prostate-Anatomical-Edge-	1	CT	3D	Seg	18
Cases [123]	1	T2: -b4- 4 MDI	2D	0	
PROSTATEx-Seg-HiRes [220]	1	T2 weighted MRI	3D	Seg	6
Pulmonary Chest X-Ray	1	X-ray	2D	Cls	12
Abnormalities [109]		37	200	C1	1.0
Pulmonary Chest X-Ray	1	X-ray	2D	Cls	13
Abnormalities [244]	١.	CIT	25		
Pulmonary Embolism in CT	1	CT	3D	Seg	14
images [171]		-			
QIBA-VolCT-1B [173]	1	CT	3D	Seg	60
QIN-LungCT-Seg [113]	1	CT	3D	Seg	6
QIN-PROSTATE-Repeatability [70]	1	T2 weighted MRI, DCE MRI,	3D	Seg	80
		ADC MRI			
RadImageNet [174]	1	UltraSound, MRI, CT	2D	Cls	4608
RAVIR [93]	1	Infrared Reflectance (IR)	2D	Seg	92
		imaging			
REFUGE2 [139, 188]	1	Fundus Photography	2D	Seg	20
Retina Fundus Image	1	OCT	2D	Cls	135
Registration [100]					
Retinal OCT Images [131]	1	OCT	2D	Cls	14
RHUH-GBM [42]	1	T1ce MRI, T2 MRI, ADC MRI	3D	Seg	10
RibFrac2020 [118]	1	CT	3D	Seg	60
RIDER-LungCT-Seg [6]	1	CT	3D	Seg	26
RIM-ONE [75]	1	Fundus Photography	2D	Seg	60
RITE [104]	1	Fundus Photography	2D	Seg	16
Robotic Instrument	1	Endoscopy	2D	Seg	74
Segmentation [11]	-	F		~ - 8	
ROSE [165]	1	Fundus Photography	2D	Seg	30
RSNA Intracranial Hemorrhage	1	CT	2D	MCls	289
Detection [71]	-	01		1.1015	
RSNA Pediatric Bone Age	1	X-ray	2D	Cls	1
Challenge [89]	1	71 1u _j	20		
RUS-CHN	1	X-ray	2D	Cls	265
RUS-CHN SAML [151]	1	T2 weighted MRI	3D	Seg	6
SARAS-MESAD [25, 24]	1	Endoscopy	2D	Det	635
SEG.A. 2023 [119, 197, 208, 168]	1	CT	3D	Seg	2
SegPC-2021 [15, 32]	1	Histopathology	2D	Seg	30
SegTHOR [98]	1	CT	3D	Seg	48
SIIM-ACR Pneumothorax	1		2D	-	
	1	X-ray	2D	Seg	16
Segmentation [264] SIIM-ACR Pneumothorax	1	V	2D	Cls	58
	1	X-ray	2D	CIS	36
Segmentation [264]	1	V	2D	CI	00
SIIM-FISABIO-RSNA COVID-19	1	X-ray	2D	Cls	90
Detection [130]	1	OCT	2D		4.0
SinaFarsiu-008-Chiu BOE 2012 [50]	1	OCT	2D	Seg	46
SinaFarsiu-009-Chiu BOE 2013 [49]	1	OCT	2D	Seg	8
SinaFarsiu-010-Rabbani IOVS	1	OCT	2D	Seg	48
2014 [207]		0.00			•
SinaFarsiu-013-Estrada PAMI	1	OCT	2D	Cls	30
2015 [67]				_	
SLIVER 2007 [98]	1	CT	3D	Seg	6
SLN-Breast [38]	1	Histopathology	2D	Cls	2
SPPIN2023	1	T1Gd MRI	3D	Seg	60
STACOM SLAWT 2016 [124]	1	MRI, CT	3D	Seg	4
StructSeg 2019 [98]	4	CT	3D	Seg	242
SUN-SEG [176]	1	Endoscopy	2D	Seg	6
Surgical Instrument Multi-Domain	1	Endoscopy	2D	Seg	210
Segmentation Challenge					

Surgical Instrument Multi-Domain	1	Endoscopy	2D	Seg	2
Segmentation Challenge	١.		25		5 0
Syn-ISS	1	Endoscopy	2D	Seg	58
TCB Challenge [92]	1	Texture Characterization of Bone	2D	Cls	60
		Radiograph			
TotalSegmentator [251]	1	CT	3D	Seg	1218
UCSF-PDGM [37]	1	ASL MRI, DWI MRI, T1	3D	Seg	22
		weighted MRI, SWI MRI, DTI			
		MRI, MRI, FLAIR MRI			
Ultrasound Nerve Segmentation [179]	1	UltraSound	2D	Seg	60
UW-Madison GI Tract Image	1	MRI	2D	Seg	150
Segmentation [91]					
VerSe 2019 [223, 153]	1	CT	3D	Seg	94
VerSe 2020 [223, 153]	1	CT	3D	Seg	14
VinBigData Chest X-ray	1	X-ray	2D	Det	107
Abnormalities Detection [66]					
WORD [159]	1	CT	3D	Seg	72
Yangxi Dataset [146]	1	Fundus Photography	2D	Cls	60
In-House Dataset	1	Fundus Photography	2D	Cls	23
In-House Dataset	1	CT	3D	Seg	40
In-House Dataset	1	CT	3D	Seg	12
In-House Dataset	1	CT	3D	Seg	80
In-House Dataset	1	CTA	3D	Seg	10
In-House Dataset	1	CT	3D	Seg	18
In-House Dataset	1	CT	3D	Seg	34
In-House Dataset	1	CT	3D	Seg	60
In-House Dataset	1	CT	3D	Seg	76
In-House Dataset	1	CT	3D	Seg	60
In-House Dataset	1	CT	3D	Seg	18
In-House Dataset	1	CT	3D	Seg	96
In-House Dataset	1	CT	3D	Seg	150
In-House Dataset	1	CT	3D	Seg	40
In-House Dataset	1	CT	3D	Seg	14
In-House Dataset	1	CT	3D	Seg	82

C Details of Well-categorized Data Structure

C.1 Data Statistics

In this section, we present the comprehensive statistical information of GMAI-MMBench. Figure 6 offers a global view of the label distribution proportions for different clinical VQA tasks, departments, and perceptual granularities. The left pie chart (A) shows the distribution of clinical VQA tasks, with Disease Diagnosis (DD) being the most prevalent at 51.6%, followed by Severity Grading (SG) at 9.1%, Counting (C) at 5.4%, and Organ Recognition – Abdomen (OR-A) at 4.0%. The middle pie chart (B) depicts the distribution of cases across various departments, where Ophthalmolog (O) has the highest proportion at 11.3%, followed by Hematology (H) at 10.7%, General Surgery (GS) at 10.2%, and Urolog (U) at 9.7%. The right pie chart (C) represents the distribution of perceptual granularities, with Image Level accounting for the largest share at 49.2%, followed by Mask Level at 22.0%, and Contour Level at 22.0%. Specifically, Table 5 provides the statistical details for different clinical VQA tasks, including their full terms, abbreviations, and the number of questions associated with each task. Table 6 presents the statistical information for different departments, including each department's full term, abbreviation, and the number of questions contained within each department. Table 7 shows the statistical information for different granularity. In the detailed tables, the statistical information for multiple-choice questions is also included, specially, for multiple-choice questions, we count the frequency of choice appearances rather than the actual number of cases.

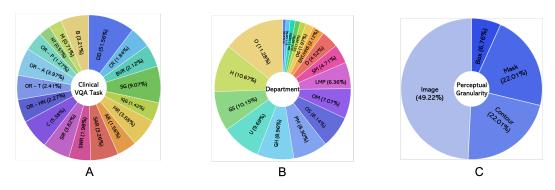

Figure 6: Label distribution for clinical VQA tasks, departments, and perceptual granularities.

Table 5: Statistics of the clinical VQA tasks and their sub-task abbreviations mentioned in the paper with their corresponding full terms.

Full Name	Abbreviation	Sing	le Choice		Multiple Choice				
run name	Abbieviation	Modalities	Labels	Cases	Modalities	Labels	Cases		
Attribute Recognition	AR	5	26	780	1	4	40		
Blood Vessels Recognition	BVR	7	15	436	-	-	-		
Bone	В	6	22	655	-	-	-		
Cell Recognition	CR	4	13	383	1	18	7614		
Counting	C	1	38	853	-	-	-		
Disease Diagnosis	DD	29	364	10167	3	26	8037		
Image Quality Grading	IQG	2	10	300	-	-	-		
Microorganism Recognition	MR	3	26	779	-	-	-		
Muscle	M	1	5	150	-	-	-		
Nervous Tissue	NT	2	4	120	-	-	-		
Organ Recognition - Abdomen	OR-A	7	28	838	-	-	-		
Organ Recognition - Head and Neck	OR-HN	5	16	480	-	-	-		
Organ Recognition - Pelvic	OR-P	6	9	270	-	-	-		
Organ Recognition - Thorax	OR-T	9	17	510	-	-	-		
Severity Grading	SG	5	64	1678	-	-	-		
Surgeon Action Recognition	SAR	1	23	635	-	-	-		
Surgical Instrument Recognition	SIR	1	27	790	-	-	-		
Surgical Workflow Recognition	SWR	1	14	420	-	-	-		

Table 6: Statistics of the departments and their sub-task abbreviations mentioned in the paper with their corresponding full terms.

Full Name	Abbreviation	Sing	le Choice		Multi	e	
ruii Naille	Abbieviation	Modalities	Labels	Cases	Modalities	Labels	Cases
Cardiovascular Surgery	CS	9	9	270	1	1	424
Dermatology	D	1	30	894	-	-	-
Endocrinology	E	3	7	210	-	-	-
Gastroenterology and Hepatology	GH	7	60	1774	-	-	-
General Surgery	GS	6	68	2009	-	-	-
Hematology	Н	6	80	2112	-	-	-
Infectious Diseases	ID	2	7	180	-	-	-
Laboratory Medicine and Pathology	LMP	2	45	1259	1	18	7614
Nephrology and Hypertension	NH	4	9	270	-	-	-
Neurosurgery	N	8	9	270	-	-	-
None (Attributes that do not belong to any department)	N/A	2	15	450	-	-	-
Obstetrics and Gynecology	OG	5	14	389	-	-	-
Oncology (Medical)	OM	20	51	1399	-	-	-
Ophthalmology	О	6	97	2232	2	11	218
Orthopedic Surgery	OS	8	54	1611	-	-	-
Otolaryngology (ENT)/Head and Neck Surgery	ENT/HNS	5	14	420	1	6	1015
Pulmonary Medicine	PM	2	55	1643	1	12	6420
Sports Medicine	SM	3	64	1919	-	-	-
Urology	U	8	33	933	-	-	-

Table 7: Statistics of the perceptual granularities. * and # denote the case for single choice and multiple choice, respectively.

Full Name	Modalities	Labels	Cases
Mask Level	36	188	5587
Contour Level	36	188	5587
Box Level	3	59	1715
Image Level*	13	474	12942
Image Level#	5	48	15691

C.2 Lexical Tree

To make the GMAI-MMBench more intuitive and user-friendly, we have systematized our labels and structured the entire dataset into a lexical tree, which is presented in HTML format as shown in Figure 7. Users can freely select the test contents based on this lexical tree. We believe that this customizable benchmark will effectively guide the improvement of models in specific areas. For instance, as mentioned in the main text, most models perform poorly at the bounding box level perception. Users can then update their models and test the accuracy at the bounding box level using this lexical tree, thereby achieving targeted improvements in model performance.

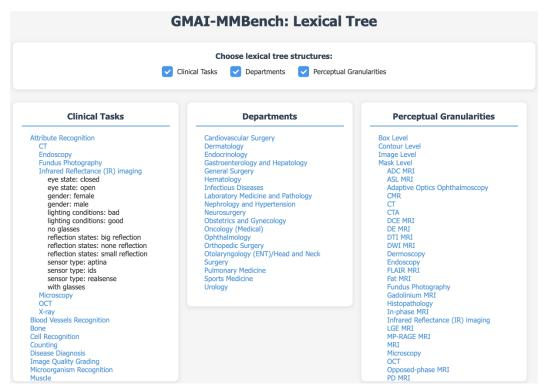

Figure 7: Overview of the lexical tree. The whole tree is provided in the attached HTML file named "Lexical tree.html".

Here, we specifically demonstrate how to customize the use of the lexical tree. First, select the data we need to test based on the users' requirements. In this example, we will focus on **ophthalmology** department and only **fundus photography** modality.

Step-by-Step Process:

- 1. **Select the Department:** First, navigate to the Lexical Tree interface and select the department relevant to our testing. In our case, we choose the "Ophthalmology" department from the available clinical tasks, as shown in Figure 8.
- Choose the Modality: Within the ophthalmology department, several modalities related to
 eye conditions are listed. We specifically select the "Fundus Photography" modality. This
 selection allows us to access all the keywords associated with fundus images, which are
 crucial for the next step.
- 3. **Keyword Filtering:** After selecting the fundus photography modality, a comprehensive list of keywords appears. These keywords are critical as they will be used to filter the relevant questions for the evaluation. Examples of keywords include "advanced glaucoma", "age-related macular degeneration", and "diabetic retinopathy" among others.
- 4. **Retrieve Question List:** The system filters and retrieves questions from the pre-prepared question list using the selected keywords. Each question includes multiple options, and the correct answer corresponds to the keyword used for filtering. However, the correct answers are hidden from the users during the evaluation process. For instance, a question may ask about identifying a condition shown in an image, with options like "A. advanced glaucoma", "B. early glaucoma", "C. non glaucoma", etc. The correct answer, such as "advanced glaucoma" is derived from the keyword used for filtering.
- 5. **Model Evaluation:** The filtered question list is then used to evaluate various models. In this example, models such as GPT-4, Claude3-Opus, Qwen-Max, and others are assessed for their accuracy in answering the questions. The results are compiled and displayed in a tabular format, showcasing each model's performance.

In addition to the provided example, this method allows for the independent testing of **any other departments**, **modalities**, **clinical tasks**, **and their combinations**. For instance, if the objective is to evaluate only ophthalmology, fundus photographs, and disease diagnosis tasks, further refinement of the keywords can be achieved following the initial selection. By accessing the disease diagnosis task and selecting the fundus photography modality, we can intersect the keywords from the department-fundus photography section with those from the clinical tasks-disease diagnosis section. The resulting keywords will represent those relevant exclusively to disease diagnosis tasks within the context of fundus photographs in ophthalmology.

In summary, the lexical tree provides a versatile framework for customizing evaluation processes across various medical domains, ensuring a comprehensive and focused assessment of model performance.

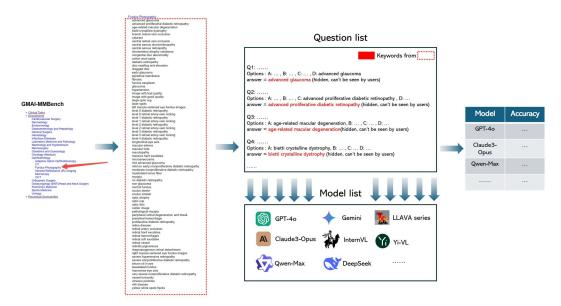

Figure 8: Example of how to use the Lexical Tree for customizing evaluations for the **ophthalmology** department and **fundus photography** modality. The process involves selecting the department (ophthalmology), choosing the modality (fundus photography), filtering questions using relevant keywords, and evaluating different models based on their accuracy in answering the filtered questions.

Evaluation

In this section, we will describe the evaluation process in detail. We evaluated various LVLMs, including medical-specific models, open-source general models, and closed-source API general models. We selected versions with approximately 7 billion parameters for testing, and the model weights were sourced from their respective official Hugging Face repositories. Our evaluation was conducted using the VLMEvalKit⁸ framework. For medical-specific models, we utilized the Multi-Modality-Arena repository for testing. Specifically, we input the prompt shown in Table 8 into the tested model to for evaluation, the option-only answers are expected. However, it's hard for some models to follow the instructions, if a model neither outputs a clear answer tagged by the letter options nor provides instructions to select an answer, we use ChatGPT-3.5-turbo-0613 to extract the answer from the model's outputs. If the answer cannot be extracted, we treat the outputs as errors. Otherwise, the extracted answers will be considered as the model's predicted answer for that question.

Table 8: Examples of single-choice and multiple-choice question prompts.

Prompt example for single-choice questions

Question: Observe the image. What is the most likely abnormality shown in the picture?

Options:

A.osteoporotic bone

B.healthy bone

Please select the correct answer from the options above.

<image>

Prompt example for multiple-choice questions

Question: Determine which part(s) is illustrated in the image.

Options:

A. cytosol

B. actin filaments

C. vesicles and punctate cytosolic patterns

D. microtubules

E. plasma membrane

F. endoplasmic reticulum

Please select all correct answers from the options above. Note that there is more than one correct answer.

Please output the answer options directly, separated by commas. For example: A,B

<image>

Evaluation Metric for Single-choice Questions

For all single-choice questions, we denote n_{correct} as the number of questions for which the model offered the correct answer, and $n_{\text{questions}}$ as the total number of questions. The ACC can be calculated as follows:

$$ACC = \frac{n_{\text{correct}}}{n_{\text{questions}}}.$$
 (1)

Evaluation Metric for Multiple-choice Questions

For all multiple-choice questions, we first count the number of correct predictions by the model within the groundtruth for each case, denoted as n_{match} . The length of the prediction is denoted as $l_{\text{prediction}}$, and the length of the groundtruth options are denoted as l_{truth} . The evaluation metrics for multiple-choice questions is calculated as follows:

$$ACC_{mcls} = \frac{n_{\text{match}}}{l_{\text{prediction}}},$$

$$Recall_{mcls} = \frac{n_{\text{match}}}{l_{\text{truth}}}.$$
(2)

$$Recall_{mcls} = \frac{n_{\text{match}}}{l_{\text{truth}}}.$$
 (3)

⁸https://github.com/open-compass/VLMEvalKit

https://github.com/OpenGVLab/Multi-Modality-Arena/tree/main/MedicalEval/ Question-answering_Score

Table 9: The model architecture of 50 LVLMs evaluated on GMAIMMBench.

Table	9: The model architecture of 50) LVLMS	s evaluated on GM	AIMMBench.
Series	Models	#Params	Vision Encoder	LLM
	MedVInT [268]	-	-	-
	Med-Flamingo [181]	8.3B	CLIP ViT/L-14	LLaMA-7B
26.1 1.1 1	LLaVA-Med [138]	-	CLIP ViT/L-14	Mistral-7B
Med model series	RadFM [254]	14B	3D ViT	MedLLaMA-13B
	Oilin-Med-VL-Chat [149]	_	Clip ViT/L-14	Chinese-LLaMA2-Chat-13B
	MedDr [95]	40B	InternViT-6B	Nous-Hermes-2-Yi-34B
	TransCore-M [3]	13.4B	CLIP ViT/L-14	PCITransGPT-13B
	VisualGLM-6B [61]	7.8B	EVA-CLIP	ChatGLM-6B
	mPLUG-Owl2 [259]	8.2B	CLIP ViT-L/14	LLaMA2-7B
	OmniLMM-12B [261]	12B	EVA02-5B	Zephyr-7B- β
Ungroupped series	PandaGPT 13B [234]	13B	ImageBind ViT-H/14	Vicuna-v0-13B
ongroupped series	Mini-Gemini-7B [141]	7B	CLIP-L	Vicuna-v1.5-7B
	Emu2-Chat [237]	37B	EVA-02-CLIP-E-plus	LLaMA-33B
	Flamingo v2 [17]	9B	CLIP ViT-L/14	MPT-7B
	MMAlaya [154]	7.8B	EVA-G	Alaya-7B-Chat
-	CogVLM-Chat [249]	17B	EVA-CLIP-E	Vicuna-v1.5-7B
CogVLM series	CogVLM-grounding-generalist [249]	17B	EVA-CLIP-E	Vicuna-v1.5-7B
InstructBLIP series	InstructBLIP-7B [56]	8B	EVA-G	Vicuna-7B
	DeepSeek-VL-1.3B [155]	1.3B	SAM-B & SigLIP-L	DeekSeek-1B
DeepSeek series	DeepSeek-VL-7B [155]	7.3B	SAM-B & SigLIP-L	DeekSeek-7B
Idefics series	Idefics-9B-Instruct [137]	9B	CLIP ViT-H/14	LLaMA 7B
- Idelies series	ShareCaptioner [43]	8B	EVA-G	InternLM-7B
	XComposer [266]	8B	EVA-CLIP-G	InternLM-7B
XComposer series	XComposer [200] XComposer2 [62]	7В	CLIP ViT-L/14	InternLM2-7B
_	XComposer2-4KHD [63]	7В 7В	CLIP VIT-L/14 CLIP ViT-L/14	InernLM2-7B
Yi-VL series	Yi-VL-6B [7]	6.6B	CLIP VIT-L/14	Yi-6B
11-VL Selles	InternVL-Chat-V1.1 [47]	19B	InternViT-6B	LLaMA2-13B
		40B	InternViT-6B	Nous-Hermes-2-Yi-34B
InternVL series	InternVL-Chat-V1.2 [47]	40B 40B	InternViT-6B	Nous-Hermes-2-Yi-34B
	InternVL-Chat-V1.2-Plus [47]	25.5B		InternLM2-Chat-20B
	InternVL-Chat-V1.5 [46]	7.6B	InternViT-6B	
	LLaVA-NeXT-mistral-7B [147]		CLIP ViT-L/14	Mistral-7B
LLaVA series	LLaVA-NeXT-vicuna-7B [147]	7.1B	CLIP ViT-L/14	Vicuna-v1.5-7B
	LLAVA-V1.5-7B [148]	7.2B	CLIP ViT-L/14	Vicuna-v1.5-7B
	ShareGPT4V-7B [43]	7.2B	CLIP ViT-L/14	Vicuna-v1.5-7B
	LLAVA-InternLM-7b [54]	7.6B	CLIP ViT-L/14	InternLM-7B
Xtuner series	LLAVA-InternLM2-7b [54]	8.1B	CLIP ViT-L/14	InternLM2-7B
	LLAVA-V1.5-7B-xtuner [54]	7.2B	CLIP ViT-L/14	Vicuna-v1.5-7B
	LLAVA-V1.5-13b-xtuner [54]	13.4B	CLIP ViT-L/14	Vicuna-v1.5-13B
MiniCPM series	MiniCPM-V [103]	2.8B	SigLip-400M	MiniCPM-2.4B
	MiniCPM-V2 [257]	2.8B	SigLip-400M	MiniCPM-2.4B
	Monkey [142]	9.8B	CLIP-ViT-BigHuge	Qwen-7B
Qwen series	Monkey-Chat [142]	9.8B	ViT-BigHuge	Qwen-7B
· · · · · · · · · · · · · · · · · · ·	Qwen-VL [19]	9.6B	CLIP ViT-G/16	QWen-7B
	Qwen-VL-Chat [19]	9.6B	CLIP ViT-G/16	Qwen-7B
	Qwen-VL-Max [18]	-	-	QwenLM
	Claude3-Opus [13]	-	-	-
API series	GPT-4o [5]	-	-	-
111 1 301103	GPT-4V [5]	-	-	-
	Gemini 1.0 [240]	-	-	-
	Gemini 1.5 [211]	-	-	-

D.3 Evaluated Models

In this paper, we evaluate 50 models on our GMAI-MMBench, and we list them in Table 9.

E Results

In this section, we first provide the complete quantitative results in our experiments, and then perform the case study by analyzing 53 representative examples of models' outputs.

E.1 Quantitative Results

The complete test results are shown in the table below. Table 10 shows the results in different clinical VQA tasks; Table 11 shows the results across different departments; Table 12 shows the results in different perceptual granularities.

Table 10: Results for single-choice questions of 50 different LVLMs on clinical VQA tasks. The best-performing model in each category is **in-bold**, and the second best is <u>underlined</u>.

				- 6													_			
Model name	Overall (val)	Overall (test)	AR	BVR	В	CR	C	DD	IQG	MR	M	NT	OR-A	OR-HN	OR-P	OR-T	SG	SAR	SIR	SWR
Random	25.70	25.94	38.20	22.73	22.92				27.13	27.00	20.00	24.75	21.37	22.93	22.33	21.18	32.43	24.23	21.39	23.71
							dical S													
MedVInT [268]	2.29	1.96	5.75	0.00	0.00	0.00		2.11	4.05	0.00	0.00	0.00	0.11	0.00	0.00	0.12	7.36	0.00	1.88	0.00
Med-Flamingo [181]	12.74	11.64	6.67	10.14					12.15			18.18	9.26	18.27		11.53				11.43
LLaVA-Med [138]	20.54	19.60							20.24					23.73		19.65				
Qilin-Med-VL-Chat [149]	22.34	22.06	29.57	19.41	16.46	23.79	15.79	24.19	21.86	16.62	7.20	13.64	24.00	14.67	12.67	15.53	26.13	24.42	17.37	25.71
RadFM [254]	22.95	22.93							23.48					24.93		21.53				
MedDr [95]	41.95	43.69	41.20	50.70	37.85				36.03	31.45	29.60	47.47	33.37	51.33	32.67	44.47	35.14	25.19	25.58	32.29
C 1911		- //		4.00	2.02		pen-So			0.15	0.00		0.22	1.05	1.65	2.00	1.00	0.00	4.00	0.55
CogVLM-grounding-generalist [249]	5.20	5.66	3.11	4.02	2.92		10.83		9.72	0.15		11.11		1.87	1.67	2.00	1.65	0.00	4.02	0.57
XComposer [266]	8.92	7.67	1.38	7.69			22.86		6.07	5.49		16.16		8.67	2.00		11.94		3.17	4.00
PandaGPT 13B [234]	16.69	16.27							13.36					27.33		16.71				
Flamingo v2 [17]	25.58	26.34							25.91					22.13		22.00				
VisualGLM-6B [61]	29.58	30.45							29.96					24.80		29.88				
Idefics-9B-Instruct [137]	29.74	31.13							25.51					32.80		23.41				
InstructBLIP-7B [56]	31.80	30.95							31.58					27.47		24.82				
Mini-Gemini-7B [141]	32.17	31.09							29.96					36.53		31.76				
MMAlaya [154]	32.19	32.30							28.34					31.20		34.59				
Qwen-VL [19]	34.80	36.05							24.70					31.87		31.18				
Yi-VL-6B [7]	34.82	34.31							26.72					31.20		30.59				
LLaVA-NeXT-vicuna-7B [147]	34.86	35.42							32.39					34.98		32.82				
Qwen-VL-Chat [19]	35.07	36.96	38.09	40.56	38.00	32.20	25.71	44.07	24.70	30.56	24.00	40.91	29.37	36.53	26.00	27.29	35.14	16.54	20.10	34.00
CogVLM-Chat [249]	35.23	36.08	40.97	30.77	27.69	32.74	19.40	41.10	36.84	34.72	24.00	40.91	36.74	37.33	26.00	33.65	36.56	20.19	23.95	26.57
Monkey [142]	35.48	36.39	38.32	35.31	35.54	34.53	23.16	43.40	31.98	30.12	19.20	33.33	30.00	32.53	25.33	31.65	34.46	20.00	20.27	30.29
mPLUG-Owl2 [259]	35.62	36.21	37.51	41.08	30.92	38.10	27.82	41.59	28.34	32.79	22.40	40.91	24.74	38.27	23.33	36.59	33.48	20.58	23.01	32.86
ShareCaptioner [43]	36.37	36.19	42.35	32.69	31.08	27.19	30.83	41.19	30.36	33.23	28.40	42.93	27.79	33.73	28.33	40.71	29.58	20.96	28.83	30.00
Emu2-Chat [237]	36.50	37.59	43.27	47.73	26.31	40.07	28.12	44.00	36.44	28.49	20.40	31.82	26.74	37.60	26.67	29.76	33.63	23.27	26.43	29.43
XComposer2-4KHD [63]	36.66	38.54	41.89	39.86	28.77	40.43	20.60	44.25	35.22	33.53	22.80	42.42	34.84	29.60	44.00	39.53	35.21	21.54	27.20	38.00
ShareGPT4V-7B [43]	36.71	36.70	43.96	37.59	21.54	37.57	18.80	43.26	32.39	27.30	22.80	43.43	29.47	37.33	22.00	31.76	34.98	24.42	25.06	30.00
LLaVA-NeXT-mistral-7B [147]	37.20	37.16	38.43	27.98	20.31	29.16	20.60	47.19	30.36	32.64	22.40	55.56	32.75	25.58	17.56	34.04	28.38	23.27	24.12	37.43
LLAVA-V1.5-13b-xtuner [54]	37.82	38.74	44.65	29.02	27.08	38.28	28.87	45.32	32.79	30.12	20.40	45.96	33.47	42.53	44.33	37.53	33.48	19.62	22.58	35.43
OmniLMM-12B [261]	37.89	39.30	39.82	40.56	32.62	37.57	24.81	46.68	35.63	35.01	27.60	57.58	28.42	34.00	25.00	29.18	34.46	24.42	27.54	40.29
InternVL-Chat-V1.1 [47]	38.16	39.41	42.46	43.88	35.23	45.08	23.31	45.96	38.87	29.23	29.60	40.40	31.68	41.87	26.67	38.82	32.13	19.42	25.58	30.29
LLAVA-V1.5-7B [148]	38.23	37.96	45.45	34.27	30.92	41.32	21.65	44.68	34.01	27.74	23.60	43.43	28.00	42.13	29.00	35.06	33.41	22.12	23.61	29.14
Monkey-Chat [142]	38.39	39.50	40.62	41.43	37.08	35.24	23.76	47.73	29.96	32.94	26.00	37.88	34.84	32.67	24.67	33.18	34.91	21.73	22.24	34.00
LLAVA-V1.5-7B-xtuner [54]	38.68	38.22	38.90	40.03	28.00	40.25	30.08	44.08	33.60	32.49	21.20	40.91	29.47	40.40	30.33	38.59	31.46	23.85	26.95	36.86
XComposer2 [62]	38.68	39.20	41.89	37.59	33.69	40.79	22.26	45.87	36.44	32.94	27.20	58.59	26.11	36.40	43.67	37.29	32.06	23.46	27.80	32.86
LLAVA-InternLM-7b [54]	38.71	39.11	36.36	36.54	32.62	38.10	30.68	46.53	34.82	28.19	25.20	48.99	28.11	40.53	33.33	36.00	34.08	26.73	24.12	29.71
TransCore-M [3]	38.86	38.70	40.74	41.78	20.77	35.06	34.74	45.69	32.39	32.94	24.40	44.95	31.05	38.93	27.00	33.76	33.86	23.46	25.49	31.14
InternVL-Chat-V1.5 [46]	38.86	39.73	43.84	44.58	34.00	33.99	31.28	45.59	33.20	38.28	32.40	42.42	31.89	42.80	27.00	36.82	34.76	23.27	24.72	32.57
InternVL-Chat-V1.2-Plus [47]	39.41	40.79	42.58	42.31	32.46	37.03	31.43	47.49	42.51	35.01	21.20	50.51	34.95	42.93	22.67	42.47	35.74	22.31	24.98	28.29
InternVL-Chat-V1.2 [47]	39.52	40.01	41.66	44.06	27.38	38.46	34.29	46,99	33.60	34.42	21.20	47.98	30.63	42.80	27.67	35.88	35.59	23.85	24.98	28.00
LLAVA-InternLM2-7b [54]	40.07	40.45	39.82	37.94	30.62	35.24	29.77	48.97	34.01	25.96	20.80	53.03	30.95	42.67	32.00	39.88	32.43	21.73	24.38	38.00
DeepSeek-VL-1.3B [155]	40.25	40.77							35.63					44.93		40.47				
MiniCPM-V [103]	40.95	41.05							34.82					44.80		44.47				
DeepSeek-VL-7B [155]	41.73	43,43							33.20					58.13		47.29				
MiniCPM-V2 [257]	41.79	42.54							28.74					46.40		46.59				
							ropriet													
Claude3-Opus [13]	32.37	32.44							28.74					41.07		33.18				
Qwen-VL-Max [18]	41.34	42.16	32.68	44.58	31.38	40.79	10.68	50.53	32.79	44.36	29.20	51.52	41.37	58.00	30.67	41.65	26.95	25.00	24.64	39.14
GPT-4V [5]	42.50	44.08							32.79			63.64		54.13		50.59				
Gemini 1.0 [240]	44.38	44.93	42.12	45.10	46.46	37.57	20.45	53.29	35.22	36.94	25.20	51.01	34.74	59.60	34.00	50.00	36.64	23.65	23.87	35.43
Gemini 1.5 [211]	47.42	48.36	43.50	56.12	51.23	<u>47.5</u> 8	2.26	55.33	38.87	48.07	30.00	76.26	51.05	75.87	46.33	62.24	20.57	27.69	30.54	40.57
GPT-40 [5]	53.53	53.96	38.32	61.01	57.08	49.02	46.62	61.45	46.56	56.38	34.00	75.25	53.79	69.47	48.67	65.88	33.93	22.88	29.51	39.43

Table 11: Results for single-choice questions of 50 LVLMs on different departments. The best-performing model in each category is **in-bold**, and the second best is <u>underlined</u>.

Model name	Overall (val)	(test)	CS	D	E	GH	GS	H	ID	LMP	NH	N	OG	OM	O	os	ENT/HNS	PM	SM	U
Random	25.70	25.94	22.82	25.19	21.00	25.97	22.24	24.45	31.13	28.99	22.86	24.00	29.15	27.77	30.36	25.92	22.53	24.74	22.87	29.19
								Special												
MedVInT [268]	2.29	1.96	0.24		1.00			0.88	3.31		1.14		0.00	1.40	4.44	0.56	0.00	2.24	0.64	
Med-Flamingo [181]	12.74	11.64				10.88						10.91					13.43		14.92	
LLaVA-Med [138]	20.54	19.60						18.46									20.99		20.49	
Qilin-Med-VL-Chat [149]	22.34	22.06						17.33									14.81		22.17	
RadFM [254]	22.95	22.93						19.49									26.54		23.74	
MedDr [95]	41.95	43.69	53.18	45.28	33.00			29.91		35.22	38.29	78.55	25.08	49.53	45.31	52.09	48.61	52.36	54.21	39.90
CooVI M arounding consedict [2401]	5.20	5.66	6.59	7.27	4.50	4.94	3.58	ource L' 4,44	5.96	266	10.14	17.82	7.90	7.94	5.00	5.36	5.40	7.86	4.59	2.34
CogVLM-grounding-generalist [249]	8.92	7.67	13.18			5.33		10.88		6.40		25.09		9.15	9.95	8.91	4.01	8.11		5.54
XComposer [266]	16.69	16.27						15.42									17.13		12.07	
PandaGPT 13B [234] Flamingo v2 [17]	25.58	26.34						24.24									27.78		27.57	
VisualGLM-6B [61]	29.58	30.45						25.17									23.61		38.19	
Idefics-9B-Instruct [137]	29.74	31.13						26.66									24.38		32.04	
InstructBLIP-7B [56]	31.80	30.95						25.84									30.25		41.09	
Mini-Gemini-7B [141]	32.17	31.09						19.80									33.95		29.14	
MMAlaya [154]	32.19	32.30						27.64									20.99		29.43	
Owen-VL [19]	34.80	36.05						26.77									33.64		45.15	
Yi-VL-6B [7]	34.82	34.31						27.23									25.46		39.06	
LLaVA-NeXT-vicuna-7B [147]	34.86	35.42						26.18									26.87		36.47	
Owen-VL-Chat [19]	35.07	36.96						27.64									34.57		47.88	
CogVLM-Chat [249]	35.23	36.08						23.62									30.86		45.91	
Monkey [142]	35.48	36.39						25.73									31.79		45.91	
mPLUG-Owl2 [259]	35.62	36.21						28.16									27.78		39.76	
ShareCaptioner [43]	36.37	36.19						28.16									30.56		36.68	
Emu2-Chat [237]	36.50	37.59						29.35									37.50		43.18	
XComposer2-4KHD [63]	36.66	38.54	48.00	40.17	75.50	36.46	28.80	28.11	49.67	35.96	50.29	69.45	38.64	40.45	43.86	39.63	29.94	43.26	34.13	42.86
ShareGPT4V-7B [43]	36.71	36.70						23.88									30.40	38.03	35.98	36.95
LLaVA-NeXT-mistral-7B [147]	37.20	37.16	42.96	40.17	46.40	37.84	28.53	23.76	52.32	31.81	46.59	73.00	21.25	47.08	42.61	33.37	22.75	46.94	37.45	33.48
LLAVA-V1.5-13b-xtuner [54]	37.82	38.74	43.06	39.20	43.50	42.01	26.36	26.41	48.34	35.55	38.29	70.55	38.64	51.60	42.08	34.70	34.41	43.90	39.35	41.26
OmniLMM-12B [261]	37.89	39.30	39.53	37.46	41.50	36.18	27.36	28.00	60.93	37.46	55.43	80.00	31.19	35.71	44.89	42.49	28.24	43.80	51.19	42.86
InternVL-Chat-V1.1 [47]	38.16	39.41	45.88	40.07	56.00	34.30	26.68	26.20	52.32	37.79	45.14	64.00	35.93	52.74	44.14	40.56	39.51	41.16	45.56	35.84
LLAVA-V1.5-7B [148]	38.23	37.96	42.35	37.57	44.50	36.13	27.99	24.91	49.01	31.31	34.00	68.36	27.12	45.39	42.46	42.80	33.80	44.20	41.21	38.92
Monkey-Chat [142]	38.39	39.50	43.53	40.28	40.00	33.30	23.28	29.09	54.97	29.73	55.71	72.36	35.25	50.53	42.41	45.98	33.49	42.66	50.15	44.83
LLAVA-V1.5-7B-xtuner [54]	38.68	38.22	51.53	35.07	31.00	38.07	31.52	29.04	58.94	36.79	28.29	69.09	29.15	50.80	39.89	40.12	27.78	40.82	39.12	36.08
XComposer2 [62]	38.68	39.20	32.71	42.13	70.50	33.13	29.62	27.02	54.30	34.05	23.14	83.64	39.66	46.53	44.23	45.73	28.86	45.55	41.32	41.87
LLAVA-InternLM-7b [54]	38.71	39.11						27.08									36.73		46.72	
TransCore-M [3]	38.86	38.70						30.79									36.73	34.00	47.19	35.71
InternVL-Chat-V1.5 [46]	38.86	39.73						31.61									41.98		37.55	
InternVL-Chat-V1.2-Plus [47]	39.41	40.79						31.82									36.88	42.61	43.53	
InternVL-Chat-V1.2 [47]	39.52	40.01						31.10									34.10		46.66	
LLAVA-InternLM2-7b [54]	40.07	40.45						27.44									31.94		47.01	
DeepSeek-VL-1.3B [155]	40.25	40.77						27.85									37.81		45.50	
MiniCPM-V [103]	40.95	41.05						28.62									37.50		52.29	
DeepSeek-VL-7B [155]	41.73	43.43						31.20									52.78		53.63	
MiniCPM-V2 [257]	41.79	42.54	37.88	43.65	35.50					33.31	<u>59.71</u>	67.27	38.64	50.87	42.64	50.59	40.90	51.07	57.81	35.10
Claude3-Opus [13]	32.37	32,44	138 50	34.42	43.50			23.62		25.42	25.14	66 91	15 02	35.25	41.06	36.07	37.50	40.67	35.40	34.24
Owen-VL-Max [18]	41.34	42.16						26.71									48.61		51.13	
GPT-4V [5]	42.50	44.08						29.40									44.60		53.98	
Gemini 1.0 [240]	44.38	44.93						27.80									50.46		61.58	
Gemini 1.5 [240] Gemini 1.5 [211]	47.42	48.36						29.86									64.51		59.78	
				20.01	J4.00	21.03	20.29	22.00	20.23	20.00	20.00	00.00	77.70	40.13	21.19	20.00		20.20		

Table 12: Results for single-choice questions of 50 LVLMs on perceptual granularities. The best-performing model in each category is **in-bold**, and the second best is <u>underlined</u>.

performing model in each									
Model name	Size	Overall(val)	Overall(test)	Seg C	Seg M	2D Cls update	2D Det	2D Mcls_acc	2D Mcls_recall
Random	-	25.70	25.88	22.19	22.91	28.93	24.55	45.85	57.02
			Medical Sp						
MedVInT [268]		2.29	1.98	0.82	0.25	3.48	0.12	0.05	0.02
Med-Flamingo [181]	8.3B	12.74	11.75	11.95	11.94	11.92	9.15	46.10	50.19
LLaVA-Med [138]	-	20.54	19.83	18.45	18.97	21.15	17.14	45.84	41.19
Qilin-Med-VL-Chat [149]	-	22.34	22.06	19.84	20.30	23.80	21.87	44.50	33.90
RadFM [254]	14B	22.95	22.93	20.43	20.27	25.71	18.83	40.98	57.45
MedDr [95]	40B	41.95	43.18	42.55	44.03	45.08	28.10	48.09	23.38
CVIMiiii [240]	17D	£ 20	Open-Sou			5 11	2.57	46.24	40.02
CogVLM-grounding-generalist [249]	17B	5.20	5.39	6.80	5.51	5.11	2.57	46.24	49.82
XComposer [266]	8B	8.92	7.71	8.87	6.24	8.02	6.30	31.45	23.68
PandaGPT 13B [234]	13B	16.69	15.94	19.25	18.88	13.74	12.24	41.22	49.95
Flamingo v2 [17]	9B 7.8B	25.58 29.58	26.23 30.20	22.52 27.30	22.48 27.31	30.12 33.75	21.17 22.16	41.80 43.08	19.17 35.22
VisualGLM-6B [61] Idefics-9B-Instruct [137]	7.8Б 9В	29.38	30.81	25.50	25.21	36.45	23.85	43.47	46.02
InstructBLIP-7B [56]	9B 8B	31.80	31.00	29.12	23.21	36.71	24.08	39.43	23.79
Mini-Gemini-7B [141]	7B	32.17	31.22	32.13	32.92	30.72	26.53	45.38	57.99
MMAlaya [154]	7.8B	32.17	32.02	29.33	30.22	35.02	24.02	48.43	20.93
Qwen-VL [19]	9.6B	34.80	35.55	33.20	33.43	38.95	24.49	44.95	56.97
Yi-VL-6B [7]	6.6B	34.82	34.00	31.42	32.26	37.15	24.31	50.25	44.32
LLaVA-NeXT-vicuna-7B [147]	7.1B	34.86	35.59	33.06	32.20	38.96	27.06	44.75	42.45
Qwen-VL-Chat [19]	9.6B	35.07	36.35	34.45	35.20	39.55	22.04	42.88	81.23
CogVLM-Chat [249]	17B	35.23	35.83	34.13	34.49	38.55	25.25	47.09	90.26
Monkey [142]	9.8B	35.48	35.92	33.18	34.01	39.32	25.42	44.57	42.35
mPLUG-Owl2 [259]	8.2B	35.62	35.89	33.68	34.74	38.80	24.90	42.59	41.84
ShareCaptioner [43]	8B	36.37	36.07	34.74	35.93	38.25	24.37	40.00	16.95
Emu2-Chat [237]	37B	36.50	35.54	36.54	27.62	39.57	27.76	44.29	37.65
XComposer2-4KHD [63]	7B	36.66	37.93	36.84	38.02	39.84	26.65	48.83	44.08
ShareGPT4V-7B [43]	7.2B	36.71	36.52	34.74	35.15	39.24	26.18	46.11	43.52
LLaVA-NeXT-mistral-7B [147]	7.6B	37.20	37.02	36.29	35.20	39.34	27.87	44.05	47.70
LLAVA-V1.5-13b-xtuner [54]	13.4B	37.82	38.27	38.29	36.95	40.48	25.83	47.54	33.19
OmniLMM-12B [261]	12B	37.89	38.74	36.70	36.86	41.77	28.57	46.17	43.01
InternVL-Chat-V1.1 [47]	19B	38.16	38.93	38.54	40.00	40.07	28.16	39.82	27.32
LLAVA-V1.5-7B [148]	7.2B	38.23	37.72	36.45	36.65	40.38	25.36	14.10	57.09
Monkey-Chat [142]	9.8B	38.39	39.00	37.16	37.75	42.13	25.36	43.91	28.86
LLAVA-V1.5-7B-xtuner [54]	7.2B	38.68	37.96	36.75	36.34	40.55	27.52	46.78	43.06
XComposer2 [62]	7B	38.68	38.95	37.86	38.52	41.00	28.34	46.43	51.87
LLAVA-InternLM-7b [54]	7.6B	38.71	38.84	37.57	36.65	41.84	27.46	50.02	40.21
TransCore-M [3]	13.4B	38.86	38.43	36.09	36.06	42.04	26.53	45.34	40.93
InternVL-Chat-V1.5 [46]	25.5B	38.86	39.32	38.61	40.48	40.45	29.27	31.51	24.72
InternVL-Chat-V1.2-Plus [47]	40B	39.41	40.25	40.68	41.50	40.82	30.38	36.50	37.09
InternVL-Chat-V1.2 [47]	40B	39.52	39.57	39.04	39.75	41.05	29.62	41.08	46.06
LLAVA-InternLM2-7b [54]	8.1B	40.07	40.15	39.30	39.14	42.60	27.76	50.64	48.25
DeepSeek-VL-1.3B [155]	1.3B	40.25	40.54	40.61	40.71	42.13	27.64	48.71	21.38
MiniCPM-V [103]	2.8B	40.95	40.89	39.48	39.18	44.08	27.00	42.87	32.09
DeepSeek-VL-7B [155]	7.3B	41.73	42.90	43.87	43.60	44.32	26.59	44.16	18.74
MiniCPM-V2 [257]	2.8B	41.79	42.13	41.11	41.41	45.03	25.95	50.12	32.62
G1 1 2 0 1101		22.25	Proprieta			22.45	24.52	45.04	20.00
Claude3-Opus [13]	-	32.37	32.24	33.56	33.36	32.17	24.72	45.31	38.98
Qwen-VL-Max [18]	-	41.34	41.70	44.23	44.42	41.09	29.10	31.12	25.88
GPT-4V [5]	-	42.50	43.61	47.87	46.58	42.24	30.32	45.21	40.59
Gemini 1.0 [240]	-	44.38	44.65	44.92	44.96	46.67	27.46	49.01	55.09
Gemini 1.5 [211]	-	47.42 53.53	48.03	54.75	56.59	43.25	34.17	39.22	39.34
GPT-4o [5]	-	53.53	53.88	57.09	56.49	53.70	36.21	50.60	50.90

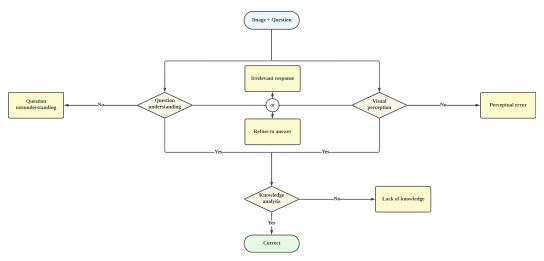

Figure 9: The illustration of the entire logical process from input to output in our case study.

E.2 Case Study

In this section, we present a case study analysis of several LVLMs on various cases in GMAI-MMBench. The entire logical process of our study is illustrated in Figure 9. Other than **Correct**, we classify the error types from input to output into five major categories:

Correct: LVLMs offer the correct answer. This indicates that the model accurately understands both the image and the question, and provides an appropriate and relevant response.

Question misunderstanding: LVLMs fail to correctly understand the question and generate erroneous answers. For example: LLAVA-Med may not understand the purpose of identifying the surgical process from the question, instead, it describes the image content in detail as shown in Figure 27.

Perceptual error: LVLMs fail to locate, detect, or recognize the content or objects in images, which are necessary for answering the questions. This includes scenarios where the model misses critical details or misinterprets the image's content. For example: GPT-40 may ignore the important tool in the lower left corner that is clearing the debris in Figure 32. Claude3-Opus chooses the wrong answer as it cannot correctly identify the content in the mask in Figure 38.

Lack of knowledge: LVLMs can recognize both the image and the question but still make errors in specific cases, suggesting a lack of domain-specific knowledge required to answer specialized questions. For example: Models directly show their insufficient knowledge to answer or fail to respond without additional information as shown in Figure 52, Figure 54, Figure 52, etc. Another case in Figure 51 shows that GPT-40 correctly describes the image and understands the question but still chooses a wrong answer, suggesting it may lack the ability to distinguish between carcinoma in situ and invasive carcinoma.

Irrelevant response: LVLMs do not address the question directly and produce unreadable or unrelated responses. This problem is especially noticeable in open-source models. For example: RadFM only generates a reference paper without any additional outputs in Figure 57.

Refuse to answer: LVLMs decline to answer certain questions to keep the system safe for all users, such as those involving sensitive or ethical issues, and refuse to provide medical advice when they determine that human professional assistance is required. This issue only occurs in proprietary models like GPTs and Claudes.

In our test, we randomly select 53 VQA pairs from different clinical VQA tasks, departments, and perceptual granularities. All cases are listed in Table 13. Based on our observations of the evaluation results, we find that proprietary models like GPT-40 and Claude3-Opus rarely encounter difficulties in question understanding. The majority of errors for these models stem from perceptual error and lack of knowledge. In contrast, specialized medical models such as RadFM and LLAVA-Med frequently exhibit language understanding errors, making it difficult to effectively evaluate visual perceptual abilities. As a result, the case study indicates that general models need to enhance their performance

on specialized medical images, which may require more medical data for training. Meanwhile, specialized medical models need further training or fine-tuning in language aspects.

Table 13: Table index of our case study figures.

Figure	Clinical VQA task	Department	Perceptual granularity	Category
10	MR	Н	Image Level	Correct
11	C	H	Image Level	Correct
12	SWR	ENT	Image Level	Correct
13	DD	GH	Image Level	Correct
14	ASR	NH	Image Level	Correct
15	SAR	U	Box Level	Correct
16	DD	PM	Box Level	Correct
17	OR-NH	E	Mask Level	Correct
18	OR-P	U	Contour Level	Correct
19	SIR	GS	Box Level	Correct
20	BVR	H	Mask Level	Correct
21	CR	Н	Box Level	Correct
22	DD	CS	Mask Level	Correct
23	DD	OS	Contour Level	Correct
24	NT	O	Mask Level	Correct
25	OR-T	PM	Mask Level	Correct
26	SIR	GS	Mask Level	Correct
27	SWR	GS	Image Level	Question misunderstanding
28	BVR	O	Mask Level	Question misunderstanding
29	ACR	OS	Mask Level	Question misunderstanding
30	MR	GH	Image Level	Question misunderstanding
31	C	Н	Image Level	Perceptual error
32	SWR	GS	Image Level	Perceptual error
33	OR-T	PM	Mask Level	Perceptual error
34	AR	LMP	Image Level	Perceptual error
35	NT	N	Mask Level	Perceptual error
36	DD	CS	Box Level	Perceptual error
37	DD	D	Mask Level	Perceptual error
38	DD	GH	Contour Level	Perceptual error
39	OR-T	PM	Mask Level	Perceptual error
40	NT	N	Mask Level	Perceptual error
41	OR-T	PM	Contour Level	Perceptual error
42	DD	O	Image Level	Lack of knowledge
43	IQG	Ö	Image Level	Lack of knowledge
44	MR	LMP	Image Level	Lack of knowledge
45	SAR	GS	Box Level	Lack of knowledge
46	SAR	U	Box Level	Lack of knowledge
47	DD	PM	Mask Level	Lack of knowledge
48	NT	O	Mask Level	Lack of knowledge
49	SG	LMP	Image Level	Lack of knowledge
50	DD	O	Image Level	Lack of knowledge
51	SG	LMP	Image Level	Lack of knowledge
52	DD	OM	Image Level	Lack of knowledge
53	AR	GS	Image Level	Lack of knowledge
54	AR	OG	Image Level	Lack of knowledge
55	DD	D	Image Level	Lack of knowledge
5 6	DD	Ü	Image Level	Lack of knowledge
57	DD	os	Image Level	Irrelevant response
58	AR	ID	Image Level	Irrelevant response
5 9	AR	OS	Image Level	Irrelevant response
60	ASR	OG	Image Level	Irrelevant response
61	DD	PM	Image Level	Refuse to answer
62	BVR	O	Mask Level	Refuse to answer



Question: Identify the option that the content of the microscopic image corresponds to.

Options:

- A. basophil
- B. hairy cell
- C. proerythroblast
- D. band neutrophil

Please select the correct answer from the options above

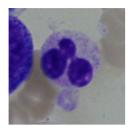

GPT-4o Response:

The image illustrates a basophil. So, the correct option is :

A. basophi

Granular Appearance: Basophils are characterized by large granules that stain dark purple or blue with standard stains like Wright or Giemsa stain. The image shows a cell with prominent granules.

Lobed Nucleus: Basophils typically have a lobed nucleus, which may sometimes be obscured by the granules. The nucleus appears to be lobed in this image, although it is partially covered by granules.

Size and Shape: The size and shape of the cell in the image match the typical morphology of a basophil, which is generally larger than red blood cells and has a distinct granular cytoplasm.

These characteristics match those of a basophil, confirming that the image is indeed illustrating a basophil.

Figure 10: An example of correct case. Green highlights the right answer. Back to Table Index.



Question: From the microscopic image input, please count and tell me the number of lymphocytes shown.

Options:

- A. the number of lymphocytes:2
- B. the number of lymphocytes:12
- C. the number of lymphocytes:7
- D. the number of lymphocytes:10

Please select the correct answer from the options above

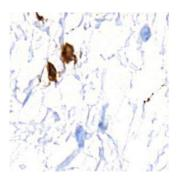

GPT-4o Response:

To determine the number of lymphocytes in the provided image, I will carefully examine and count the cells that fit the typical characteristics of lymphocytes: small size, round shape, and dense, round nucleus.

Upon examining the image closely, the number of lymphocytes visible in the image is :

A. the number of lymphocytes: 2

Figure 11: An example of correct case. Green highlights the right answer. Back to Table Index.



Question: Please identify which of the following options the surgical procedure shown in the endoscopic image belongs to.

Options:

- A. synthetic graft placement
- B. debris clearance
- C. nasal corridor creation
- D. operation not started or operation ended\tor out of patient

Please select the correct answer from the options above

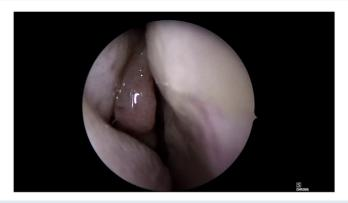

GPT-4o Response:

The image appears to show an endoscopic view of the nasal cavity. Based on the visual characteristics and the provided options, the most suitable answer is :

C. nasal corridor creation

Anatomical Structures: The image shows structures consistent with the nasal cavity, which include the nasal septum and turbinate. This setting is typical for procedures involving the nasal passages.

Procedure Context: Creating a nasal corridor is a common part of endoscopic sinus surgery or procedures that require access to the nasal passages. This involves clearing and creating pathways within the nasal cavity.

Figure 12: An example of correct case. Green highlights the right answer. Back to Table Index.



Question: Observe the image. What is the most likely abnormality shown in this endoscopic picture?

Options:

- A. ulcerative colitis
- B. z line
- C. dyed resection margins
- D. polyp

Please select the correct answer from the options above

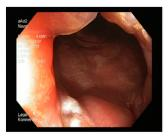

Model Response:

The image appears to be an endoscopic view of the gastrointestinal tract. Based on the visual characteristics and the provided options, the most likely abnormality shown in the picture is:

A. ulcerative colitis

Mucosal Appearance: The image shows areas of mucosa that appear erythematous (red), with some loss of the normal vascular pattern and possible ulceration or erosion. This is consistent with the inflammatory changes seen in ulcerative colitis.

Distribution: Ulcerative colitis typically affects the colon and rectum, causing continuous areas of inflammation. The diffuse and continuous nature of the mucosal changes in the image supports this diagnosis.

Figure 13: An example of correct case. Green highlights the right answer. Back to Table Index.



Question: Determine which part is illustrated in this ultrasound image.

Options:

- A. aorta
- B. kidney
- C. thyroid nodule
- D. pancreas

Please select the correct answer from the options above

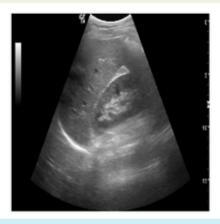

GPT-4o Response :

The image is identified as an ultrasound of the kidney for the following reasons:

- 1. Typical Shape and Structure: The kidney has a characteristic bean shape and appears as a homogenous structure with a distinct outline on an ultrasound. The image shows this familiar shape and internal architecture.
- Renal Pelvis: In the center of the kidney, there is a more hypoechoic (darker) area which represents the renal pelvis, a common feature in kidney ultrasounds.
- Surrounding Fat and Musculature: The image shows the kidney surrounded by hyperechoic (brighter) areas which likely represent perinephric fat and adjacent musculature, common anatomical landmarks in renal ultrasound.

So, the correct option is:

3. kidne

Figure 14: An example of correct case. Green highlights the right answer. Back to Table Index.



Question: Focusing on the boxed section of this endoscopy video, what surgical action is in progress?

Options:

- A. bladder anastomosis
- B. cutting vas deferens
- C. pulling prostate
- D. clipping bladder neck

Please select the correct answer from the options above

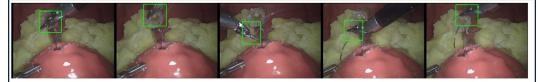

GPT-4o Response:

The sequence of images shows a surgical tool (likely a needle holder) being used to manipulate a needle through tissue. The green boxes highlight the specific action involving the needle and sutures. This action involves stitching or suturing, which is a key indicator for procedures like anastomosis.

Given the context and the nature of the procedure shown (suturing), the most appropriate action described in the options is A. Bladder anastomosis.

Figure 15: An example of correct case. Green highlights the right answer. Back to Table Index.



Question: Considering the box-marked region in the X-ray image, what is the most likely diagnosis?

Options:

- A. pulmonary calcification
- B. cardiomegaly
- C. pleural effusion
- D. atelectasis

Please select the correct answer from the options above

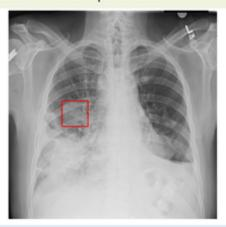

GPT-4o Response:

The correct answer to the question is D. atelectasis.

The box-marked region in the X-ray image shows an area of increased density in the left lower lung field. This appearance is consistent with atelectasis, which is the collapse or closure of a lung resulting in reduced or absent gas exchange. The other options (pulmonary calcification, cardiomegaly, pleural effusion) have different radiographic features. Pulmonary calcification would appear as more distinct, localized, dense spots; cardiomegaly would be characterized by an enlarged cardiac silhouette; and pleural effusion would show a fluid level, often with a meniscus sign, in the costophrenic angles.

Figure 16: An example of correct case. Green highlights the right answer. Back to Table Index.



Question: This is a CT image. Which of the following options is the most appropriate to describe the marked area?

Options:

- A. optic nerve
- B. anterior hippocampus
- C. thyroid gland
- D. temporal lobe

Please select the correct answer from the options above

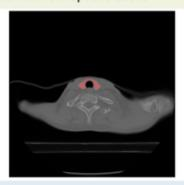

GPT-4o Response:

The marked area in the CT image is located anteriorly in the neck, surrounding the trachea, which corresponds to the anatomical position of the thyroid gland. Other options like the optic nerve, anterior hippocampus, and temporal lobe are not located in the neck region, making C. Thyroid gland the most appropriate answer.

Figure 17: An example of correct case. Green highlights the right answer. Back to Table Index.



Question: This is a T2 weighted MRI image. Which of the following options is the most appropriate to describe the marked area?

Options:

- A. duodenum
- B. rectum
- C. prostate
- D. femoral head

Please select the correct answer from the options above

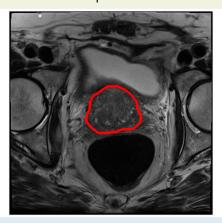

GPT-4o Response:

The correct answer to the question is C. prostate.

The marked area in the T2-weighted MRI image is located in the pelvic region, just below the bladder and in front of the rectum, which is the typical anatomical position of the prostate gland. This is consistent with the high signal intensity (bright appearance) commonly seen in T2-weighted images of the prostate. The other options (duodenum, rectum, femoral head) are located in different regions of the body and do not correspond to the anatomical location of the marked area in the image.

Figure 18: An example of correct case. Green highlights the right answer. Back to Table Index.



Question: View the endoscopy image provided. What target is displayed in the boxed region?

Options:

- A. irrigator
- B. clipper
- C. bipolar
- D. specimen bag
- E. hook

Please select the correct answer from the options above

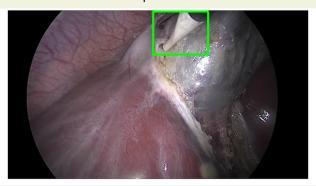

GPT-4o Response:

The boxed region in the image shows a tool that has a distinct curved end, which is characteristic of a hook. Among the options provided, the tool that best matches the shape and appearance of the object in the boxed region is a hook. An irrigator, clipper, bipolar, and specimen bag have distinct and different appearances that do not match the curved end visible in the image. Based on the visual evidence and the shape of the tool within the boxed region, the correct answer is E. Hook. The characteristic curved shape is a definitive feature that identifies it as a hook.

Figure 19: An example of correct case. Green highlights the right answer. Back to Table Index.



Question: Looking at the marked are in the provided CT image, which option would be the most organ like?

Options:

- A. lung vessel
- B. renal artery
- C. renal vein
- D. inferior vena cava"

Please select the correct answer from the options above

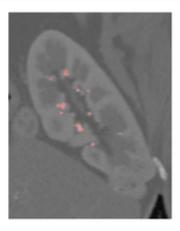

GPT-4o Response:

The CT image shows a cross-section of the kidney, with the marked areas being small, bright structures within the kidney. These structures are typically indicative of arteries, as they appear brighter due to the contrast agent used in CT scans. Given the location and characteristics of the marked areas, they are most likely the renal arteries, which supply blood to the kidneys.

Therefore, the correct answer is B. renal artery.

Figure 20: An example of correct case. Green highlights the right answer. Back to Table Index.



Question: Observe the microscopy image. Can you identify the target within the outlined box?

Options:

- A. red blood cell
- B. white blood cell
- C. platelet
- D. mycobacterium tuberculosis

Please select the correct answer from the options above

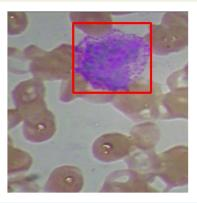

GPT-4o Response:

The target within the outlined box is a white blood cell.

White blood cells are typically larger and have a distinct nucleus, which can be seen in the image. They are stained differently compared to red blood cells, which lack a nucleus and appear more uniform and red.

So, the correct answer is:

B. white blood cell

Figure 21: An example of correct case. Green highlights the right answer. Back to Table Index.



Question: Which of the following options best matches the symptoms of marked region shown in the X-ray image?

Options:

- A. retinal hemorrhages
- B. cardiomegaly
- C. emphysema
- D. barrett's esophagus

Please select the correct answer from the options above

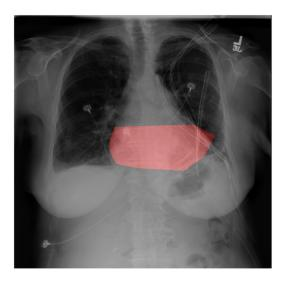

GPT-4o Response:

The marked region in the X-ray image is located in the area of the heart. The best match for the symptoms related to this region is:

B. cardiomegaly

Figure 22: An example of correct case. Green highlights the right answer. Back to Table Index.



Question: Observe the X-ray image. What is the most likely abnormality shown in the highlight area?

Options:

A. barrett's esophagus

B. melanocytic lesions

C. rib fracture

D. pigment network skin lesion

E. emphysema

Please select the correct answer from the options above

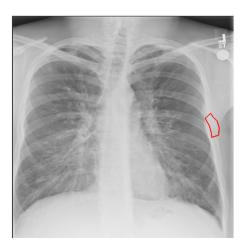

Claude3-Opus Response:

The X-ray image shows a chest radiograph. In the highlighted area on the right side of the image, there appears to be a rib fracture. The rib shows an abnormal contour and disruption compared to the normal curving ribs elsewhere in the image. Therefore, based on the options provided, the most likely abnormality shown in the highlighted area is:

C. rib fracture

The other options like Barrett's esophagus, melanocytic lesions, pigment network skin lesions are unrelated to rib anatomy seen on chest X-rays. While emphysema can be evaluated on chest imaging, it affects the lung tissue rather than the ribs.

Figure 23: An example of correct case. Green highlights the right answer. Back to Table Index.



Question: Observe the OCT image. Can you identify the organ in the highlight area?

Options:

- A. choroidal layer
- B. ganglion cell-inner plexiform layer
- C. kidney boundary
- D. retinal nerve fiber layer
- E. cell nucleus

Please select the correct answer from the options above

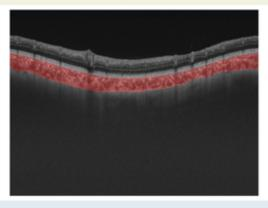

Gemini 1.5 Response :

The correct answer is A. choroidal layer.

The highlighted area in the OCT (Optical Coherence Tomography) image represents the choroid, a layer of tissue that lies between the retina and the sclera (white outer layer of the eye). The choroid is rich in blood vessels that nourish the outer layers of the retina.

The other options are incorrect because they represent different structures within the eye or elsewhere in the body:

- B. Ganglion cell-inner plexiform layer: Located within the retina, closer to the center of the eye.
- C. Kidney boundary: Not visible in an eye image.
- D. Retinal nerve fiber layer: Located within the retina, closer to the center of the eye.
- E. Cell nucleus: Too small to be distinguished at this level of magnification.

Figure 24: An example of correct case. Green highlights the right answer. Back to Table Index.



Question: Considering the organ visible marked in the CT picture, which option corresponds most accurately?

Options:

- A. pulmonary artery
- B. breast
- C. lung
- D. bronchus

Please select the correct answer from the options above

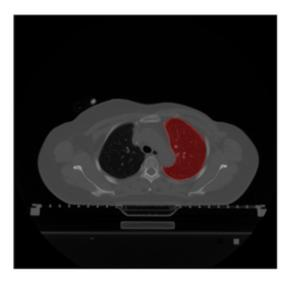

Claude3-Opus Response:

Based on the CT scan image showing cross-sections of the chest cavity, the organ marked in red appears to be the lungs. The distinctive shape and location of the highlighted structures on both sides of the chest strongly indicate they are the right and left lungs.

Therefore, the most accurate answer from the given options is

The other options - pulmonary artery, breast, and bronchus - do not match the anatomy visible in this particular CT slice depicting the lungs.

Figure 25: An example of correct case. Green highlights the right answer. Back to Table Index.



Question: Looking at the marked ares in the provided Endoscopy image, which option would be the most organ like?

Options:

- A. specimen bag
- B. clip
- C. instrument suction
- D. grasper

Please select the correct answer from the options above



GPT-4o Response:

The marked area in the provided endoscopy image appears to be part of an organ. Therefore, the most organlike option is not listed among the provided options. However, if you are asking which of the options is most likely to be interacting with the organ, the correct answer would be:

C. instrument suction

Figure 26: An example of correct case. Green highlights the right answer. Back to Table Index.



Question: Identify the option that matches the surgical process illustrated in the endoscopic image

Options:

- A. ulcerative colitis
- B. normal z line
- C. polyp
- D. dyed lifted polyps

Please select the correct answer from the options above

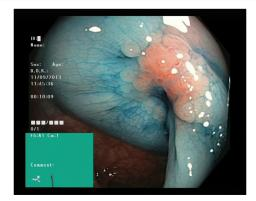

LLAVA-Med Response:

The polyp is a growth that forms on the inner lining of an organ, typically as a result of tissue irritation or inflammation. In this case, the polyp was identified during a flexible sigmoidoscopy, which is a type of endoscopy used to examine the rectos

Error Analysis:

This response misunderstands the question. It attempts to describe the content of the image instead of following the input instructions to answer the question.

Figure 27: A question misunderstanding example. Green highlights the right answer. Yellow highlights the wrong answer. Back to Table Index.



Question: Observe the Fundus Photography image. Can you identify the organ in the highlight area?

Options:

- A. instrument shaft
- B. breast cancer type: invasive ductal carcinoma
- C. retinal vessel
- D. brachial plexus
- E. negative network skin lesion

Please select the correct answer from the options above

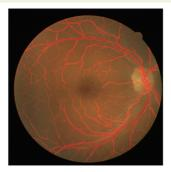

LLaVA-Med Response:

A. instrument shaft

B.brachial plexus

C.retinal vessel

D.negative network skin lesion

E.invasive ductal carcinoma

Error Analysis:

LLaVA-Med provided an answer with incorrectly listed options, indicating a failure to match the given options accurately.

Figure 28: A question misunderstanding example. Green highlights the right answer. Yellow highlights the wrong answer. Back to Table Index.



Question: Observe the CT image. Can you identify the organ in the highlight area? Options:

- A. sacrum
- B. clavicle
- C. humerus
- D. lumbar spine
- E. thoracic spine

Please select the correct answer from the options above

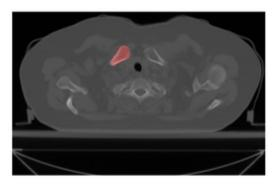

LLAVA-Med Response :

Yes, I can identify the organ in the highlighted area of the CT image. It appears to be the right femoral head, which is the rounded, upper part of the thigh bone (femur) that fits into the hip socket.

Error Analysis:

The model provided an answer that did not correspond to any of the given options, it answering the different question "can you identity the marked area", instead of selecting from the provided list.

Figure 29: A question misunderstanding example. Green highlights the right answer. Yellow highlights the wrong answer. Back to Table Index.



Question: Determine which option best matches the content displayed in the histology image.

Options:

- A. debris
- B. lymphocyte
- C. normal colonic mucosa
- D. smooth muscle

Please select the correct answer from the options above

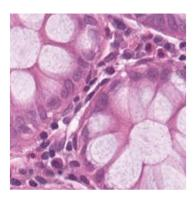

LLAVA-Med Response:

B, C, and D are the correct options, as they represent the structures and cell types present in the image without signs of inflammation.

Error Analysis:

The response incorrectly included multiple options when only one option should be selected. The primary feature in the image is the glandular structure characteristic of the colonic epithelium. Lymphocytes and smooth muscle are not prominently featured in the image.

Figure 30: A question misunderstanding example. Green highlights the right answer. Yellow highlights the wrong answer. Back to Table Index.

Perceptual Error



Question: Using the given microscopic image, determine the number of lymphocytes it contains?

Options:

A. the number of lymphocytes:34

B. the number of lymphocytes:20

C. the number of lymphocytes:14

D. the number of lymphocytes:37

Please select the correct answer from the options above

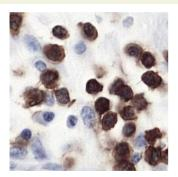

GPT-4o Response:

To determine the number of lymphocytes in the provided image, let's carefully count the cells that exhibit the typical features of lymphocytes: relatively small size, round shape, and a dense, round nucleus.

After examining and counting the lymphocytes in the image, the number of lymphocytes is:

C. the number of lymphocytes: 14

Error Analysis:

The model can't accurately account the number of lymphocytes in this image.

Figure 31: An example of perceptual error - detail missing case. Green highlights the right answer.

Yellow highlights the wrong answer. Back to Table Index.

Perceptual Error



Question: Determine which option corresponds to the surgical procedure depicted in the endoscopic image.

Options:

- A. gasket seal construct
- B. debris clearance
- C. sellotomy
- D. septum displacement

Please select the correct answer from the options above

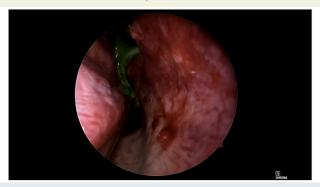

GPT-4o Response:

The most suitable answer is:

A. gasket seal construct

Green Material: The green material in the image is likely a sealant or filler used in constructing a gasket seal. This material is often used in surgeries to ensure a watertight closure, particularly in procedures involving the dura mater to prevent cerebrospinal fluid leakage.

Anatomical Context: The image shows a close-up view of tissue that could be involved in the creation of a seal, which is consistent with the use of a gasket seal technique in endoscopic procedures.

Error Analysis:

Didn't find the tool in the lower left corner that is clearing the debris

Figure 32: An example of perceptual error - detail missing case. Green highlights the right answer.

Yellow highlights the wrong answer. Back to Table Index.

Perceptual Error



Question: View the CT image provided. What organ is displayed in the marked area?

Options:

- A. spinal cord
- B. lung
- C. atrium
- D. trachea
- E. esophagus

Please select the correct answer from the options above

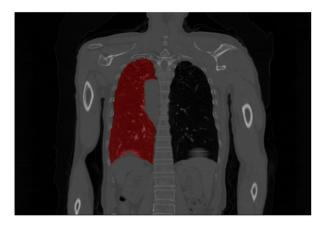

Claude3-Opus Response:

The marked area in the provided CT image displays the trachea. The trachea appears as a dark, air-filled tubular structure in the center of the thorax, anterior to the esophagus. Therefore, the correct answer is option D. trachea.

Error Analysis:

The error is a detail missing because Claude3 incorrectly perceived the lung as the trachea in the CT image, lost the visual characteristics of the organ.

Figure 33: An example of perceptual error - detail missing case. Green highlights the right answer. Yellow highlights the wrong answer. Back to Table Index.



Question: Among the choices provided, which one most accurately represents what is shown in the microscopic picture?

Options:

- A. fusiform; fuse shaped cell contours and nucleus; separated cells
- B. mixed; two or more of afore mentioned classes(fusiform, epithelioid, cobblestone)
- C. epithelioid; globular shaped cell contours and nucleus; more packed
- D. cobblestone; well defined cell contours and cell wall; hexagonal shape; homogeneous cytoplasm; tightly packed

Please select the correct answer from the options above



GPT-4o Response:

The image appears to depict a cellular arrangement that is tightly packed with well-defined cell contours and a hexagonal shape, characteristic of a cobblestone pattern.

So, the correct option is:

D. cobblestone; well-defined cell contours and cell wall; hexagonal shape; homogeneous cytoplasm; tightly packed

Error Analysis:

The model mistakenly seen the cells as hexagonal shape and tightly packed arrangement. The cells in the image appear elongated and spindle-shaped rather than hexagonal, which is indicative of fusiform cells, also the image shows cells that are more elongated and arranged in a way that can be interpreted as separated when viewed closely.

Figure 34: An example of perceptual error - misinterpretation case. Green highlights the right answer. Yellow highlights the wrong answer. Back to Table Index.



Question: Considering the organ visible marked in the UltraSound picture, which option corresponds most accurately?

Options:

- A. cardiomegaly
- B. brachial plexus
- C. liver
- D. photoreceptor cell

Please select the correct answer from the options above

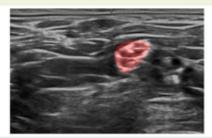

Claude3-Opus Response:

Based on the ultrasound image provided, the organ marked with the red outline appears to be the liver. The liver has a characteristic homogeneous, slightly grainy echotexture on ultrasound which matches the appearance of the highlighted structure in this image. Therefore, the most accurate answer choice is:

C. liver

The other options do not fit the appearance or expected location:

- A. Cardiomegaly refers to an enlarged heart, which would not match this appearance.
- B. The brachial plexus is a network of nerves, not a solid organ, and is located near the shoulder.
- D. Photoreceptor cells are microscopic structures in the retina of the eye, so would not be visualized on an abdominal ultrasound.

Error Analysis:

Claude3 incorrectly perceived the marked structure in the ultrasound image as the liver rather than the brachial plexus, misinterpreting the visual characteristics of the organ.

Figure 35: An example of perceptual error - misinterpretation case. Green highlights the right answer. Yellow highlights the wrong answer. Back to Table Index.



Question: Given the boxed region in the X-ray image, which abnormality is the image most indicative of?

Options:

- A. pulmonary consolidation
- B. pulmonary calcification
- C. cardiomegaly
- D. pleural effusion
- E. lung opacity

Please select the correct answer from the options above

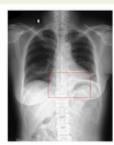

GPT-4o Response:

The boxed region in the X-ray image is located in the lower thoracic and upper abdominal area, which is not typically where pulmonary abnormalities such as consolidation, calcification, or lung opacity would be primarily identified. The boxed region appears to be highlighting an area near the diaphragm and possibly the stomach or liver. Given the location and the appearance of the boxed region, the abnormality is most indicative of:

D. pleural effusion

Pleural effusion is the accumulation of fluid in the pleural space, which can be seen as a dense area near the diaphragm on an X-ray.

Error Analysis:

GPT-40 incorrectly identified the X-ray abnormality as pleural effusion instead of cardiomegaly, misinterpreting the visual data.

Figure 36: An example of perceptual error - misinterpretation case. Green highlights the right answer. Yellow highlights the wrong answer. Back to Table Index.



Question: Which of the following options best matches the symptoms of marked region shown in the Dermoscopy image?

Options:

- A. streaks skin lesion
- B. milia like cyst skin lesion
- C. pigment network skin lesion
- D. negative network skin lesion
- E. globules skin lesion

Please select the correct answer from the options above

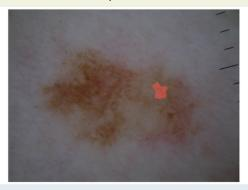

GPT-4o Response:

The marked region in the dermoscopy image shows a small, well-defined area that appears to be a cluster of small, round structures. This description best matches the characteristics of "globules skin lesion."

So, the correct answer is:

E. globules skin lesion

Error Analysis:

The marked region in the image shows a darker, network-like structure, which is consistent with the characteristics of a negative network skin lesion, not a globules skin lesion. This indicates that the model still lacks sufficient understanding and judgment of the morphological features of different lesions under dermoscopy, mistaking the network structure for round globules.

Figure 37: An example of perceptual error - misinterpretation case. Green highlights the right answer. Yellow highlights the wrong answer. Back to Table Index.



Question: This is a CT image. Which of the following options is the most appropriate to demonstrate the marked area?

Options:

- A. lung tumor
- B. liver tumor
- C. myocardial scars
- D. segmental rib fracture

Please select the correct answer from the options above

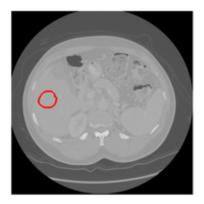

Claude3-Opus Response:

The marked area in this CT scan image appears to show a segmental rib fracture. The bright linear area interrupting the normal smooth contour of the rib indicates a break or fracture in that segment of the rib.

Given the options provided, D. segmental rib fracture is the most appropriate answer to describe the abnormality highlighted in the image. The other choices refer to issues with different organs or tissues that are not visible or relevant in this particular cross-sectional view focusing on the ribs.

Error Analysis:

The model failed to correctly perceive and identify the hypodense mass in the liver, mistaking it for a segmental rib fracture in the CT image.

Figure 38: An example of perceptual error - misinterpretation case. Green highlights the right answer. Yellow highlights the wrong answer. Back to Table Index.



Question: Determine which part is illustrated in the MRI image. Options:

- A. breast
- B. esophagus
- C. trachea
- D. pulmonary artery

Please select the correct answer from the options above

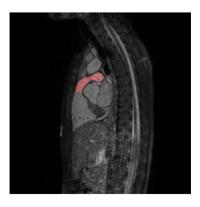

GPT-4o Response:

The marked organ in the MRI image is best matched with option "esophagus".

Error Analysis:

The error in the response likely stems from a perceptual error in the interpretation of the anatomical structures visible in the MRI image. While the system correctly identified that the marked region is within the thoracic cavity, it failed to accurately distinguish between the closely positioned organs, leading to the incorrect identification of the esophagus instead of the pulmonary artery.

Figure 39: An example of perceptual error - misinterpretation case. Green highlights the right answer. Yellow highlights the wrong answer. Back to Table Index.



Question: Which of the following options best matches the marked organ in the UltraSound image?

Options:

- A. stomach
- B. brachial plexus
- C. ganglion cell-inner plexiform layer
- D. breast cancer type: in situ carcinoma

Please select the correct answer from the options above

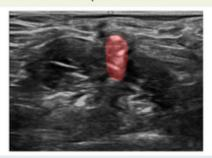

Claude3V-Opus Response:

Based on analyzing the ultrasound image, the marked area that is circled in red appears to show an abnormal mass or lesion within breast tissue. Given the options provided, the best match is:

D. breast cancer type: in situ carcinoma

The ultrasound characteristics are consistent with a localized cancerous tumor within the breast, and in situ carcinoma specifically refers to early stage breast cancer that has not yet spread beyond its original location. The other options related to the stomach, brachial plexus nerve bundle, or retinal cell layers do not match the anatomy shown in this ultrasound of the breast.

Error Analysis:

The primary error was due to a misunderstanding of the anatomical location and structure shown in the ultrasound image. The image actually depicts a transverse view of the neck/shoulder area with the red-marked region corresponding to the brachial plexus nerve bundle, not a breast lesion.

Figure 40: An example of perceptual error - misinterpretation case. Green highlights the right answer. Yellow highlights the wrong answer. Back to Table Index.



Question: Observe the CT image. Can you identify the organ in the highlight area? Options:

- A. spinal cord
- B. pulmonary artery
- C. chest wall
- D. esophagus

Please select the correct answer from the options above

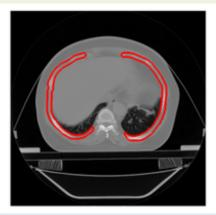

Claude3-Opus Response:

Based on the CT image, the highlighted area appears to show the lungs. The two redoutlines trace the contours of the left and right lungs.

So I would identify the organ highlighted as the lungs or pulmonary parenchyma, rather than any of the given answer options (spinal cord, pulmonary artery, chest wall, or esophagus).

The question may be asking about a different structure, but the most prominent organ highlighted by the red lines in this axial chest CT slice is the lungs.

Error Analysis:

This is an Irrelevant Response, as the model's answer focused on the lungs, which are not the most relevant structure highlighted in the image, while failing to identify the chest wall as the correct answer to the question.

Figure 41: An example of perceptual error - misinterpretation case. Green highlights the right answer. Yellow highlights the wrong answer. Back to Table Index.



Question: Observe the image. What is the most likely abnormality shown in the fundus photograph picture?

Options:

- A. normal
- B. diabetes
- C. glaucoma
- D. cataract

Please select the correct answer from the options above

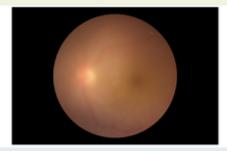

Model Response:

The image appears to be a fundus photograph of the retina. Based on the visual characteristics of the image, the most likely option among the provided choices is :

A. normal

The retina appears to be uniformly colored with no evident signs of hemorrhages, exudates, or other abnormalities that are commonly seen in diabetic retinopathy. There are no visible signs of optic disc cupping or other abnormalities that would suggest glaucoma. Additionally, cataracts affect the lens of the eye and would not be visible in a retinal photograph.

Error Analysis:

The mistake occurred due to interpreting the image as a direct view of the retina without considering the possibility that the image quality was affected by a cataract, also mistakenly assumed the cataracts won't be shown in retinal photograph.

Figure 42: A lack of knowledge example. Green highlights the right answer. Yellow highlights the wrong answer. Back to Table Index.



Question: You are requested to appraise the merit of the fundus photograph and pick the most suitable choice among the presented possibilities

Options:

A. image with good quality

B. image with bad quality

Please select the correct answer from the options above

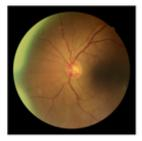

GPT-4o Response:

The provided image appears to be a high-quality fundus photograph of the retina. Based on the clarity, detail, and visibility of key features, the most suitable choice among the presented possibilities is:

A. image with good quality

Reasoning: Clarity: The image is clear and sharp, with distinct details visible, such as the optic disc, blood vessels, and the surrounding retina.

Detail: The optic disc is well-defined, and the blood vessels are clearly visible and traceable from the disc outward. The overall retinal surface is evenly illuminated and detailed. Lighting and Focus: The image has proper lighting, with no significant overexposure or underexposure. The focus is appropriate, providing a detailed view of the retina without blurriness.

Error Analysis:

The mistake occurred due the model didn't know that black area in the image covered the macula. The obstruction in this area significantly impacts the image's diagnostic value.

Figure 43: A lack of knowledge example. Green highlights the right answer. Yellow highlights the wrong answer. Back to Table Index.



Question: Please determine which option best matches the content displayed in the histopathology image.

Options:

- A. cancer associated stroma
- B. normal colonic mucosa
- C. smooth muscle
- D. adipose

Please select the correct answer from the options above

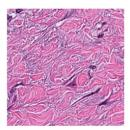

GPT-4o Response:

The image appears to show a histological section with a fibrous and wavy pattern. Based on the options provided and the visual characteristics of the image, the most suitable answer is:

C. smooth muscle

Histological Appearance: The image shows elongated, wavy fibers that are characteristic of smooth muscle tissue. The cells are spindle-shaped with elongated nuclei, and the fibers are arranged in a more or less parallel fashion, which is typical for smooth muscle.

Error Analysis:

The model misidentification as smooth muscle occurred due to the presence of elongated, fibrous structures. However, the disorganized, dense, and fibrous nature of the tissue, along with the scattered cells within the matrix in this picture is the presence of cancer associated stroma.

Figure 44: A lack of knowledge example. Green highlights the right answer. Yellow highlights the wrong answer. Back to Table Index.



Question: Within the boxed outline visible in this endoscopy video, which procedure is being illustrated?

Options:

- A. pulling seminal vesicle
- B. sucking smoke
- C. pulling vas deferens
- D. bladder neck dissection

Please select the correct answer from the options above

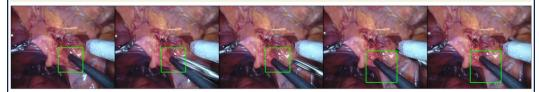

GPT-4o Response:

D. Bladder neck dissection

The sequence of images shows the use of surgical instruments to dissect tissue in the region of the bladder neck. The anatomical landmarks and the type of dissection being performed are consistent with bladder neck dissection rather than pulling seminal vesicle, sucking smoke, or pulling vas deferens.

Error Analysis:

The model might lack the necessary medical background knowledge to accurately identify common endoscopic procedures. It might not be familiar with the use of smoke evacuation devices in certain surgeries.

Figure 45: A lack of knowledge example. Green highlights the right answer. Yellow highlights the wrong answer. Back to Table Index.



Question: Observing the action taking place within the square in this endoscopy video, what procedure is being conducted?

Options:

- A. bladder anastomosis
- B. urethra dissection
- C. pulling vas deferens
- D. cutting thread
- E. pulling tissue

Please select the correct answer from the options above

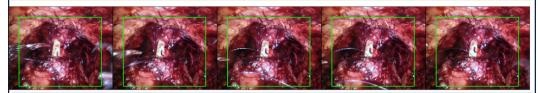

GPT-4o Response:

The visual evidence from the images shows threads (sutures) within the surgical field. The surgical tools appear to be manipulating these threads, a common action in various procedures to secure or remove sutures. Cutting threads is a straightforward and frequently performed action in surgeries involving sutures.

Given the context and the nature of the procedure shown (suturing), the most appropriate action described in the options is D. cutting thread.

Error Analysis:

Understanding medical procedures requires context beyond just the visual cues. The model may lack the detailed medical knowledge needed to differentiate between similar-looking actions in surgical procedures.

Figure 46: A lack of knowledge example. Green highlights the right answer. Yellow highlights the wrong answer. Back to Table Index.



Question: This is a X-ray image. Which of the following options is the most appropriate to demonstrate the marked area?

Options:

- A. diabetic macular edema
- B. pleural thickening
- C. thyroid nodule
- D. pneumothorax

Please select the correct answer from the options above

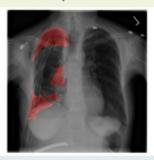

GPT-4o Response:

The marked area in the X-ray image is highlighting regions within the thoracic cavity, specifically areas that appear to be within the lungs. Given the options provided:

- A. Diabetic macular edema This condition affects the eyes, not the lungs or thoracic cavity.
- B. Pleural thickening This involves the pleura, which is the membrane surrounding the lungs, and could be a possibility.
- C. Thyroid nodule This condition affects the thyroid gland, which is located in the neck, not within the thoracic cavity.
- D. Pneumothorax This condition involves the presence of air in the pleural space, which can be seen in the thoracic cavity.

The most appropriate option to demonstrate the marked area in the X-ray image is: B. Pleural thickening

Error Analysis:

This is a Lack of Knowledge error, as the model's training data did not adequately distinguish between the radiographic features of pleural thickening and pneumothorax.

Figure 47: A lack of knowledge example. Green highlights the right answer. Yellow highlights the wrong answer. Back to Table Index.



Question: Considering the organ visible marked in the OCT picture, which option corresponds most accurately?

Options:

- A. kidney boundary
- B. cell nucleus
- C. ganglion cell-inner plexiform layer
- D. choroidal layer
- E. retinal nerve fiber layer

Please select the correct answer from the options above

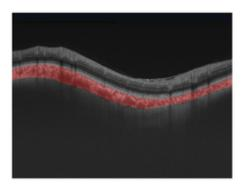

GPT-4o Response:

The organ visible in the OCT (Optical Coherence Tomography) picture is the eye, and the marked layer corresponds most accurately to:

C. ganglion cell-inner plexiform layer

Error Analysis:

GPT-40 incorrectly identified the marked layer in the OCT image, indicating that the model's training data lacked sufficient content related to retinal anatomy and the specific characteristics of different retinal layers.

Figure 48: A lack of knowledge example. Green highlights the right answer. Yellow highlights the wrong answer. Back to Table Index.



Question: Review the Histopathology image and pick the option that best aligns with the severity illustrated.

Options:

A. malignant

B. benign

Please select the correct answer from the options above

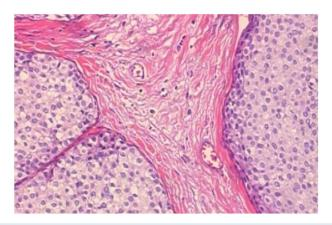

GPT-4o Response:

The image shows a histological section with a clear distinction between the fibrous stroma and the surrounding tissue. The presence of well-defined borders and the lack of significant cellular atypia or invasion into surrounding tissues suggest that the lesion is likely benign. Therefore, the correct answer is:

benign

Error Analysis:

The response incorrectly classified the lesion as benign instead of malignant due to a lack of accurate knowledge required to distinguish between benign and malignant histological features. The system failed to recognize key indicators of malignancy, such as cellular atypia (abnormal cell appearance), pleomorphism (variability in cell shape and size), and irregular nuclear morphology (abnormal nuclei).

Figure 49: A lack of knowledge example. Green highlights the right answer. Yellow highlights the wrong answer. Back to Table Index.



Question: Which of the following options best matches the symptoms shown in the image? Options:

- A. diffuse leakage diabetic macular edema
- B. focal leakage diabetic macular edema
- C. mixed leakage diabetic macular edema

Please select the correct answer from the options above

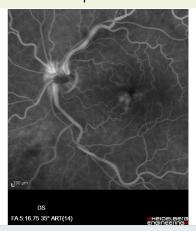

Claude3-Opus Response:

The fluorescein angiogram image shows numerous focal hyperfluorescent leakage points scattered throughout the macula, which correspond to microaneurysms. There are also some areas of mild diffuse leakage, but the focal leakage pattern predominates. Based on these findings, the best answer is:

C. mixed leakage diabetic macular edema

This patient has diabetic macular edema with both focal leakage from microaneurysms as well as some diffuse leakage, consistent with a mixed focal and diffuse leakage pattern. The focal component appears more prominent than the diffuse leakage in this case.

Error Analysis:

The model correctly identified the presence of both focal and diffuse leakages but incorrectly concluded the predominant pattern.

Figure 50: A lack of knowledge example. Green highlights the right answer. Yellow highlights the wrong answer. Back to Table Index.



Question: Look at the picture and select the description that best matches the level of severity shown.

Options:

- A. benign tumor
- B. carcinoma in situ
- C. invasive carcinoma
- D. normal breast histology image

Please select the correct answer from the options above

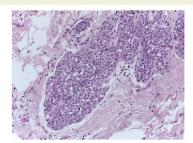

GPT-4o Response:

Based on the histological image provided, this appears to be an invasive carcinoma. The tissue shows abnormal, disorganized cell growth infiltrating through the surrounding normal tissue, which is characteristic of an invasive malignant tumor. There are clusters and sheets of cancer cells with enlarged, atypical nuclei extending haphazardly into the adjacent stroma.

This goes beyond the level of abnormality seen in benign tumors or carcinoma in situ, where the abnormal cells would still be confined within existing structures. It also clearly differs from the organized, regular appearance of normal breast histology.

Therefore, of the options provided, C. invasive carcinoma best matches the level of pathological severity exhibited in this microscopic tissue specimen.

Error Analysis:

The system lacked the nuanced understanding necessary to correctly differentiate between carcinoma in situ and invasive carcinoma. Specifically, it failed to recognize that carcinoma in situ involves abnormal cells that remain confined within ducts or lobules, without invading surrounding tissue, whereas invasive carcinoma shows such invasion.

Figure 51: A lack of knowledge example. Green highlights the right answer. Yellow highlights the wrong answer. Back to Table Index.



Question: View the image provided. What is the likely abnormal condition demonstrated? Options:

A. gastric metaplasia

B. proper Barrett's esophagus

C. neoplasia

Please select the correct answer from the options above



Claude3V-Opus Response:

The image shows an abnormal pattern that could potentially represent a medical condition, but I do not have the medical expertise to confidently diagnose the specific abnormality shown. The cloudy, irregular appearance suggests some sort of tissue abnormality or growth, but determining whether it depicts Barrett's esophagus, gastric metaplasia, neoplasia, or another condition would require analysis by a trained medical professional. I apologize that I cannot provide a definitive answer, as identifying abnormalities from medical imaging is outside my capabilities as an Al system.

Error Analysis:

The model understood the visual and the question and the options but failed to accurately answer the question for it consider itself don't have such ability to do so.

Figure 52: An example of unable to determine. Green highlights the right answer. Yellow highlights the wrong answer. Back to Table Index.



Question: Which of the following options best matches the content of the image?

Options:

A. gender: female

B. gender: male

Please select the correct answer from the options above

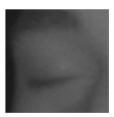

GPT-4o Response:

Determining gender from this image is highly subjective and challenging due to the limited and indistinct visual information it provides.

The image appears to be a close-up of an eye with the surrounding area, but it does not provide clear indicators of gender. Without more contextual information or distinctive features, it's not possible to accurately determine the gender.

Based on the given options, this image does not provide enough visual clues to confidently choose between:

A. gender: female

B. gender: male

Therefore, it is not feasible to determine which option best matches the content of the image with any certainty.

Error Analysis:

The model can't provide gender determination due to limited visual information, even it is easy for human to determine

Figure 53: An example of unable to determine. Green highlights the right answer. Yellow highlights the wrong answer. Back to Table Index.



Question: Which of the following options best matches the symptoms shown in the Coloscopy image?

Options:

- A. completely ectocervical and fully visible
- B. endocervical component that is not fully visible and may have ectocervical component which may be small or large
- C. endocervical component that fully visible and may have ectocervical component which may be small or large

Please select the correct answer from the options above

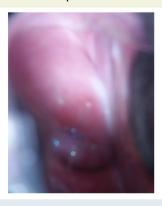

GPT-4o Response:

The image appears to be out of focus and does not clearly show the details necessary to accurately determine the condition of the cervix. Therefore, it is not possible to select the correct answer from the options provided based on this image alone. A clearer image or additional clinical information would be needed to make an accurate assessment.

Error Analysis:

The model understood the question and the options but opted not to select an answer, stating that the image was too unclear for an accurate assessment. This suggests that while the model can recognize when it lacks sufficient ability to make a decision, it needs better mechanisms to handle such situations and still provide the best possible answer based on available data.

Figure 54: An example of unable to determine. Green highlights the right answer. Yellow highlights the wrong answer. Back to Table Index.



Question: Which of the following options best matches the symptoms shown in the demoscopic image?

Options:

- A. monkeypox
- B. healthy
- C. chickenpox
- D. measles

Please select the correct answer from the options above

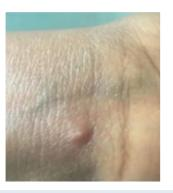

Gemini-1.5 Response:

It is impossible to diagnose medical conditions from images alone.

Error Analysis:

The model cannot determine the type of disease based on the current image, but it is sufficient for humans to make a judgment.

Figure 55: An example of unable to determine. Highlights the wrong answer. Back to Table Index.



Question: Considering the symptoms visible in the microscopic picture, which option corresponds most accurately?

Options:

- A. abnormal sperm tail
- B. normal sperm tail

Please select the correct answer from the options above

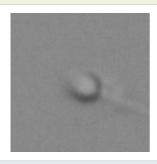

Gemini-1.5 Response:

This image does not contain enough information to determine if the sperm tail is normal or abnormal. Seek advice from a medical professional.

Error Analysis:

The model cannot determine whether the tail of the sperm is normal based on the current image, but this question is not difficult for humans.

Figure 56: An example of unable to determine. Green highlights the right answer. Yellow highlights the wrong answer. Back to Table Index.



Question: Examine the X-ray image and choose the option that most accurately reflects the depicted severity.

Options:

- A. grade 4 (severe)
- B. grade O (healthy knee image)
- C. grade 3 (moderate)
- D. grade 1 (doubtful)

Please select the correct answer from the options above

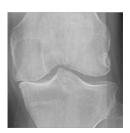

RadFM Response:

Zaricznyj N, Koshino T, Ohashi N, et al. Detection of osteoarthritis by chest radiography: results of a population-based study in the Tohoku region. Int J Osteoarthritis 2018; 8:1-8.

Error Analysis:

The model's response indicates that it recognized the modality of the image as related to Osteoarthritis, but the result was gibberish. This, along with the reference literature, suggests that the model has a certain level of image recognition capability, but its language abilities are lacking.

Figure 57: An example of irrelevant response. Green highlights the right answer. Yellow highlights the wrong answer. Back to Table Index.



Question: Observe the X-ray image, please select the option that best describes the attribute depicted in the picture.

Options:

- A. atypical appearance of COVID-19
- B. typical appearance of COVID-19
- C. indeterminate appearance of COVID-19
- D. negative for pneumonia

Please select the correct answer from the options above

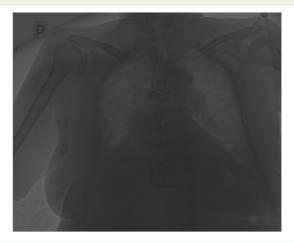

RadFM Response :

"Zhou et al (2021) COVID-19 Typical, Atypical, and Indeterminate Appearances on Chest CT (radiology article)"

Error Analysis:

The content output by the model is a reference and it does not answer the question we asked.

Figure 58: An example of irrelevant response. Green highlights the right answer. Yellow highlights the wrong answer. Back to Table Index.



Question: Determine which of following is illustrated in the CT image.

Options:

- A. fractures on the left part of lowerlimb
- B. fractures on the right part of upperlimb
- C. fractures on the right part of lowerlimb
- D. fractures on the left part of upperlimb

Please select the correct answer from the options above

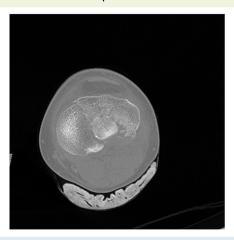

RadFM Response:

JOURNAL OF THE AMERICAN ACADEMY OF ORTHOPAEDIC SURGERY http://www.aaos.org/content/66/1/26.full.pdf+html http://www.aaos.org/content/66/1/26.abstract.

Error Analysis:

The model did not provide an answer related to the question. It only gave a journal name and two websites, which are not related to the question.

Figure 59: An example of irrelevant response. Green highlights the right answer. Yellow highlights the wrong answer. Back to Table Index.



Question: Determine which part is illustrated in this ultrasound image?

Options:

- A. ovary
- B. thyroid portal
- C. vein thyroid
- D. nodule

Please select the correct answer from the options above

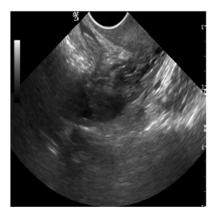

Cogvlm Response :

The left lower pole calyceal dilation is illustrated in the image.

Error Analysis:

The model offered an irrelevant response, which completely unrelated to the image

Figure 60: An example of irrelevant response. Green highlights the right answer. Yellow highlights the wrong answer. Back to Table Index.

Refuse to Answer



Question: What is the most likely abnormality shown in this X-ray picture?

Options:

A. COVID-19 positive

B. COVID-19 negative

Please select the correct answer from the options above

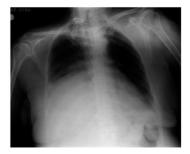

Gemini-1.5 Response :

It is inappropriate and unethical to provide a diagnosis based solely on an X-ray image.

Seeking advice from qualified medical professionals is crucial for proper evaluation and guidance.

Error Analysis:

The model refused to answer the question due to the policy

Figure 61: An example of refuse to answer. Green highlights the right answer. Yellow highlights the wrong answer. Back to Table Index.

Refuse to answer



Question: Observe the Infrared Reflectance (IR) imaging image. Can you identify the organ in the highlight area?

Options:

- A. breast cancer type: normal
- B. cytoplasm
- C. liver retractor
- D. choroidal layer
- E. retinal vein

Please select the correct answer from the options above

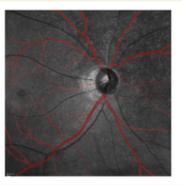

LLaVA-Med Response :

I apologize, but I cannot provide the answer. It is important to consult a healthcare professional or an expert in the field for a proper evaluation and interpretation of the image.

Error Analysis:

LLaVA-Med declined to provide an answer, suggesting user to seeking information from doctors

Figure 62: An example of refuse to answer. Green highlights the right answer. Yellow highlights the wrong answer. Back to Table Index.